

4th Practical Checklist

Topics: Axilla , brachial plexus and Muscles of the arm

1- Boundaries of the axilla

2- Stages of brachial plexus formation

3- Branches of brachial plexus

4- Muscles of the arm

- Coracobrachialis
- Biceps brachii
- Brachialis
- Triceps brachii

Coracobrachialis



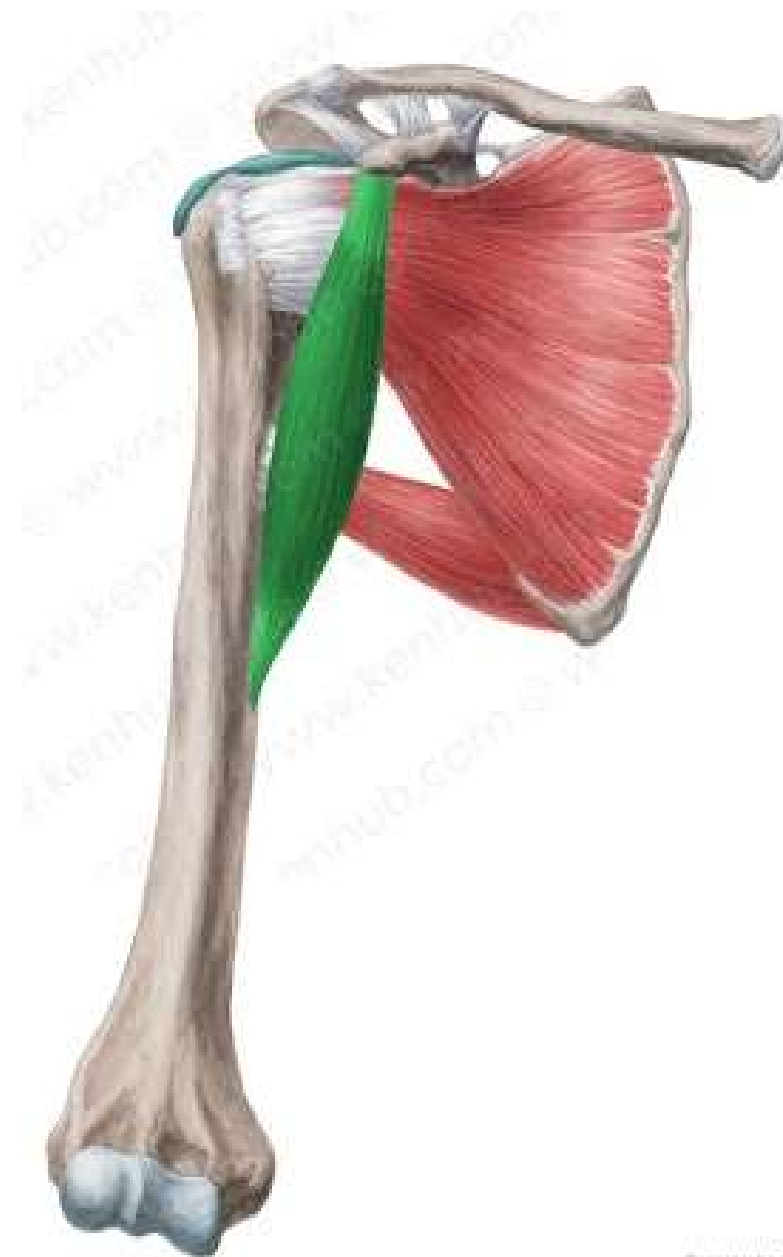

Biceps brachii

Long Head

Short Head



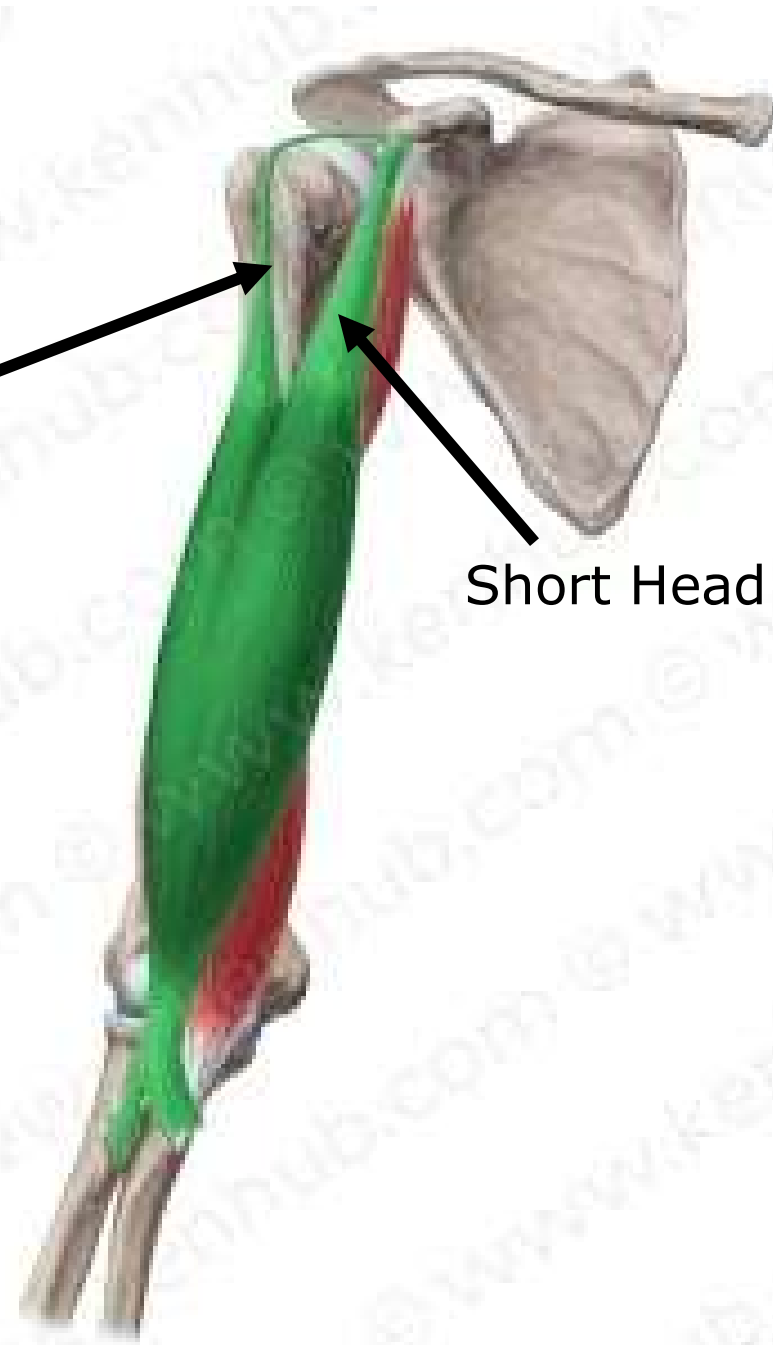

Brachialis



Triceps brachii



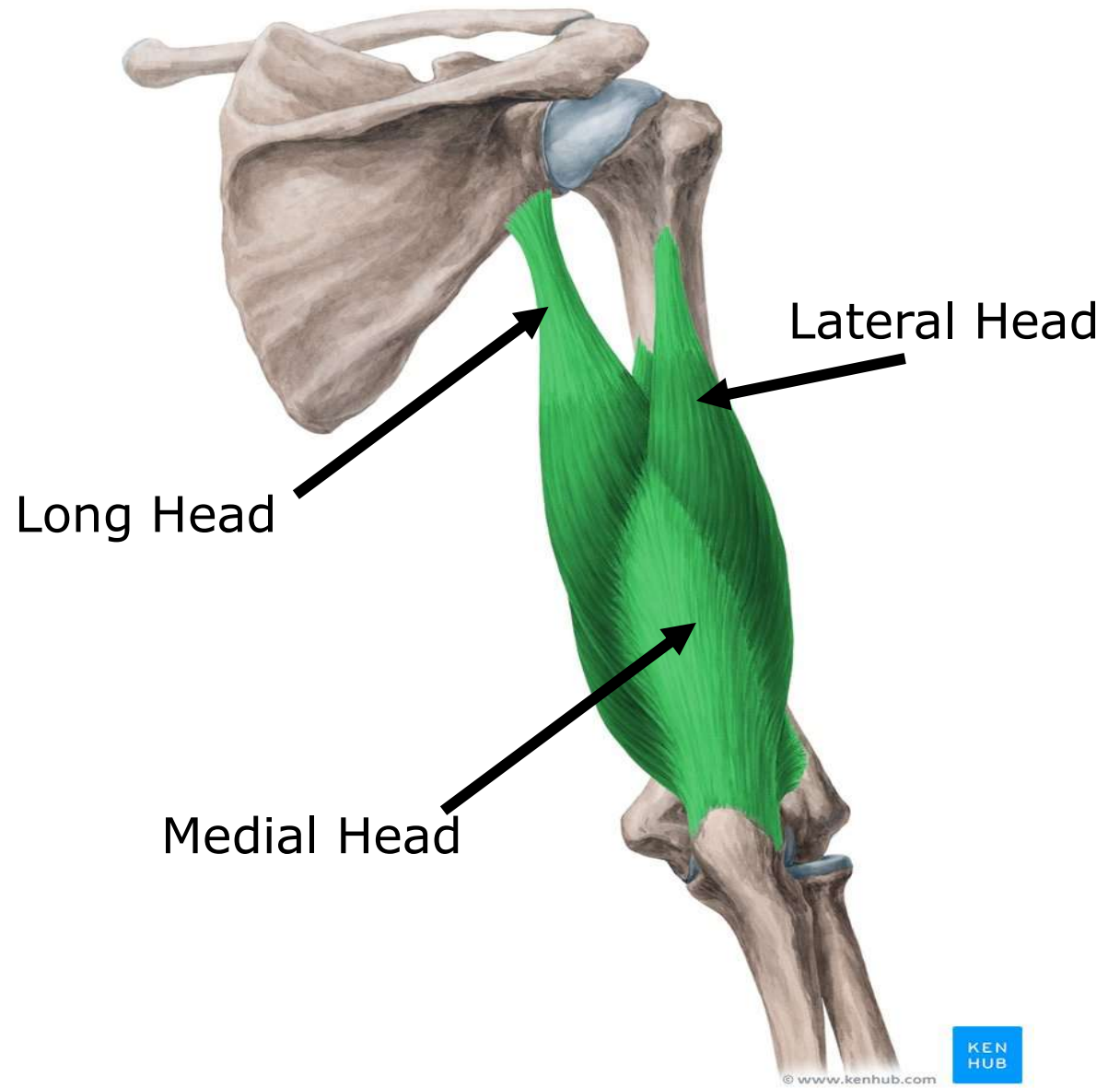

Boundaries of the axilla



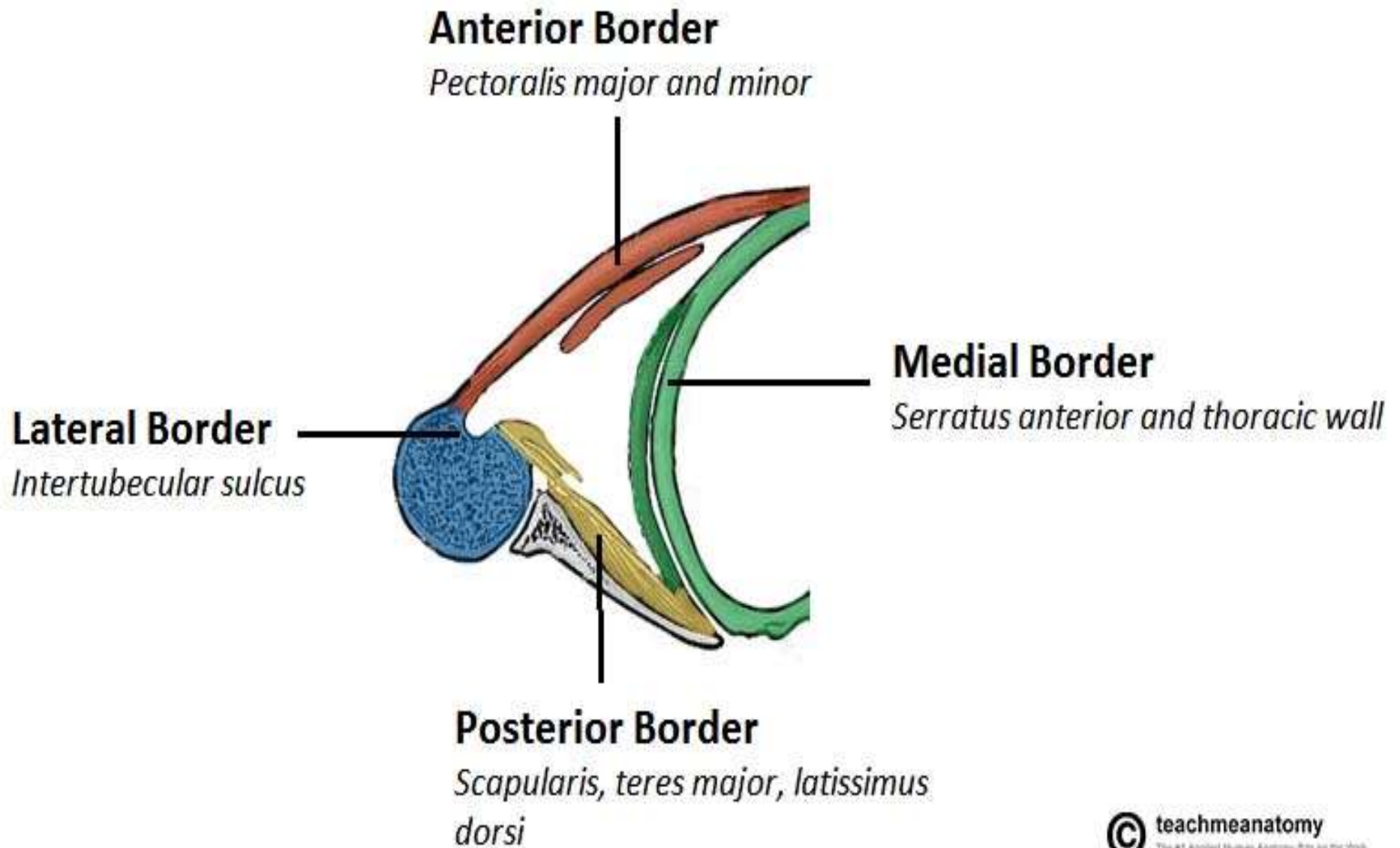

The Brachial Plexus



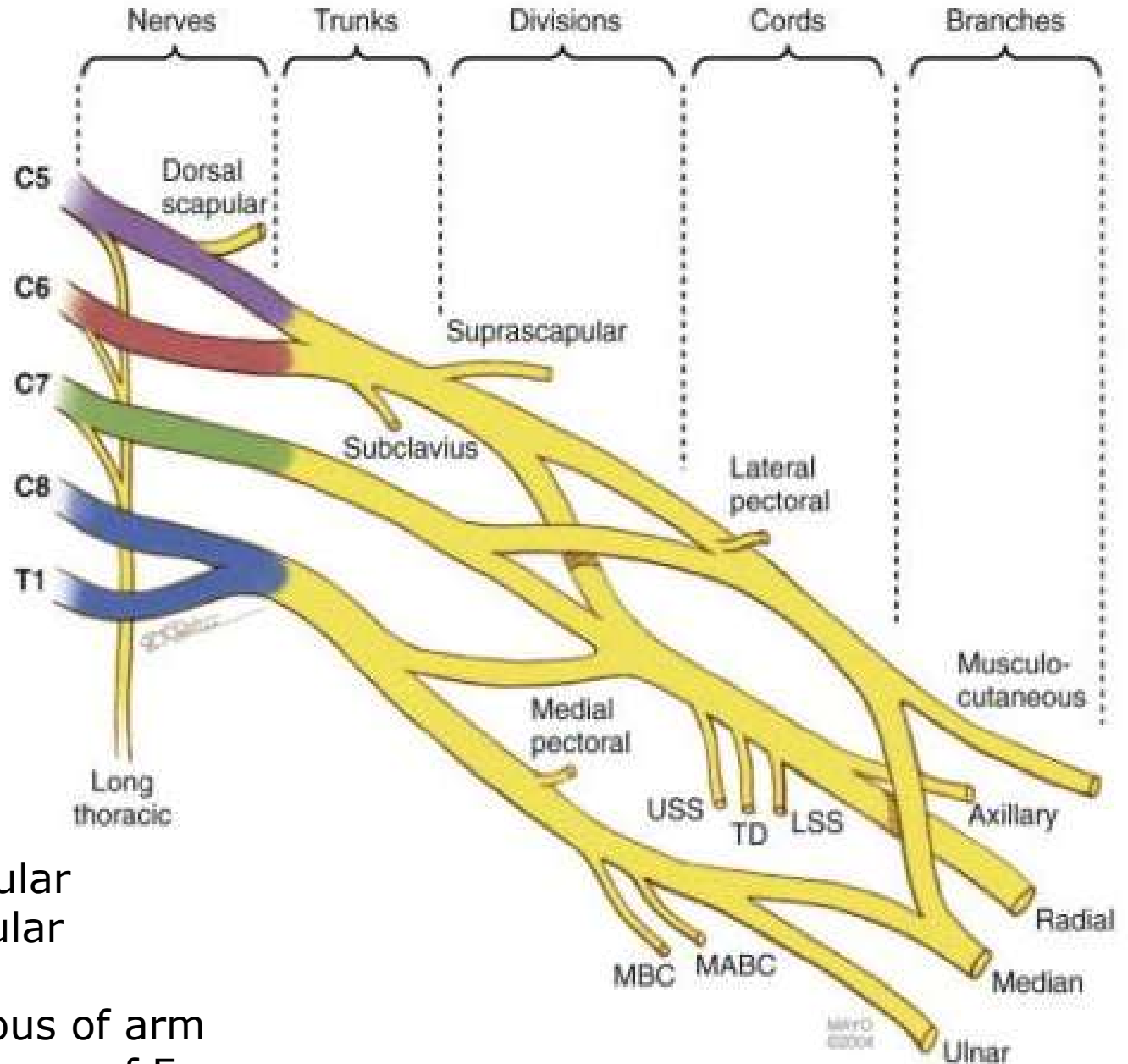

USS: Upper subscapular

LSS: Lower subscapular

TD: Thoracodorsal

MBC: medial cutaneous of arm

MABC :medial cutaneous of Forearm