LAB 3 (POSTERIOR OF THE THIGH AND POPLITEAL FOSSA)

Dr. Maha ELBeltagy

Associate Professors of Anatomy, The University Of Jordan

Posterior Compartment of thigh Hamstring Muscles



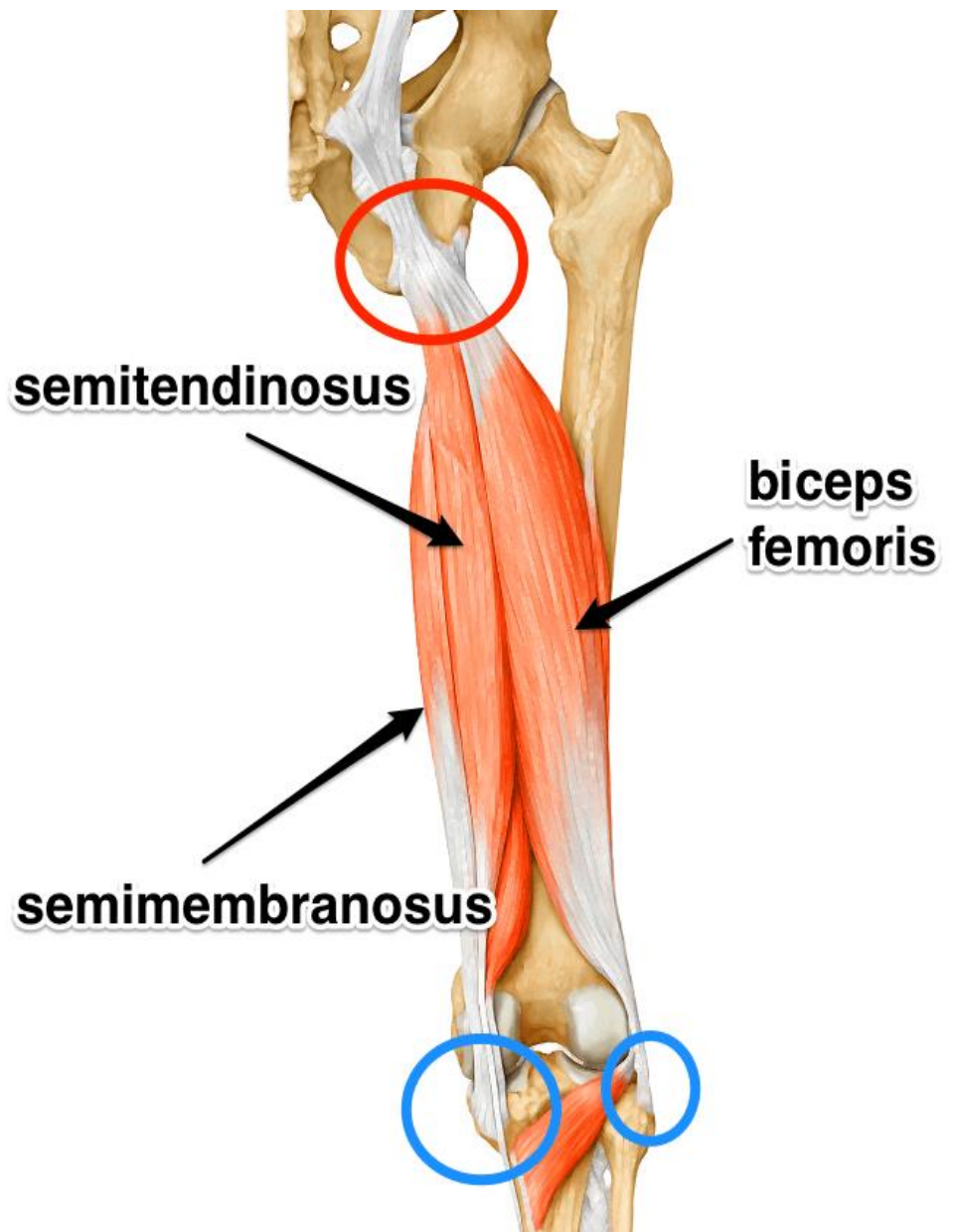

Sciatic nerve



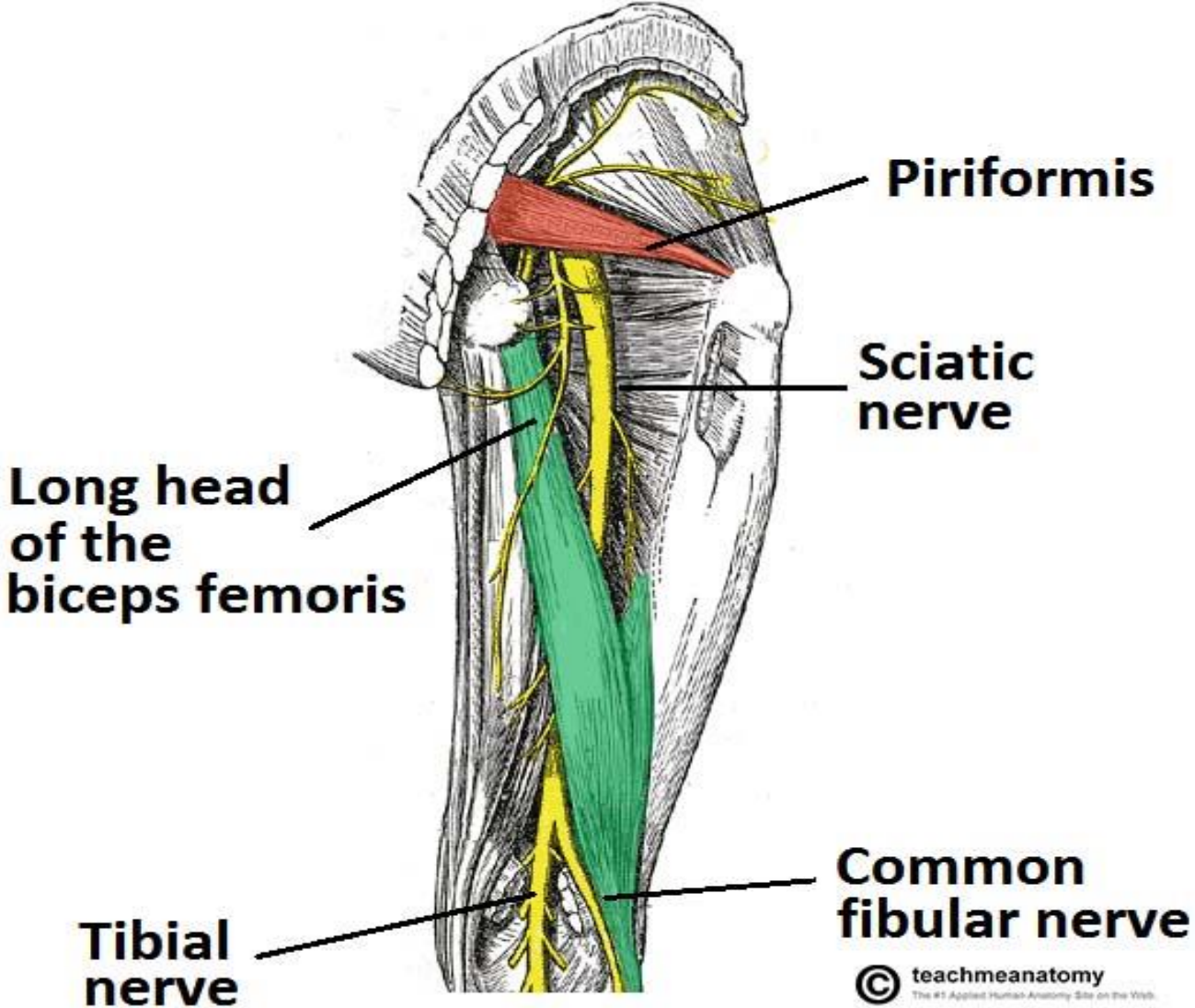

Popliteal fossa (Boundaries)



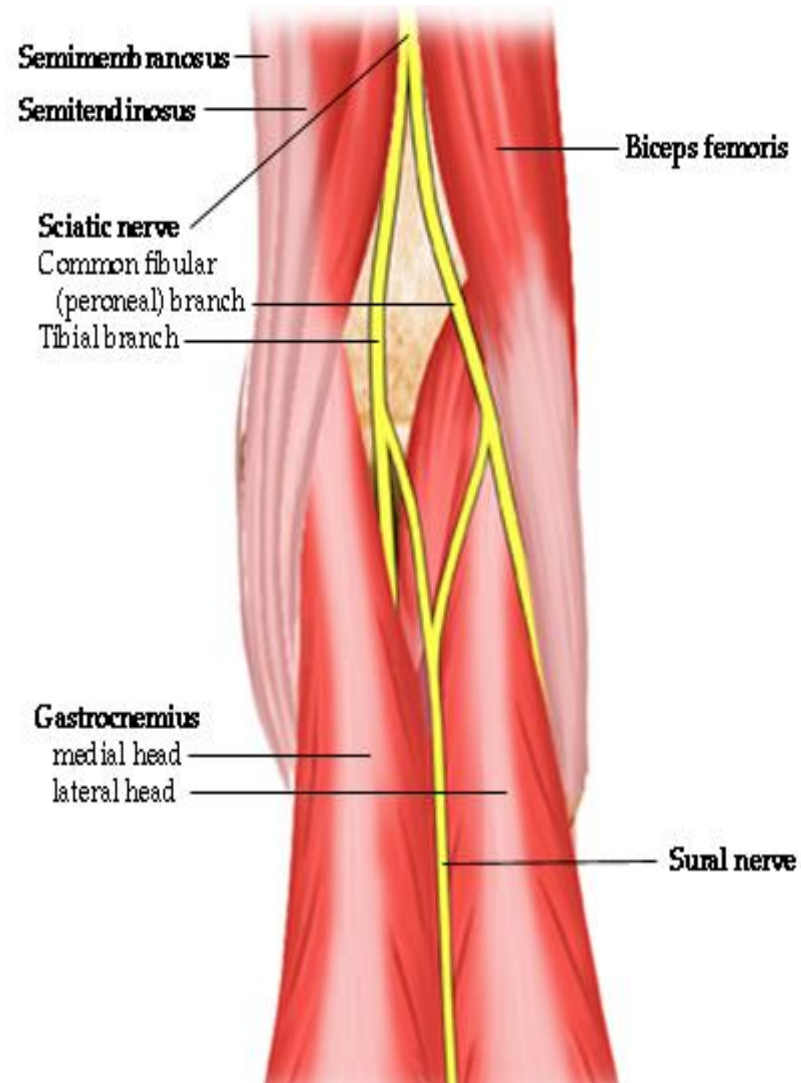

Popliteal fossa (Floor)



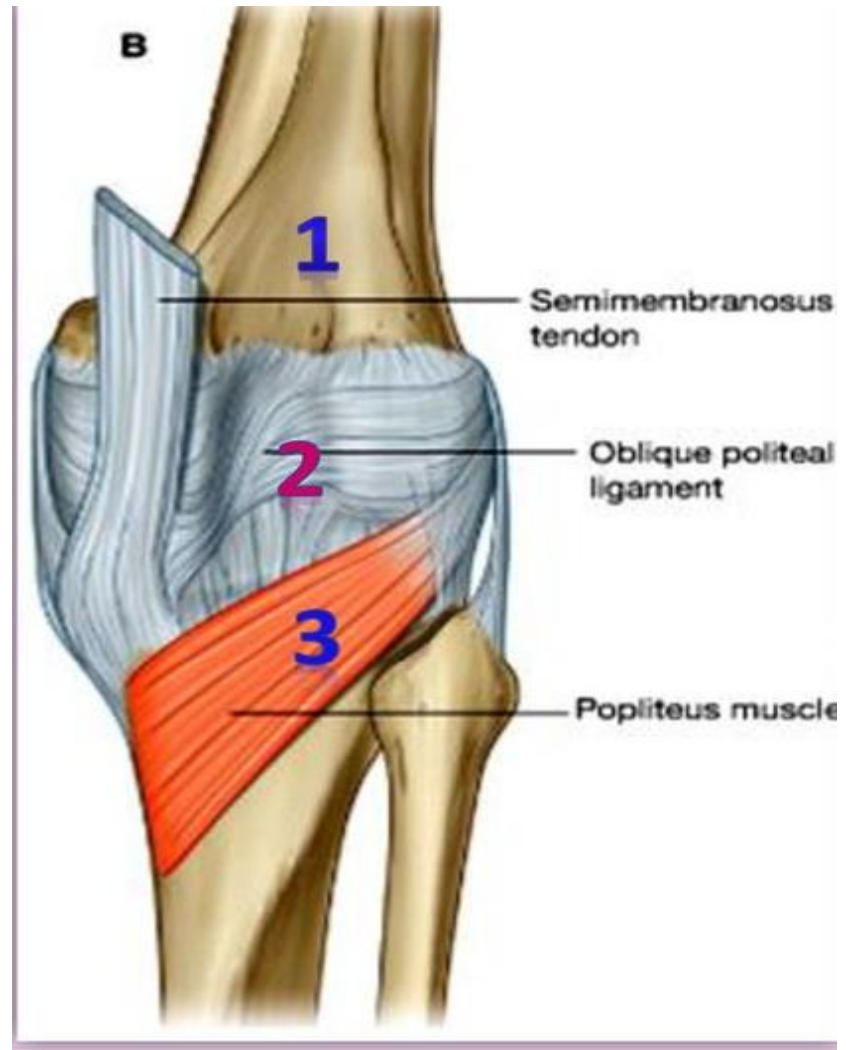

Popliteal fossa (Contents)



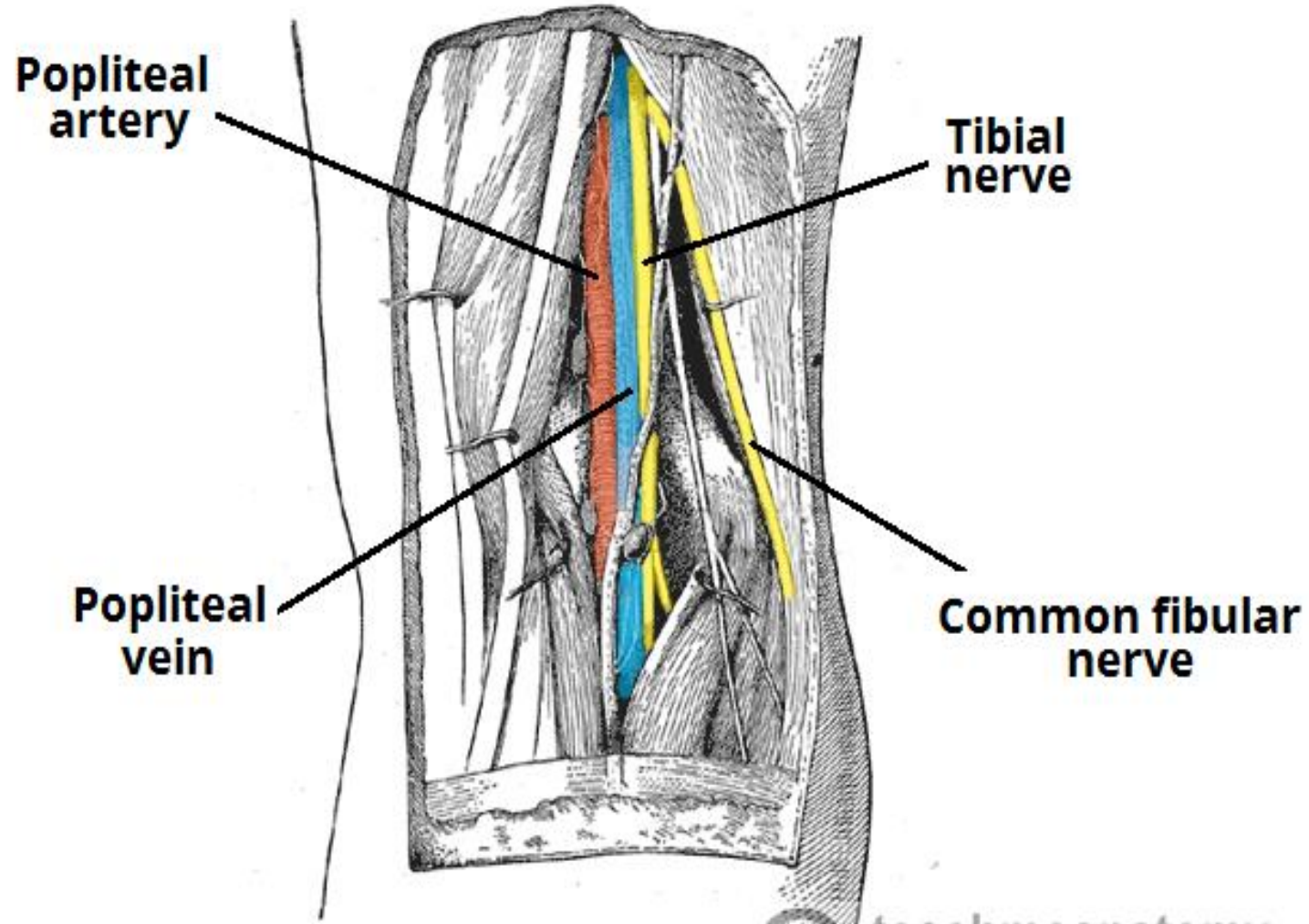

teachmeanatomy

The #1 Applied Human Anatomy Site on the Web.