Lower limb Practical

Hip Bone



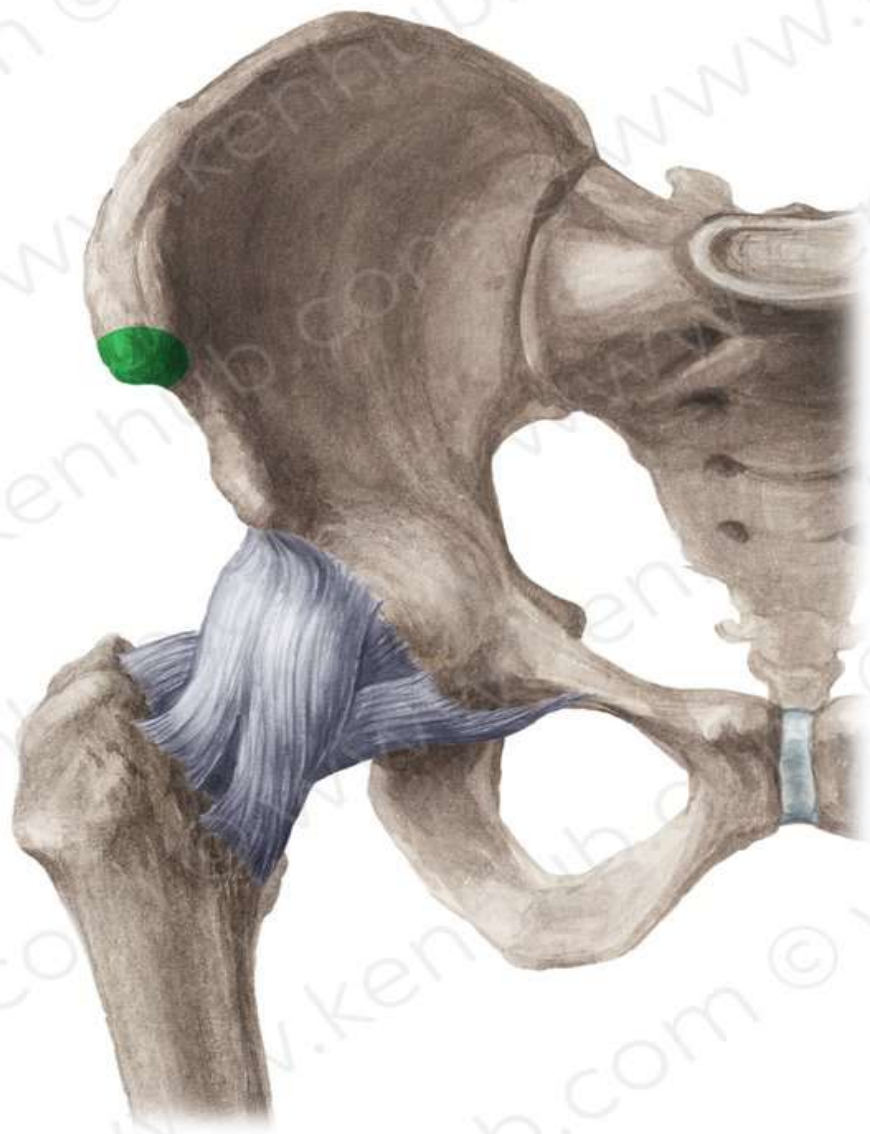

© www.kenhub.com

Anterior superior iliac spine



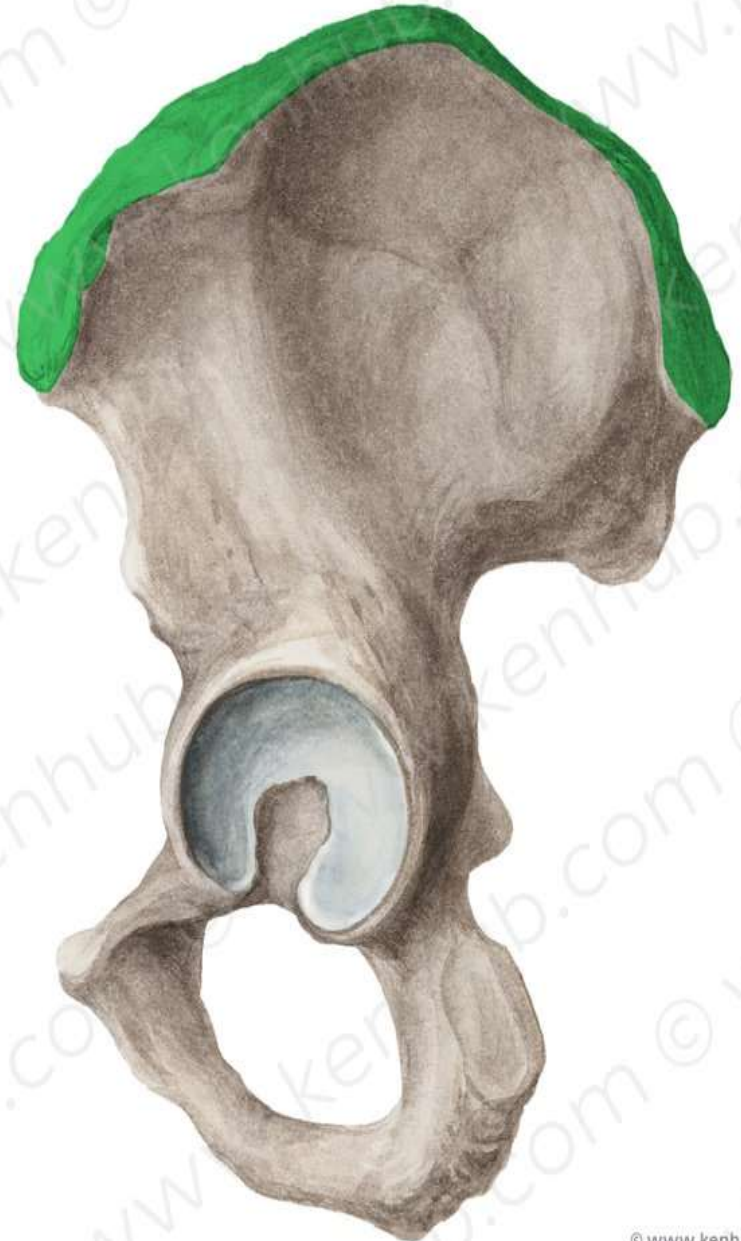

© www.kenhub.com



Iliac crest



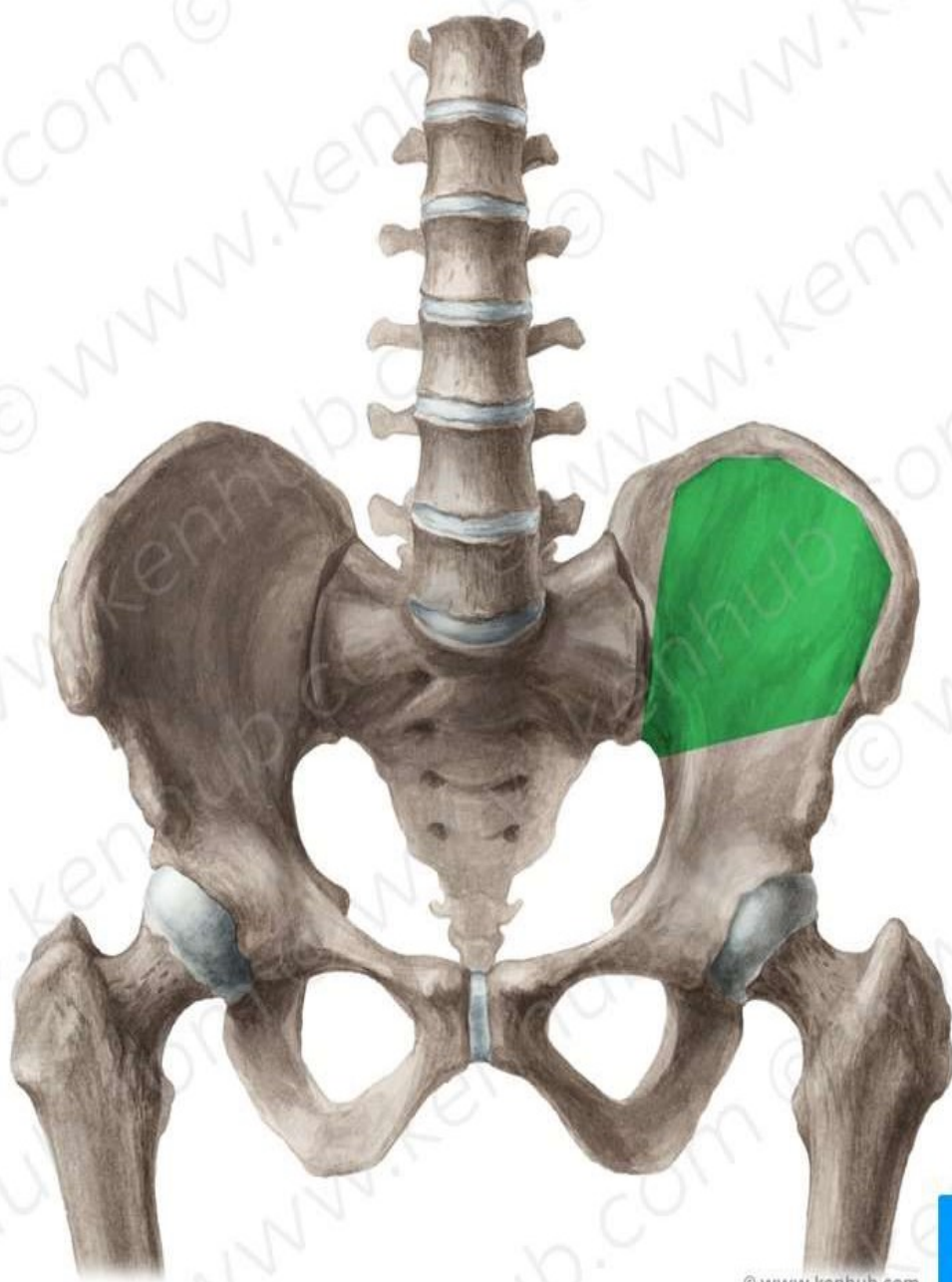

Iliac Fossa



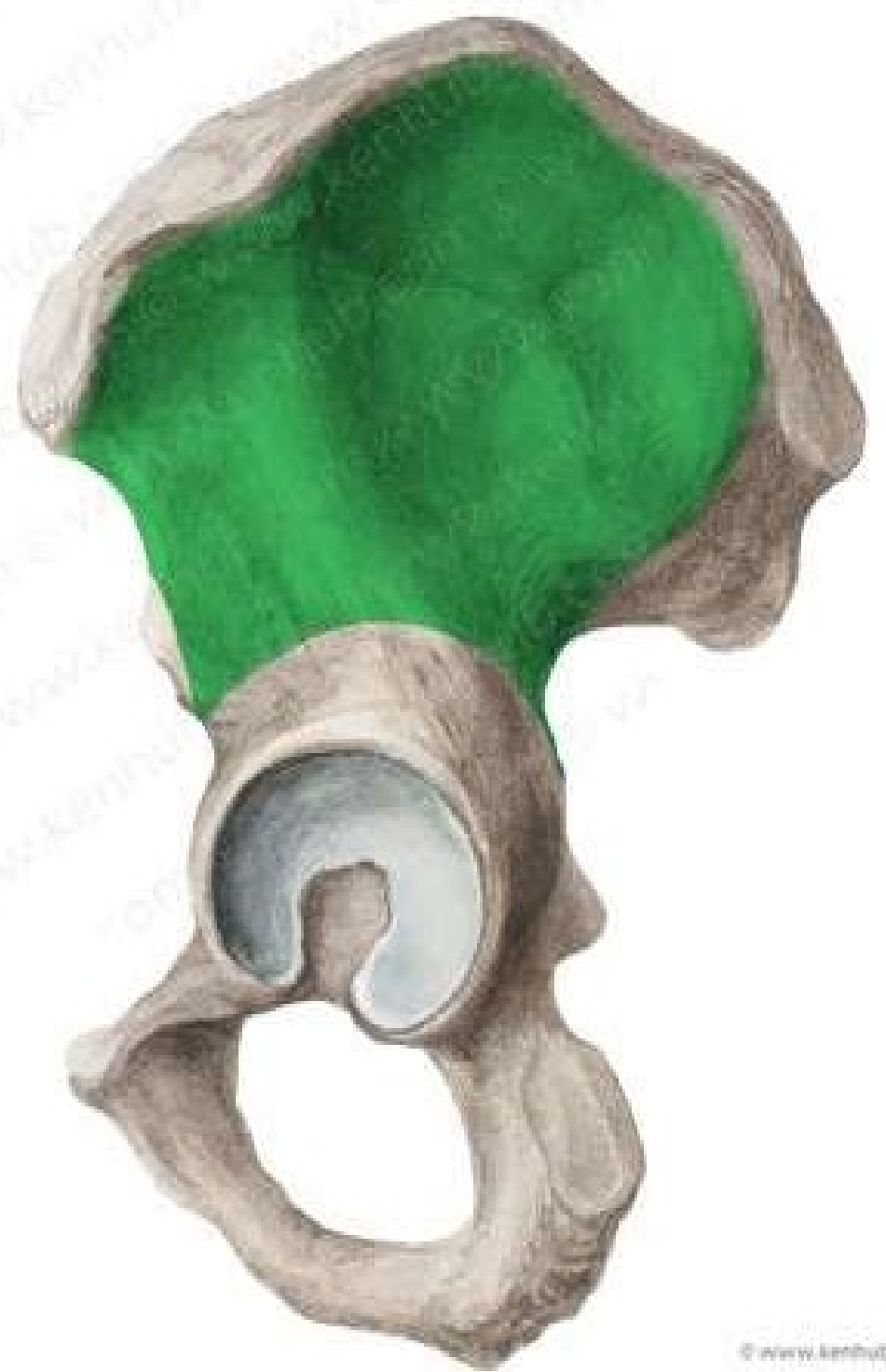

Gluteal surface of the ilium



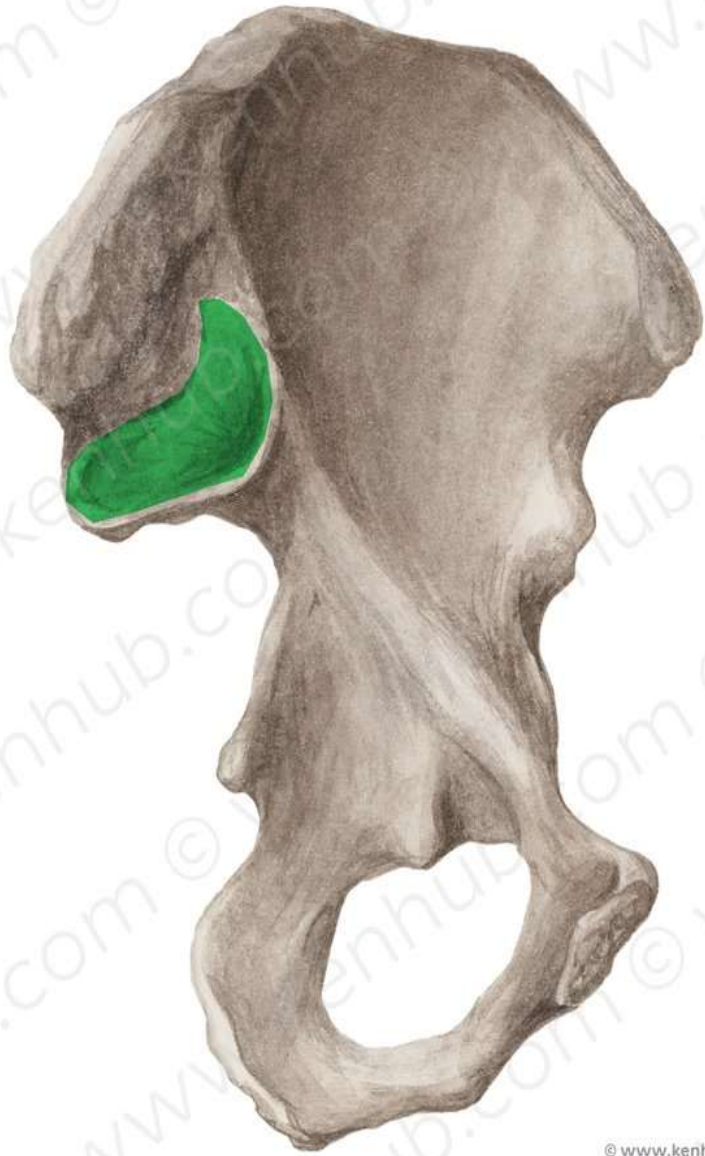

© www.kenhub.com

KEN
HUB

Auricular surface



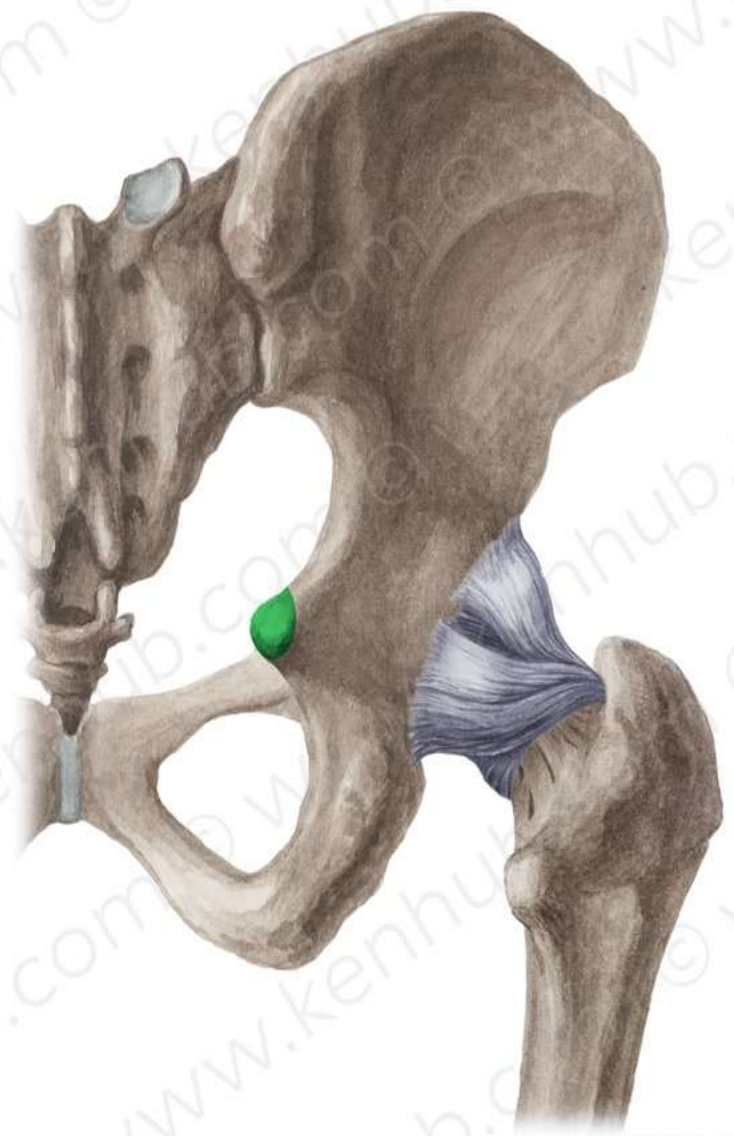

© www.kenhub.com

KEN
HUB

Ischial spine



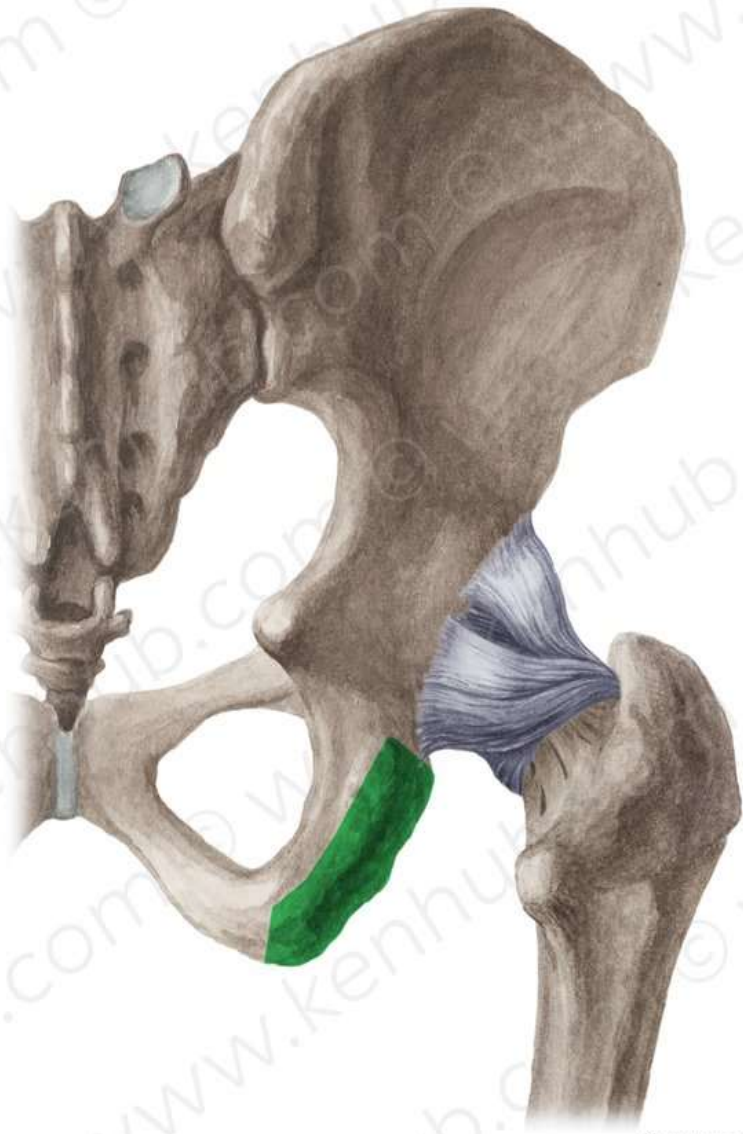

© www.kenhub.com

Ischial Tuberosity

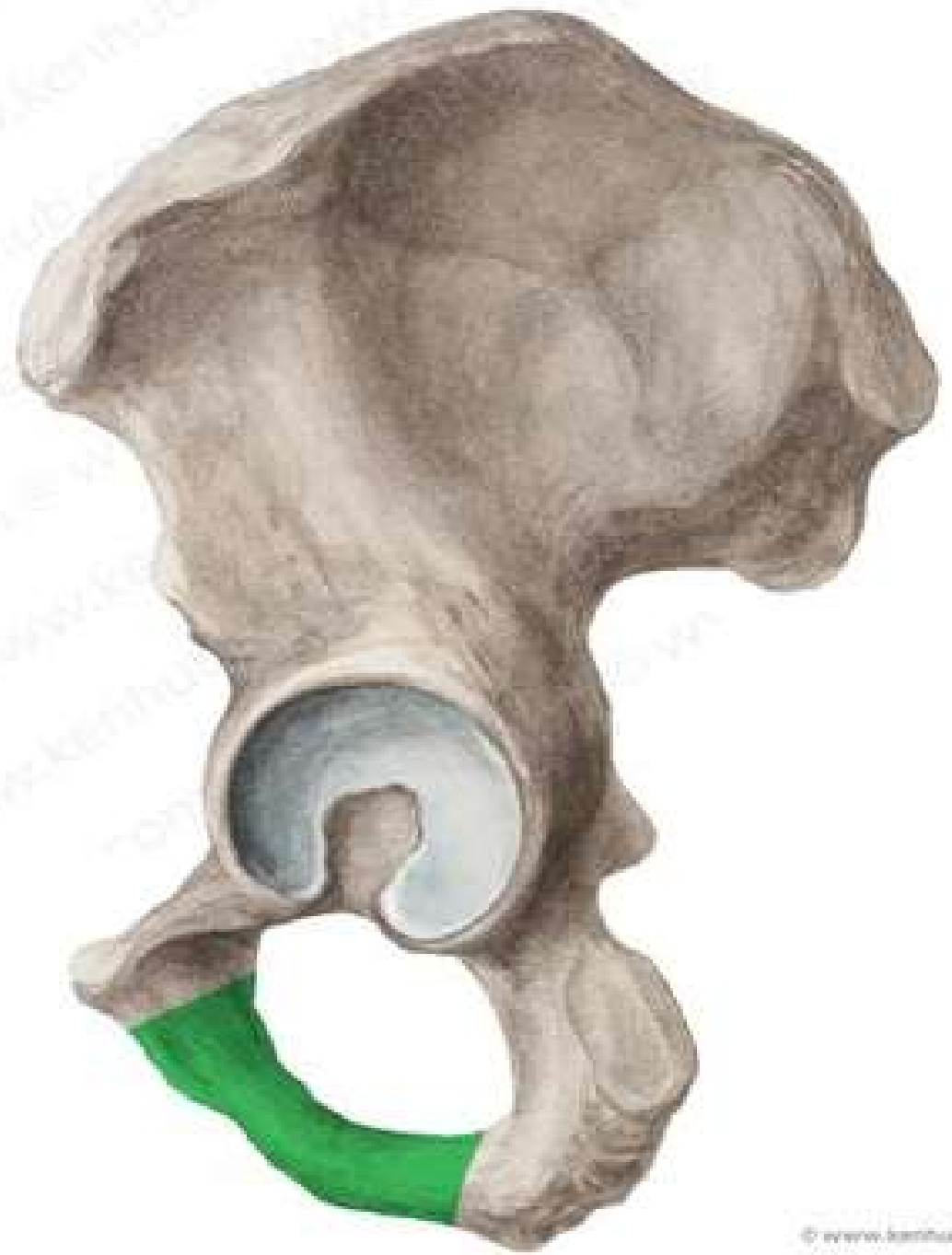

© www.kenhub.com

Ischiopubic ramus



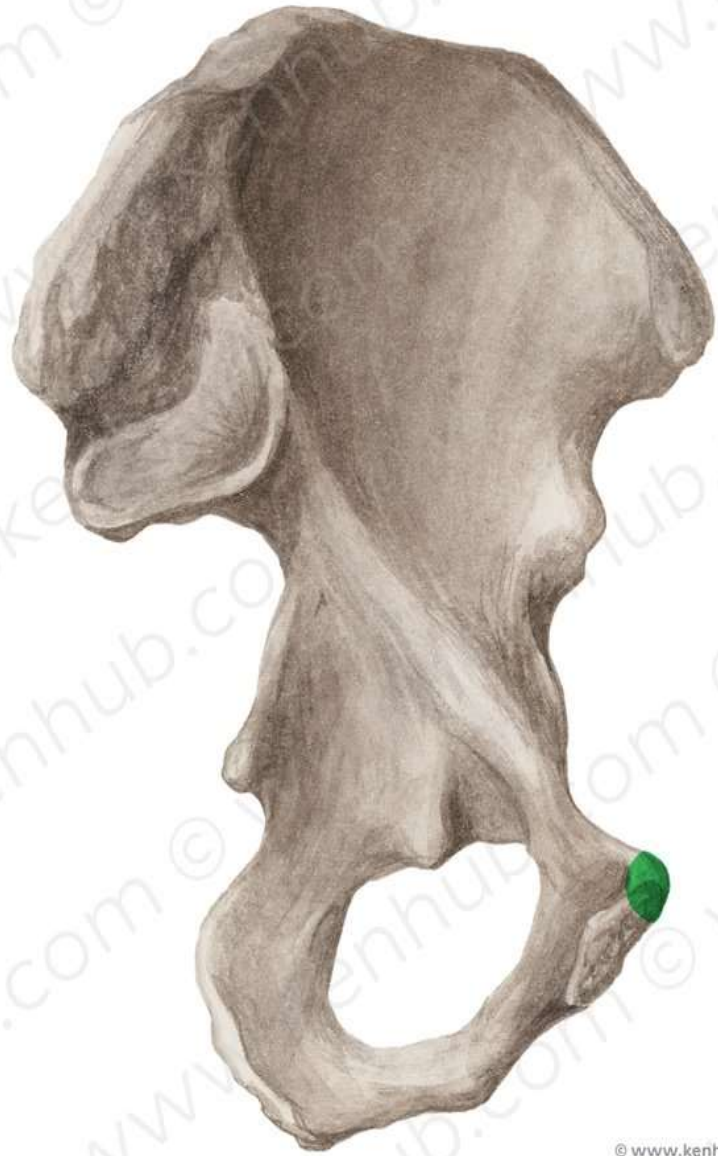

© www.kenhub.com



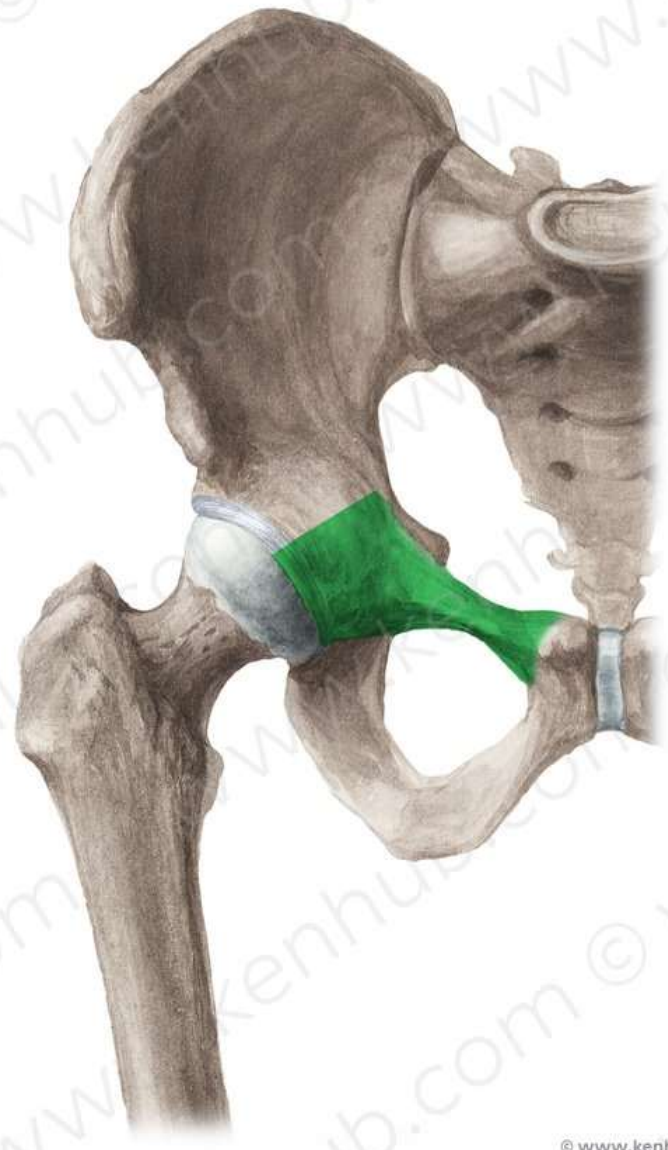

© www.kenhub.com



Superior pubic ramus

Pubic tubercle



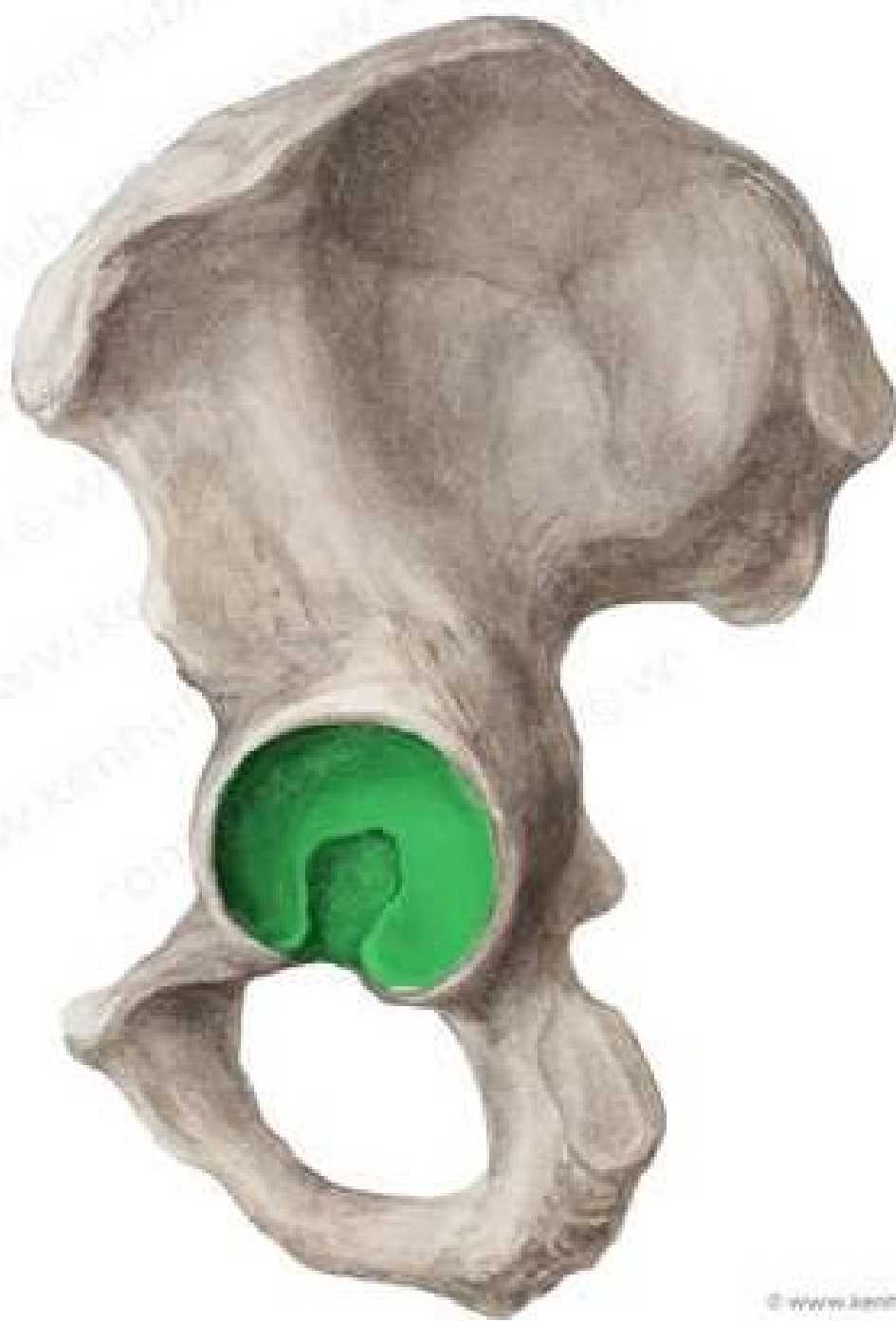

Acetabulum of hip



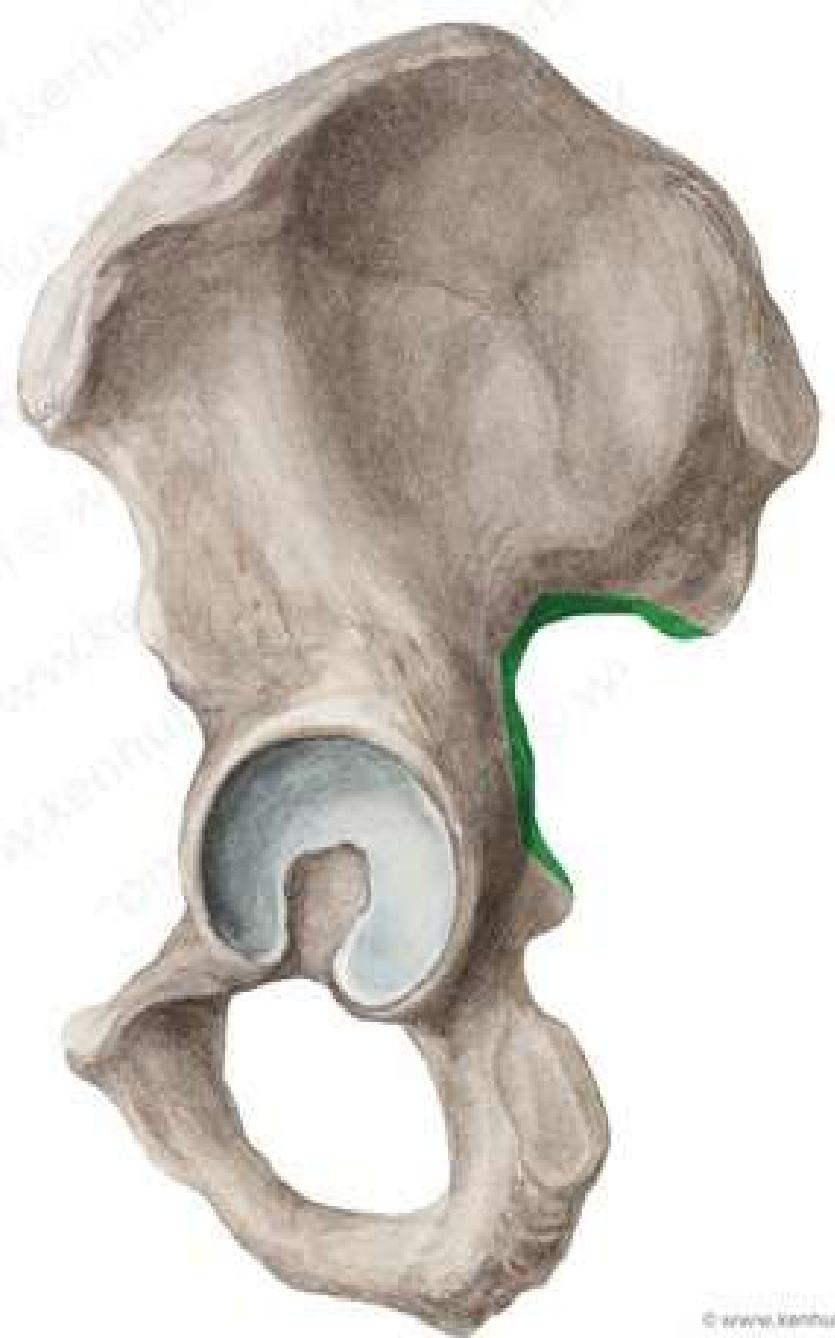

Greater sciatic notch

FEMUR



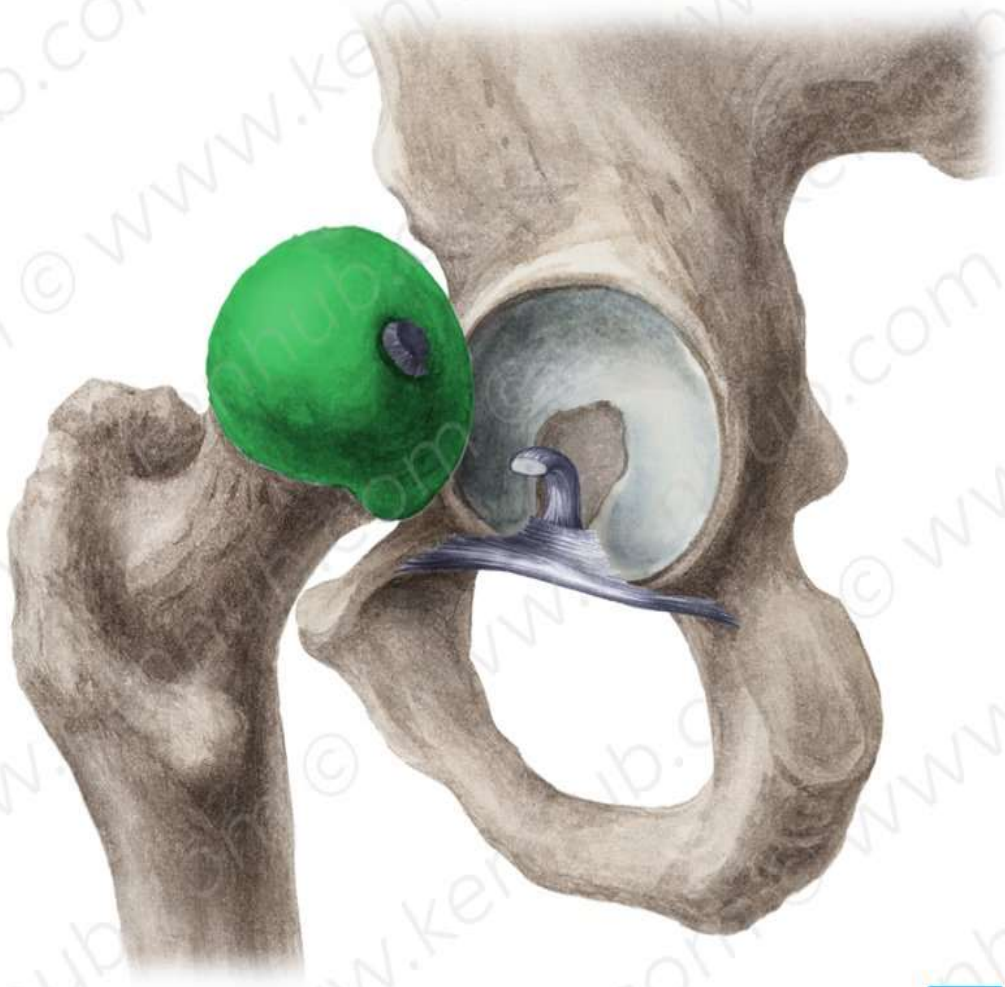

© www.kenhub.com

KEN
HUB

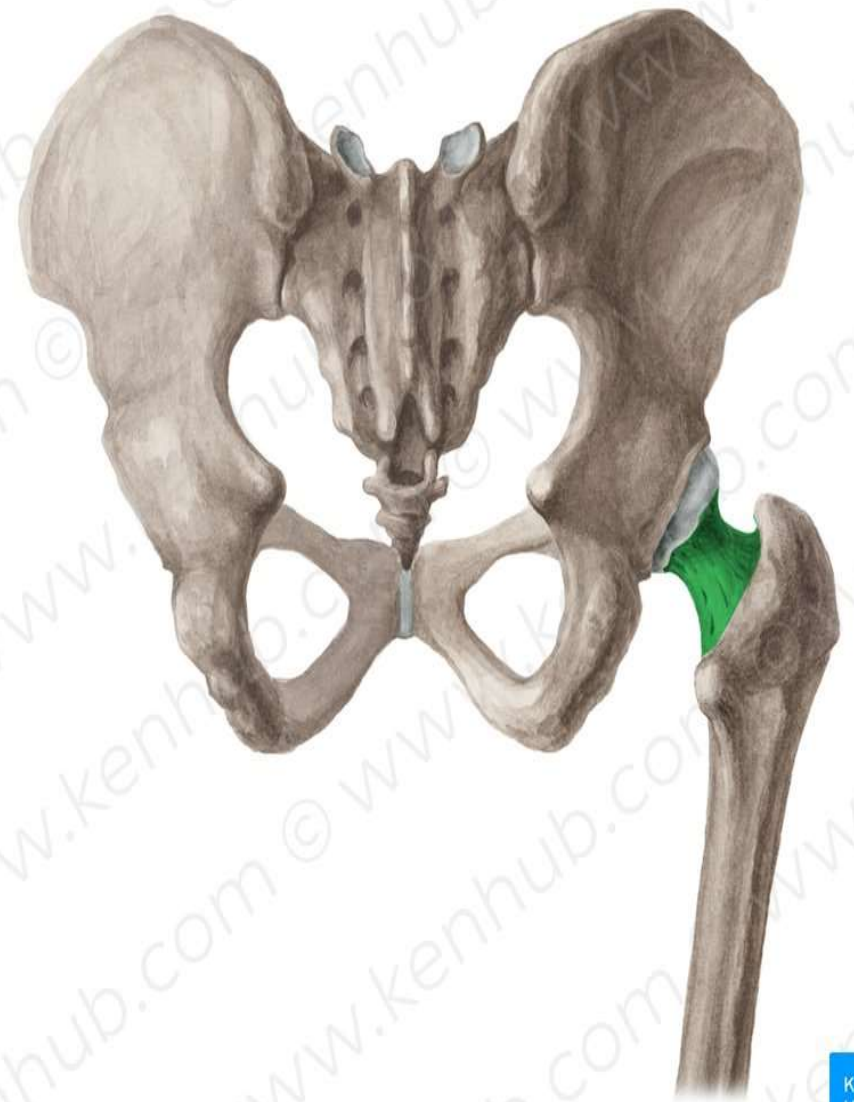

© www.kenhub.com

KEN
HUB

Head of the femur

Neck of the femur



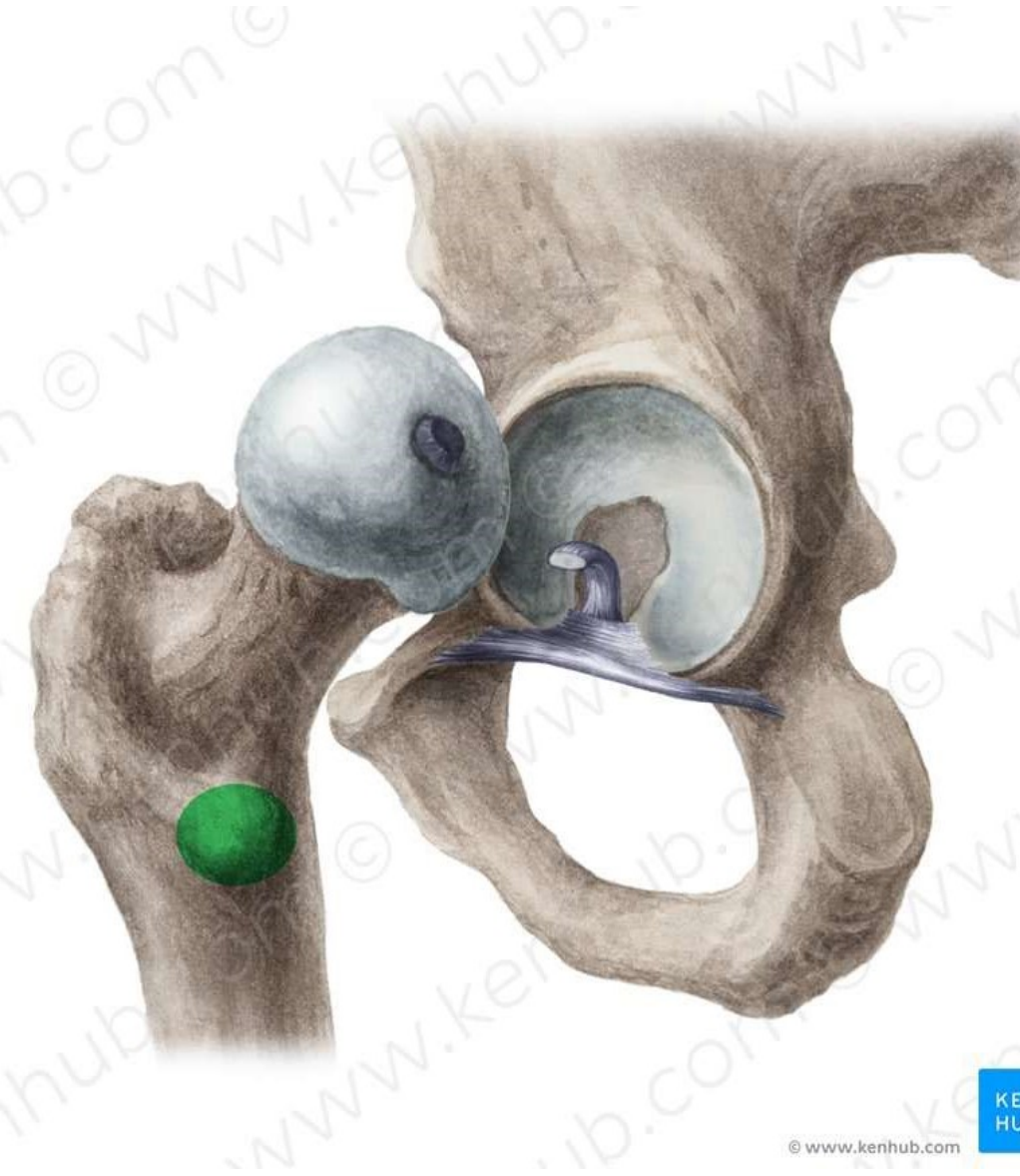

© www.kenhub.com



Lesser Trochanter



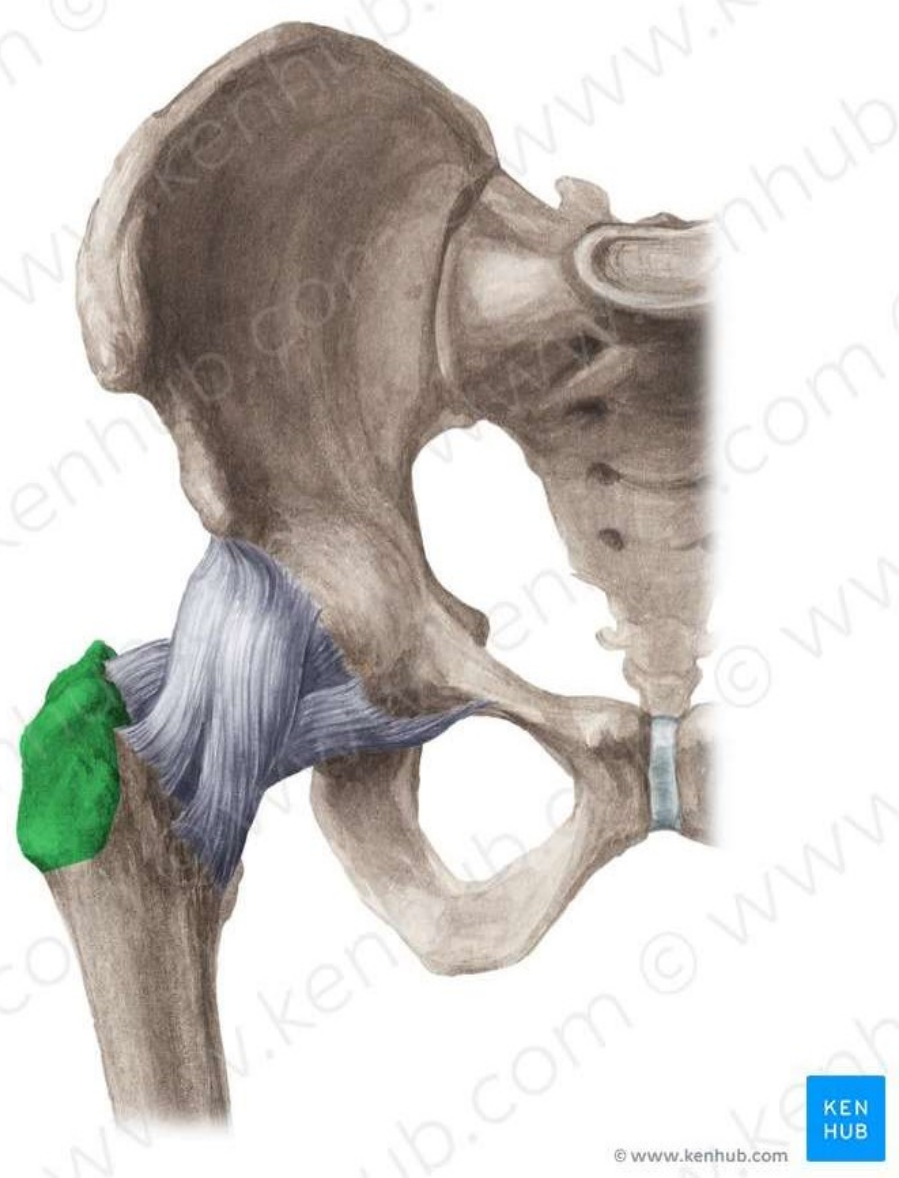

© www.kenhub.com

Greater Trochanter



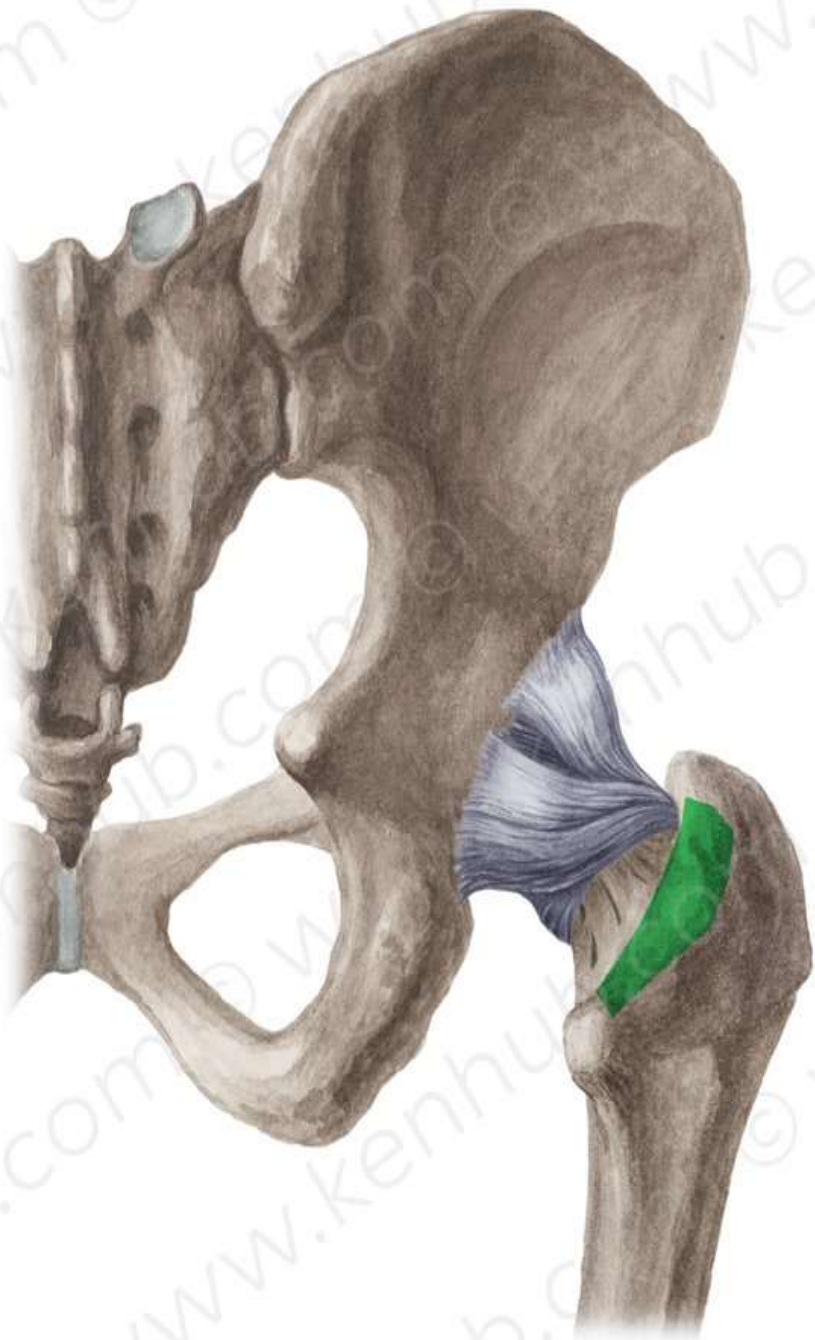

© www.kenhub.com

Intertrochanteric crest



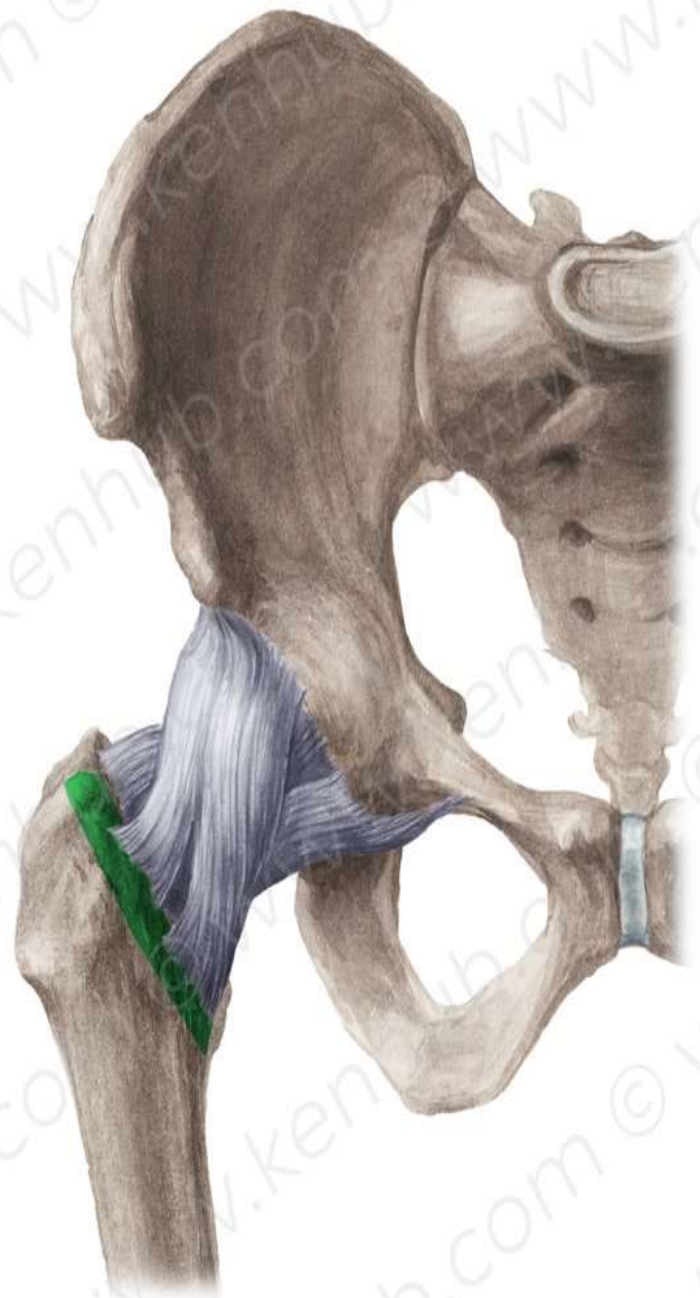

© www.kenhub.com

KEN
HUB

Intertrochanteric line

- 1-Linea Aspera
- 2-Medial supracondylar line
- 3-Lateral supracondylar line





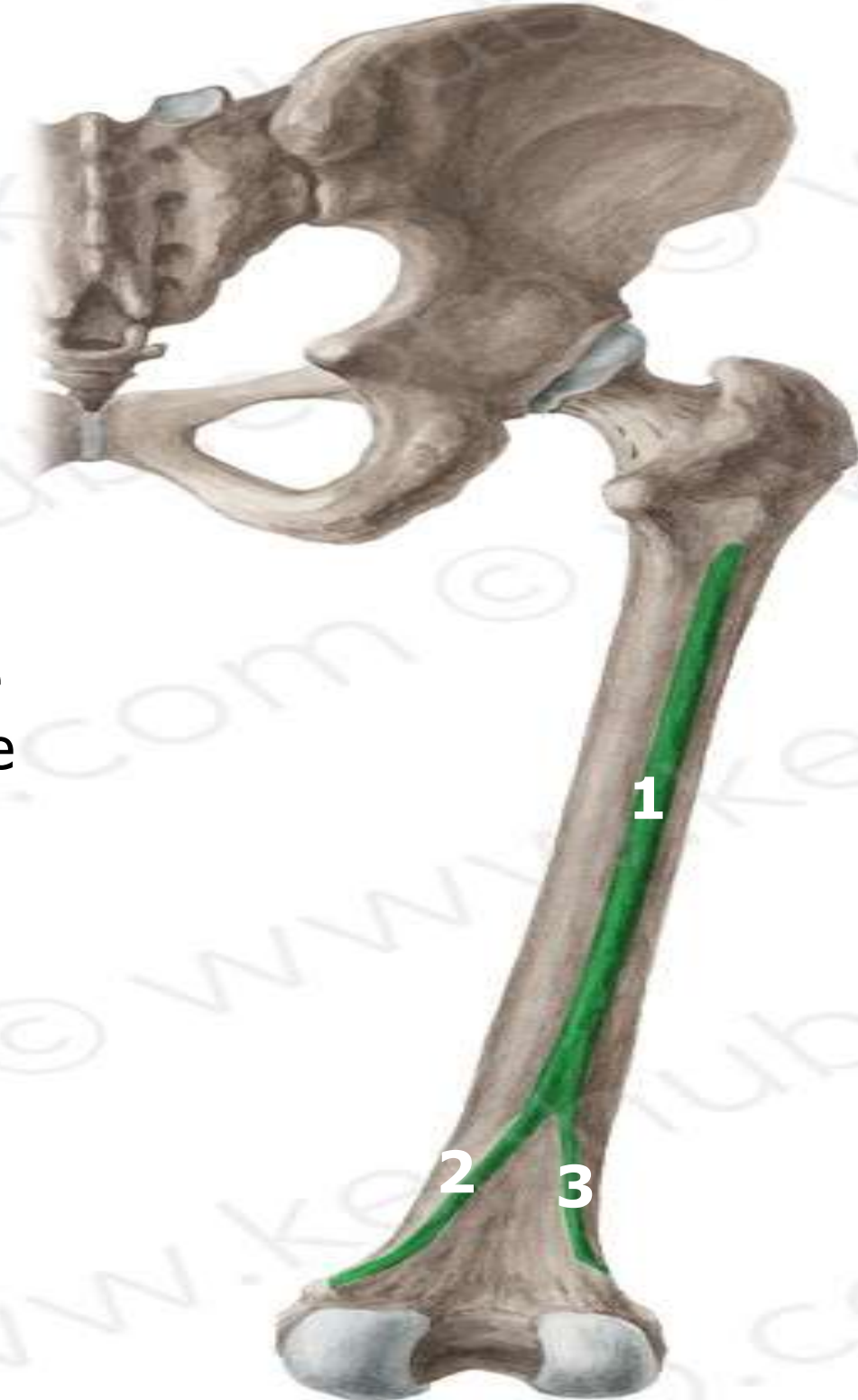

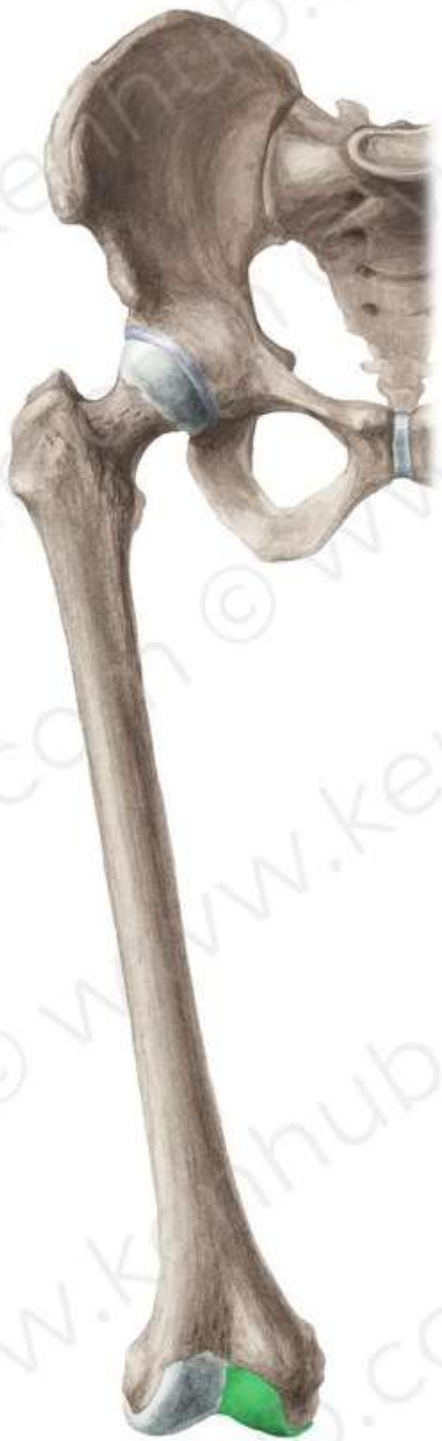

Medial condyle



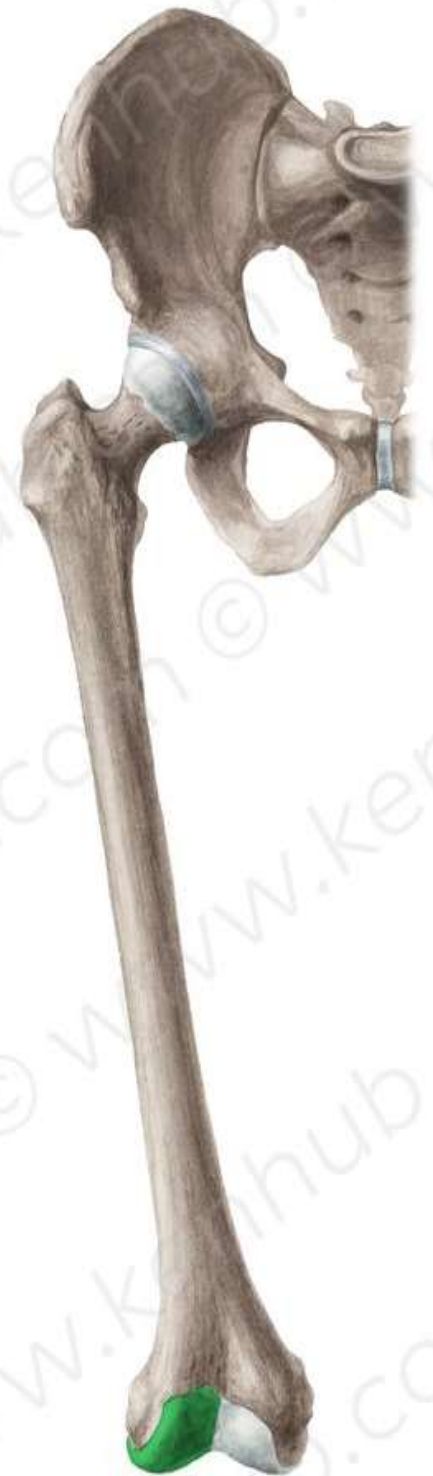

Lateral condyle

Tibia and fibula



© www.kenhub.com



MEDIAL TIBIAL CONDYLE



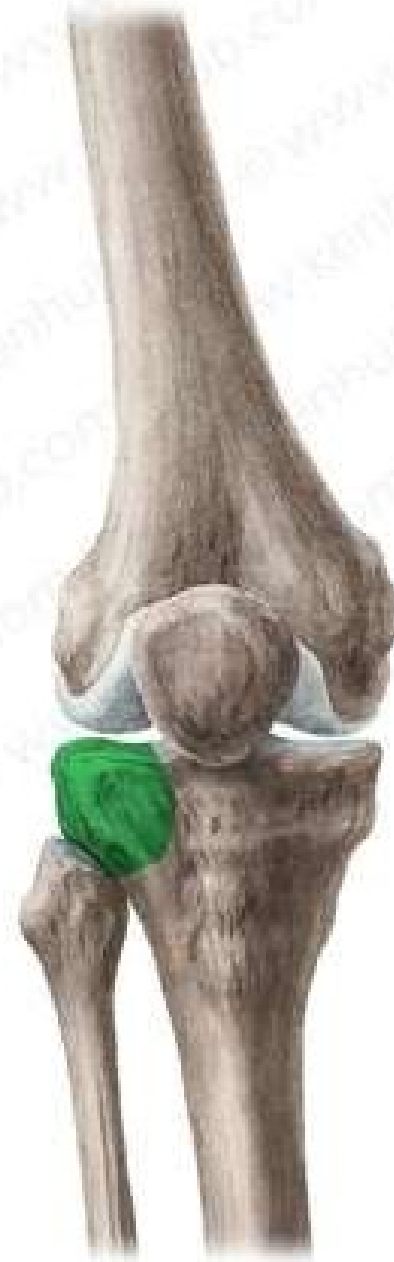

© www.kenhub.com



LATERAL TIBIAL CONDYLE



ANTERIOR TIBIAL TUBEROCITY



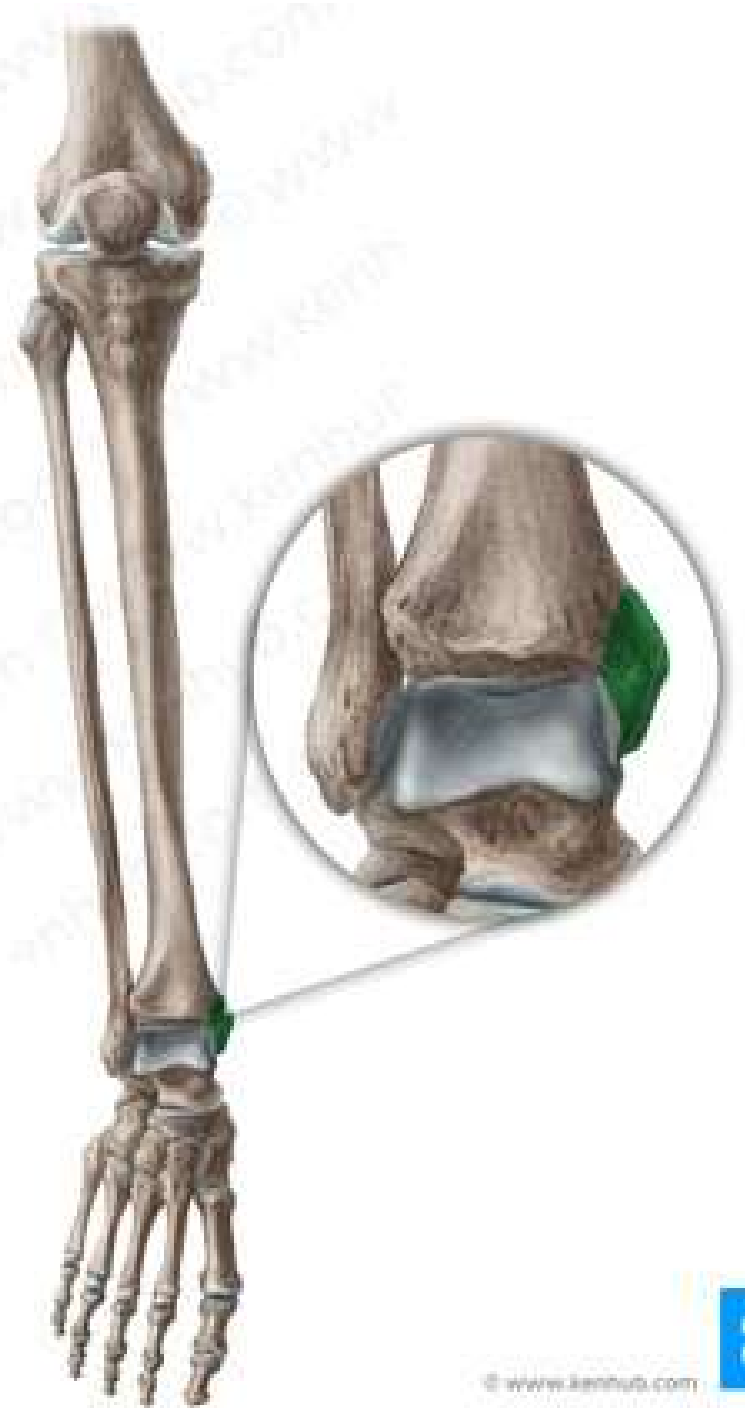

MEDIAL MALLEOLUS OF THE TIBIA



HEAD OF THE FIBULA



NECK OF THE FIBULA



LATERAL MALLEOLUS OF THE FIBULA



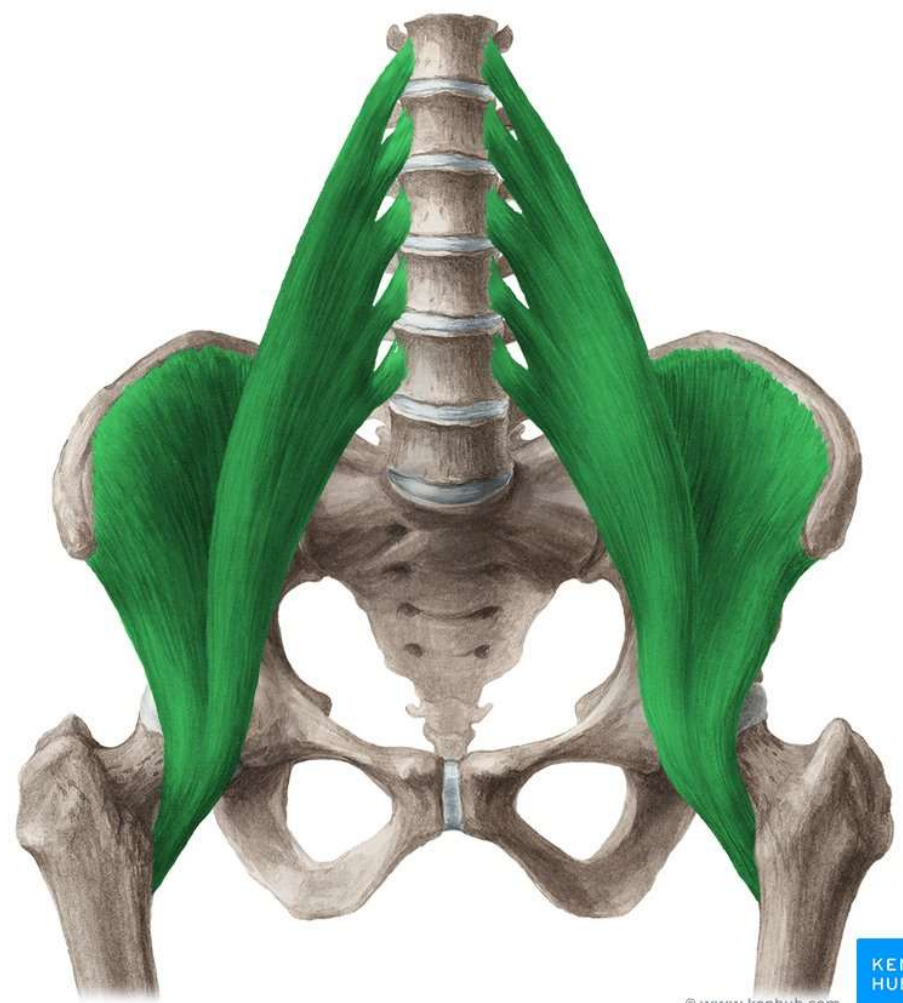

ILEOPSOAS MUSCLE



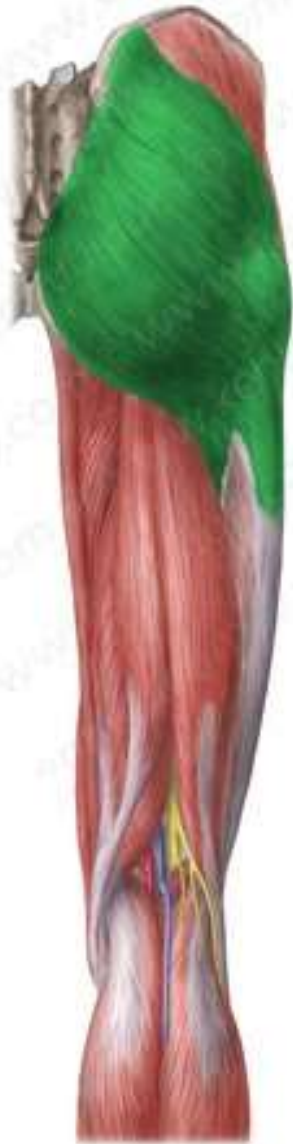

© www.kenhub.com



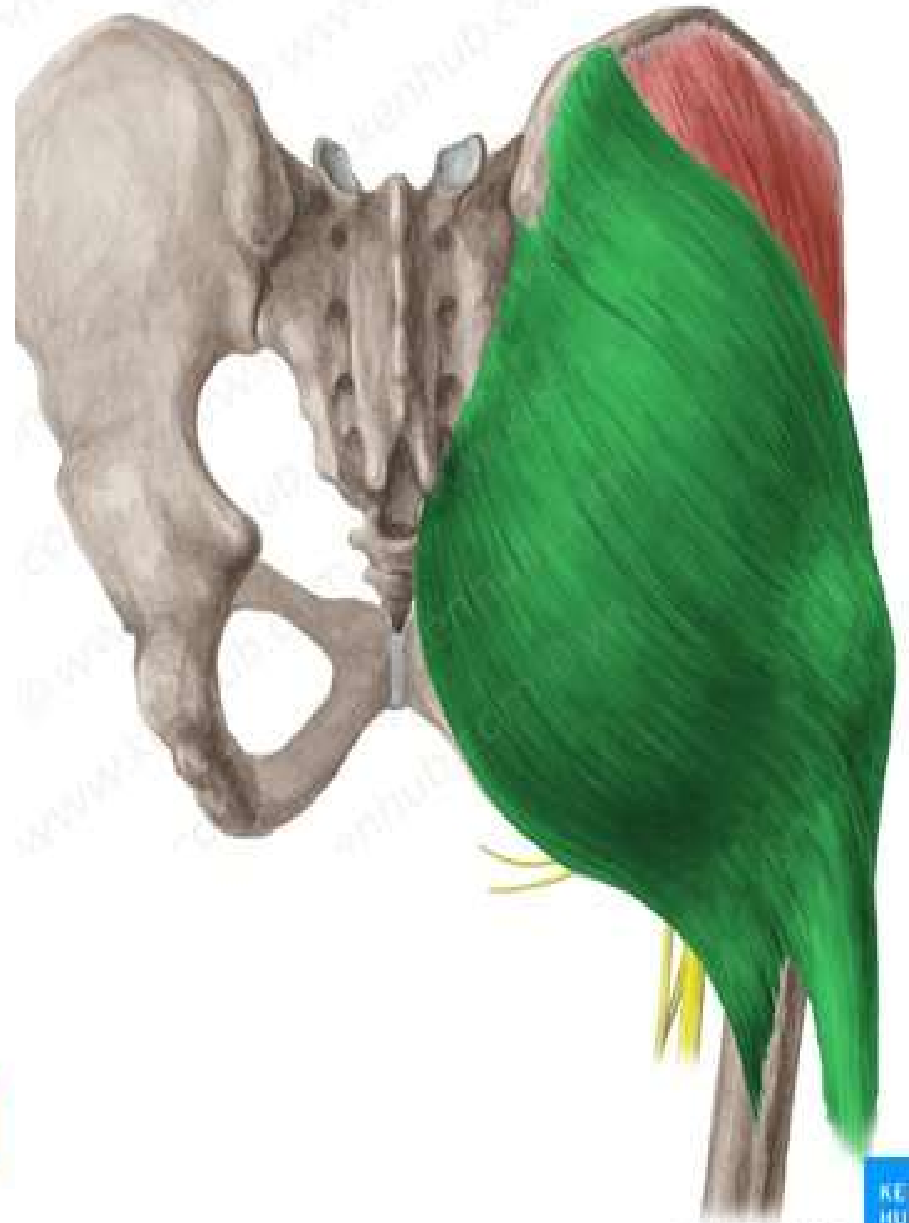

© www.kenhub.com



GLUTEUS MAXIMUS MUSCLE



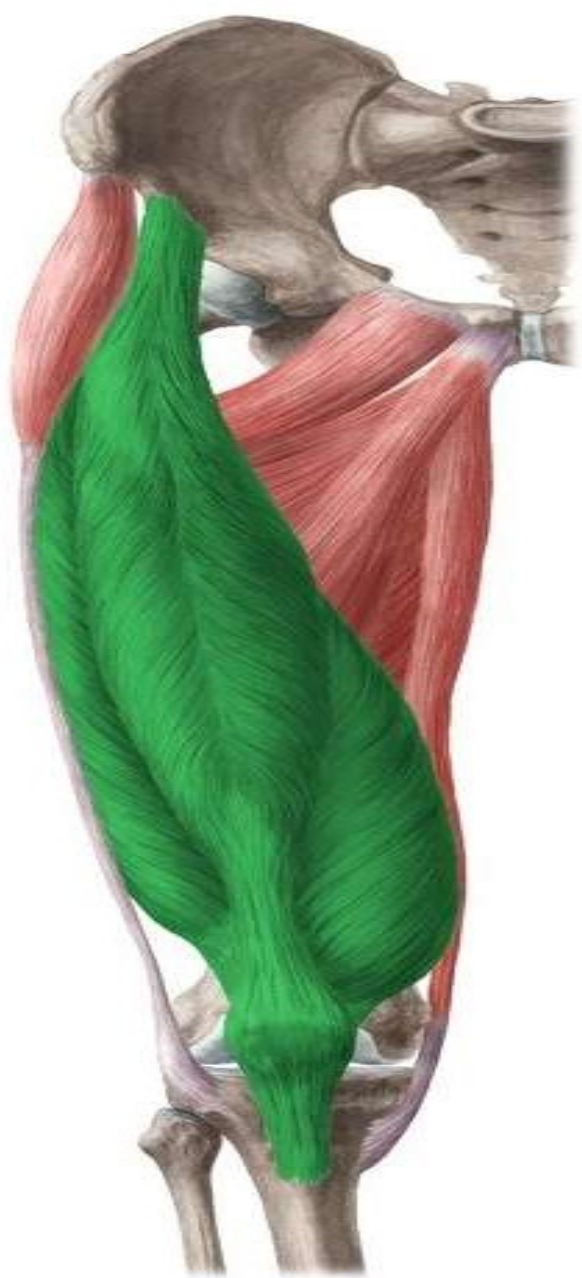

QUADRICEPS MUSCLE



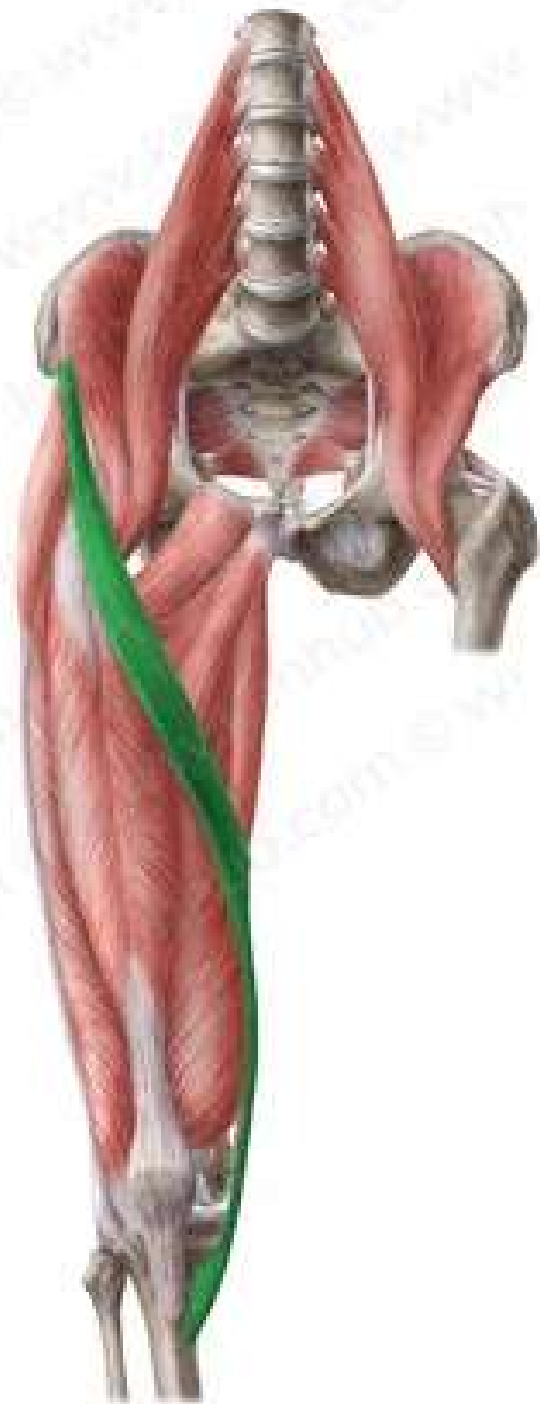

SARTORIUS MUSCLE



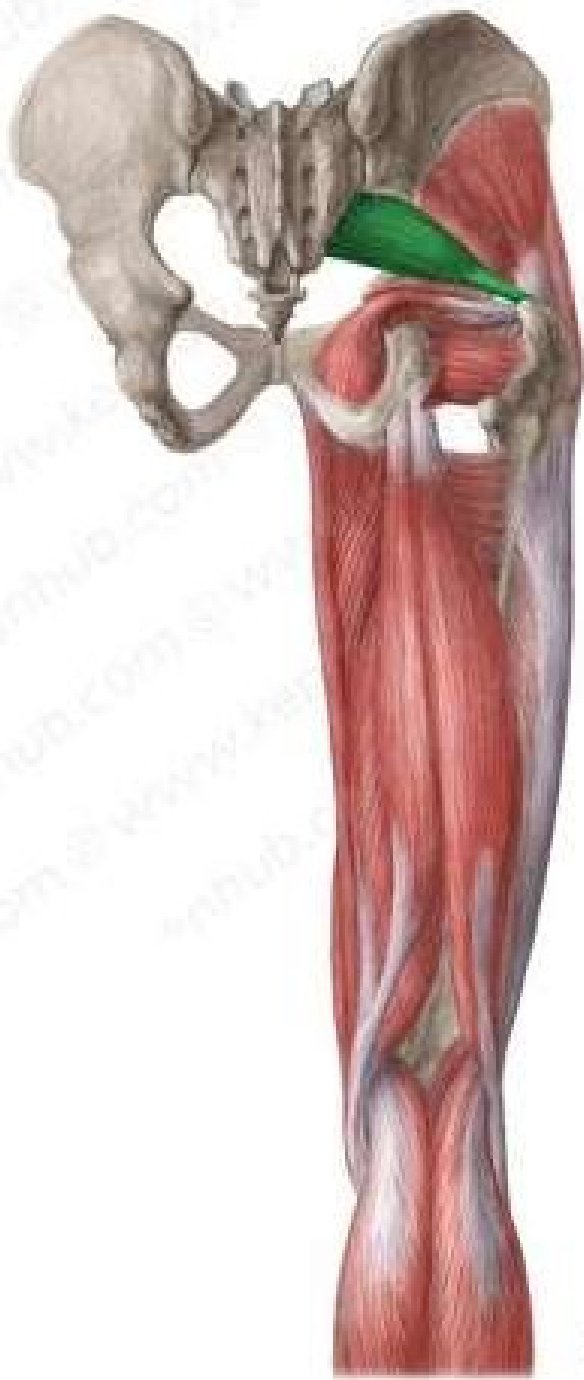

PIRIFORMIS MUSCLE

© www.kerhub.com



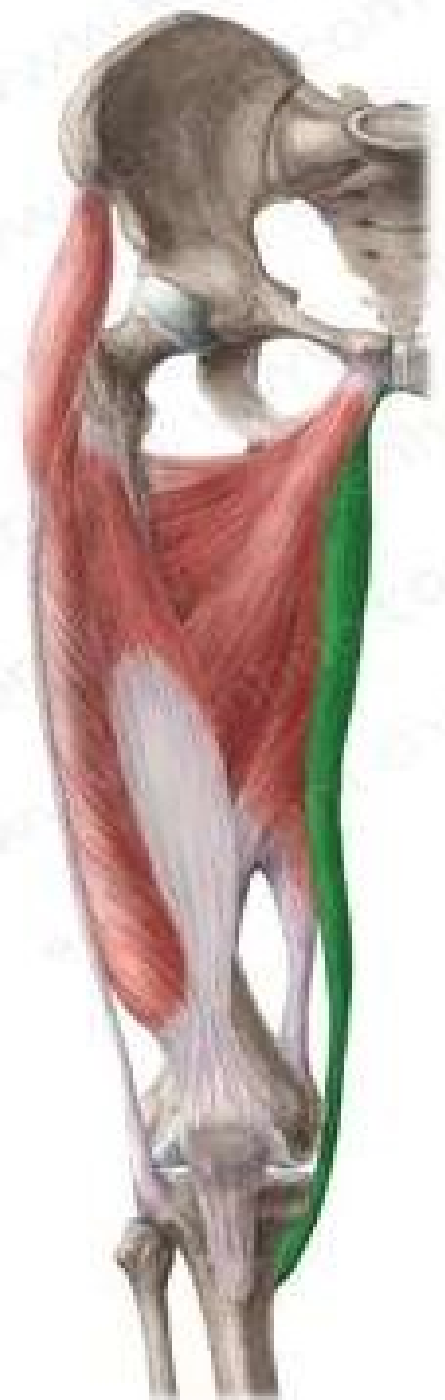

GRACILIS MUSCLE



ADDUCTOR LONGUS MUSCLE



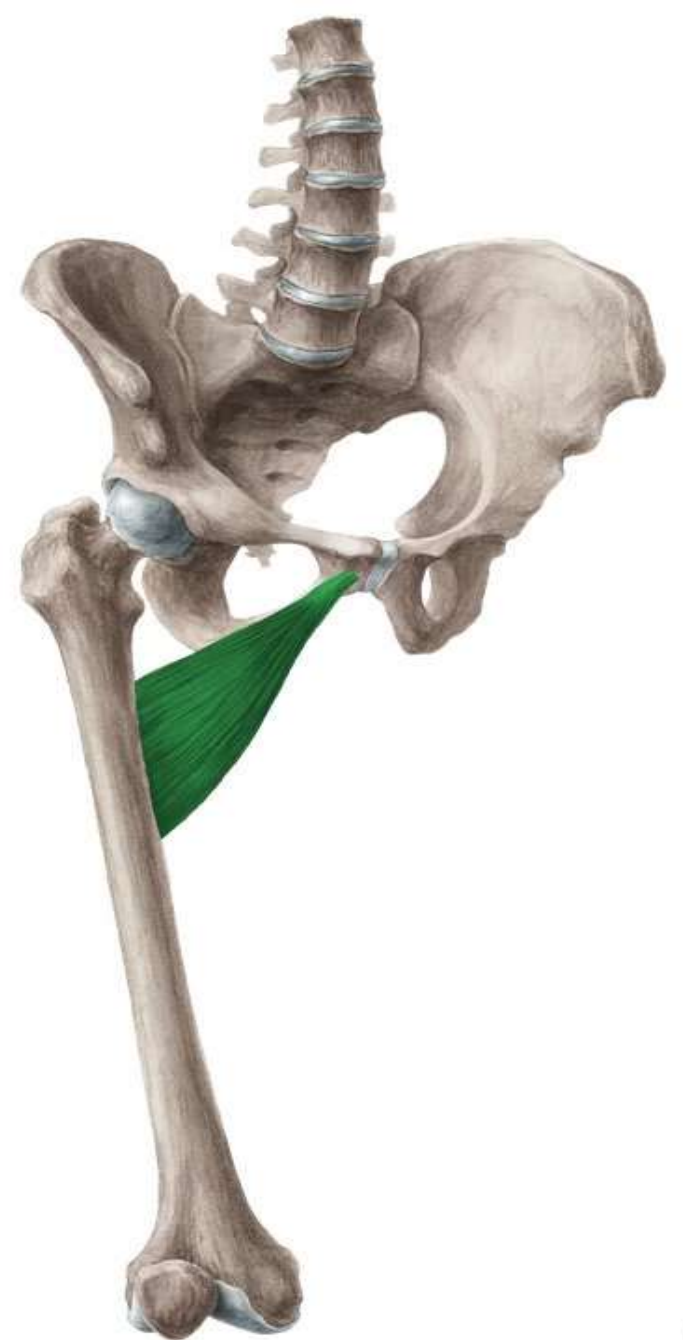

ADDUCTOR BREVIS MUSCLE



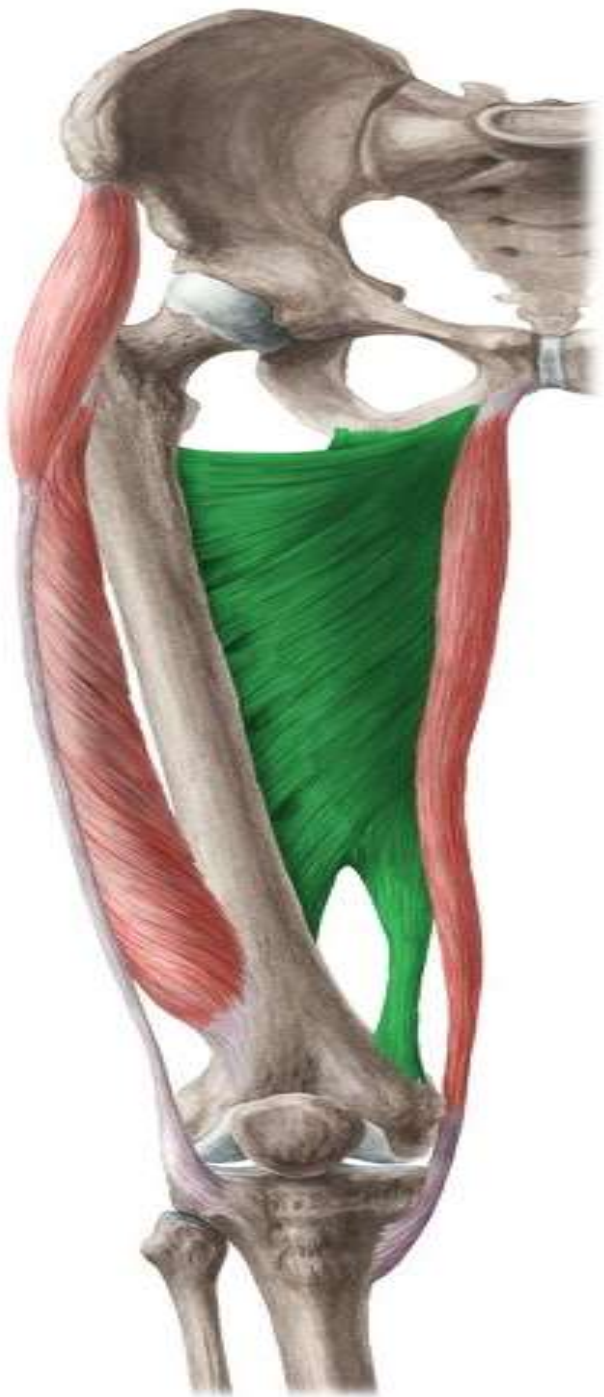

ADDUCTOR MAGNUS MUSCLE



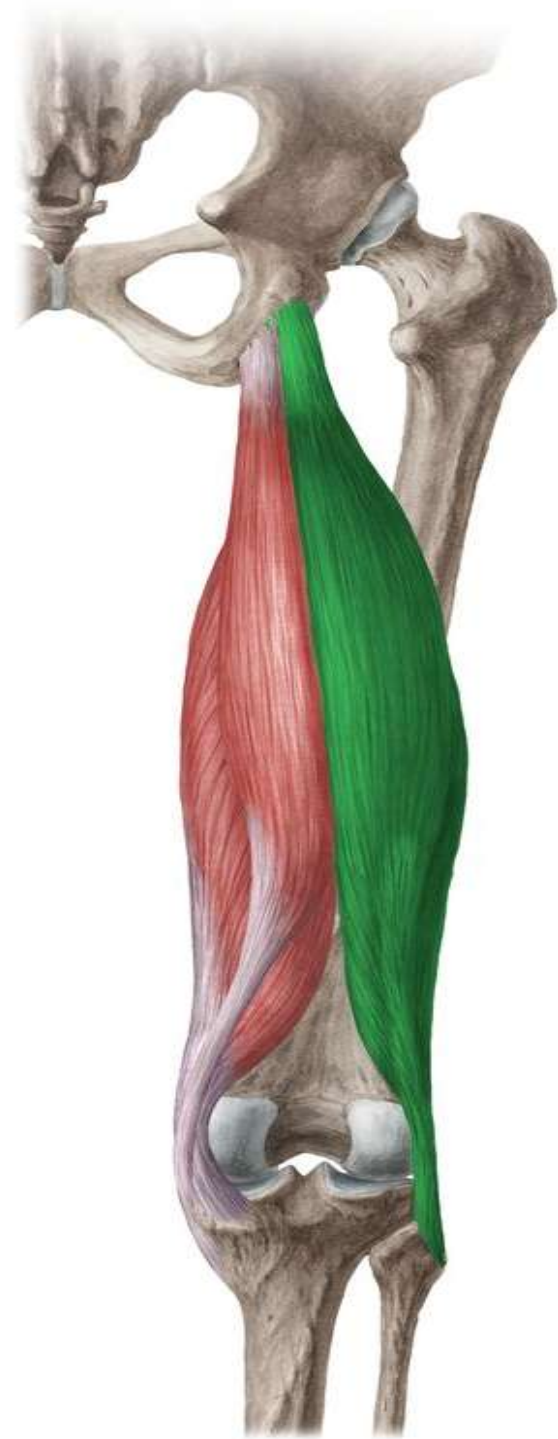

BICEPS FEMORIS MUSCLE



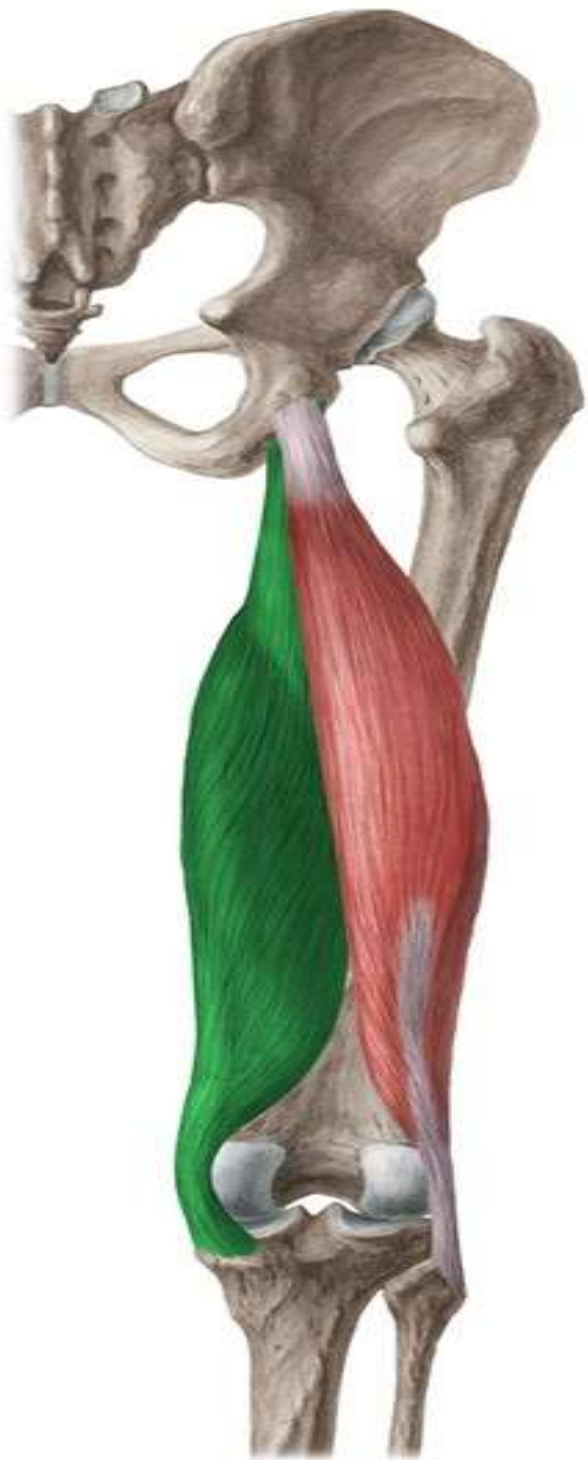

SEMITENDINOSUS MUSCLE



© www.kenhub.com



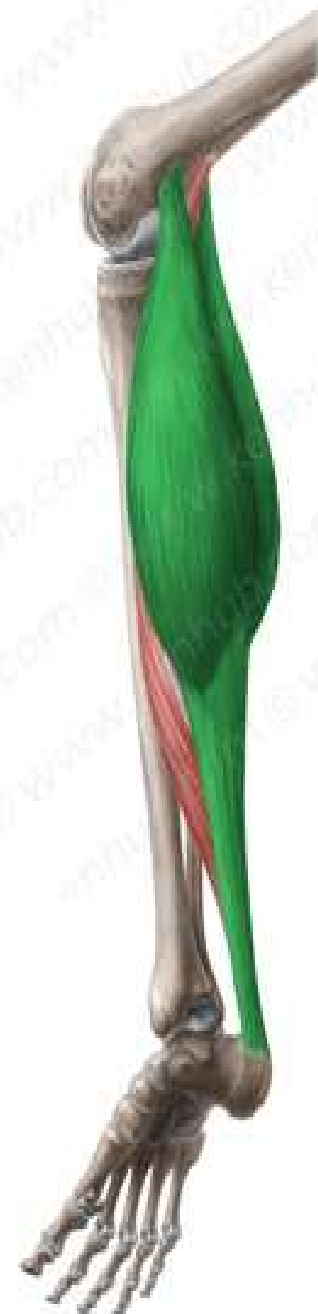

© www.kenhub.com



GASTROCNEMIUS MUSCLE



SOLEUS MUSCLE



POPLITEUS MUSCLE



© www.kennhub.com

FLEXOR HALLUCIS LONGUS MUSCLE



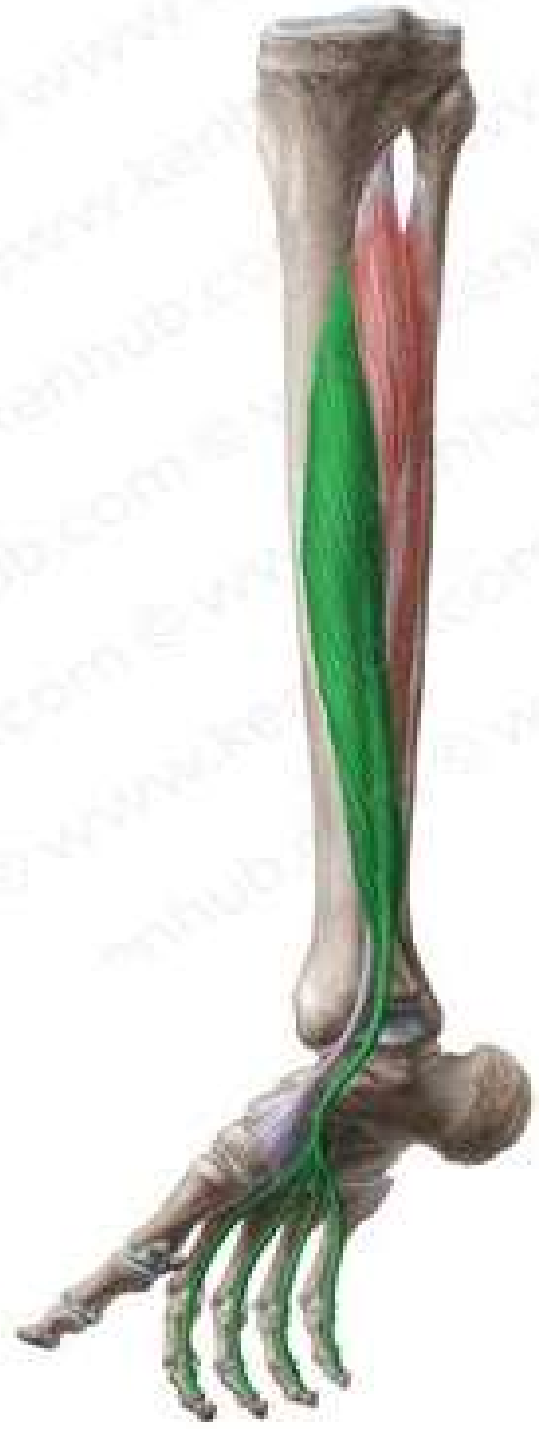

© www.kennhub.com

FLEXOR DIGITORUM LONGUS MUSCLE

TIBIALIS POSTERIOR MUSCLE



© www.k

EXTENSOR DIGITORUM LONGUS MUSCLE



© www.kenhub.com



TIBIALIS ANTERIOR MUSCLE

EXTENSOR HALLUCIS BREVIS MUSCLE



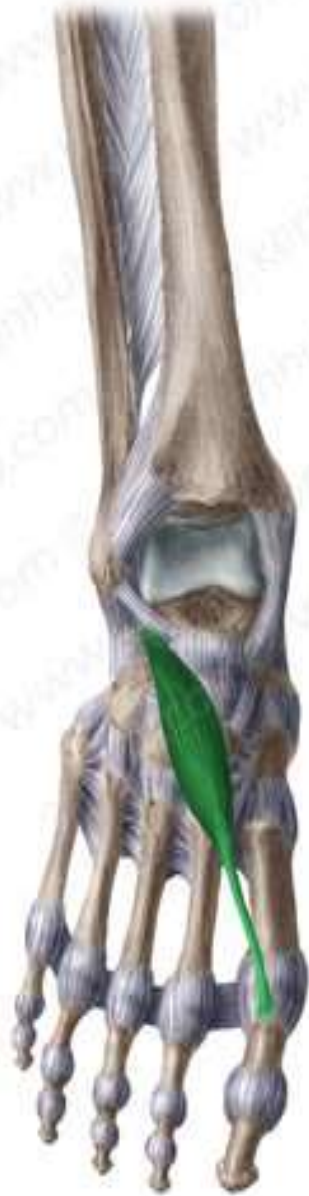

© www.kenhub.com



EXTENSOR DIGITORUM BREVIS MUSCLE



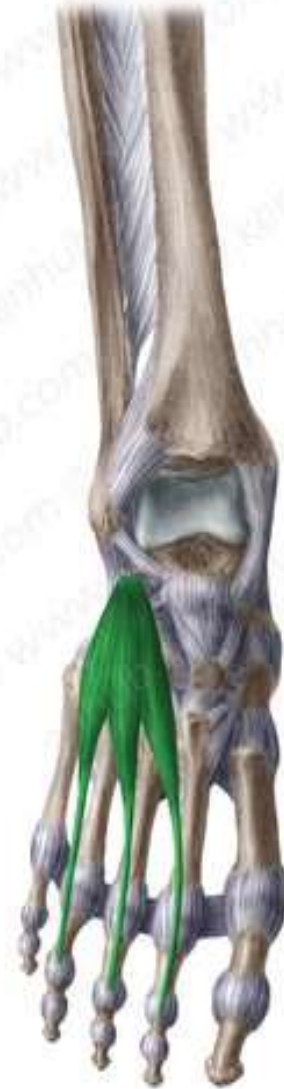

© www.kenhub.com



THEY ARE ONE MUSCLE



© www.kenhub.com

EXTENSOR HALLUCIS LONGUS MUSCLE

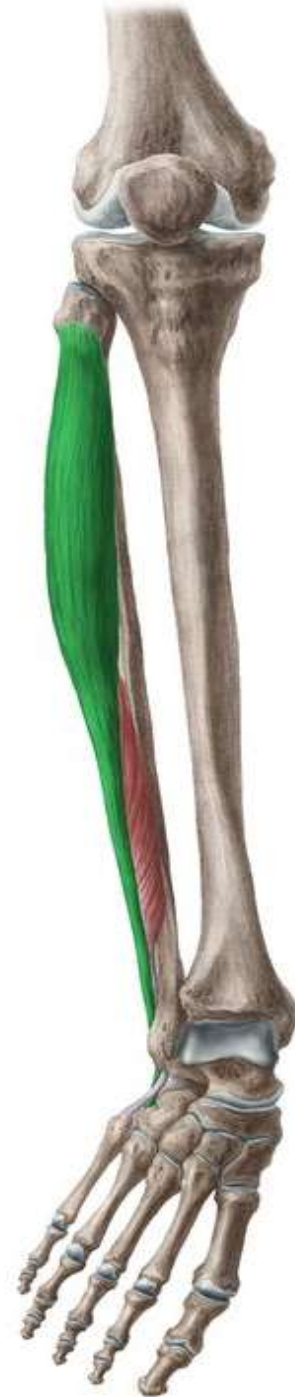

© www.kenhu

PERONEUS LONGUS MUSCLE



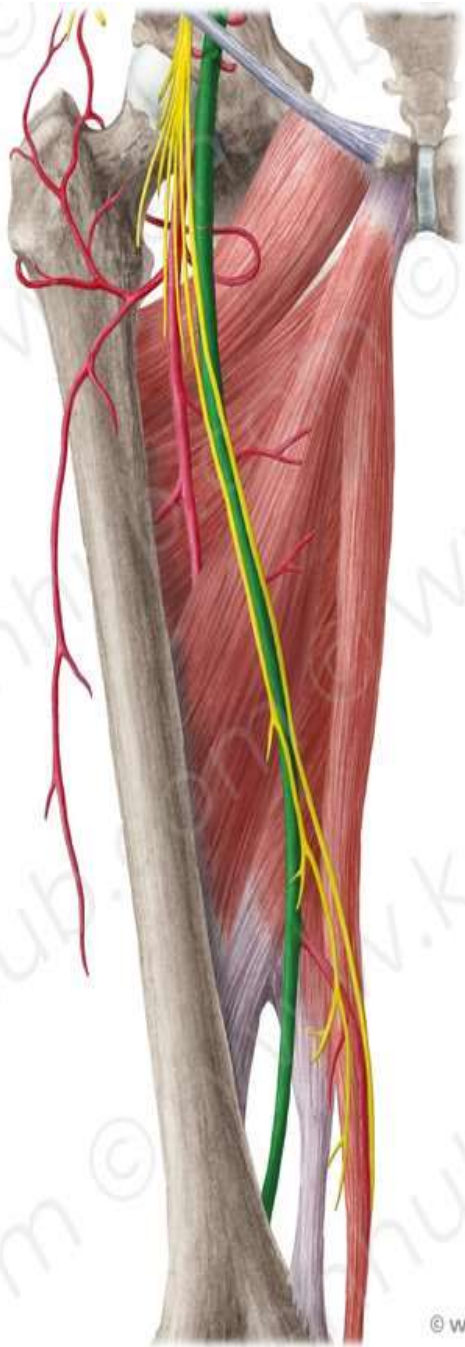

© www.kenhub.com



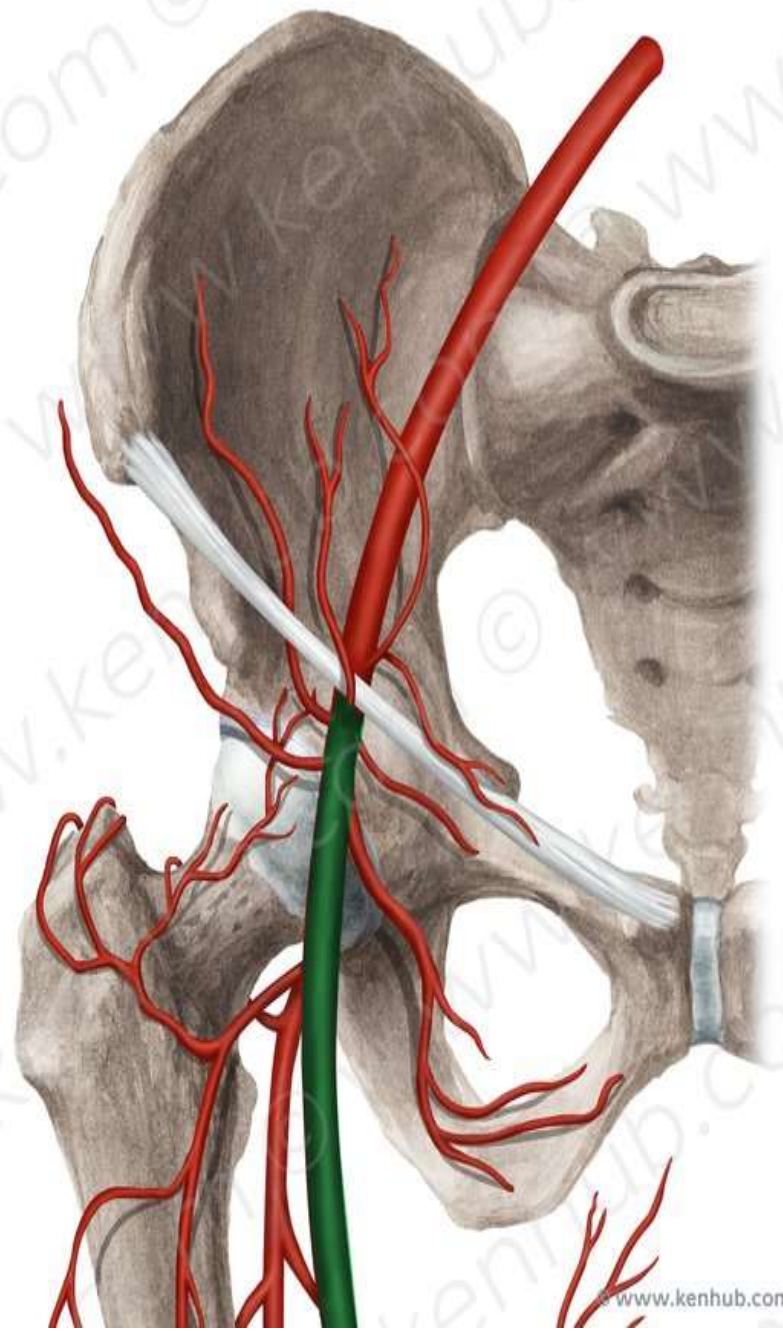

www.kenhub.com



Femoral artery (GREEN)



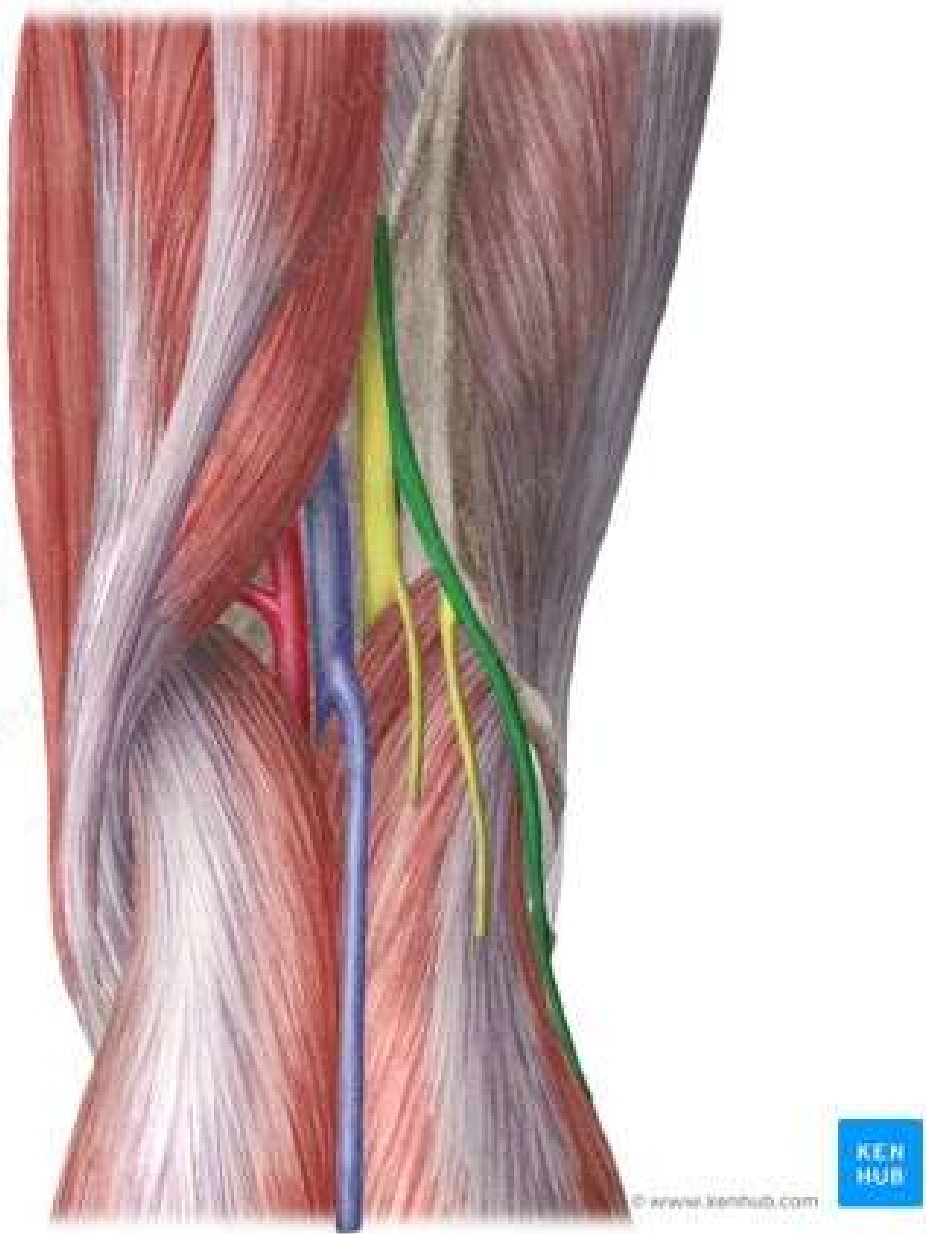

Common peroneal nerve in the popliteal fossa (green)



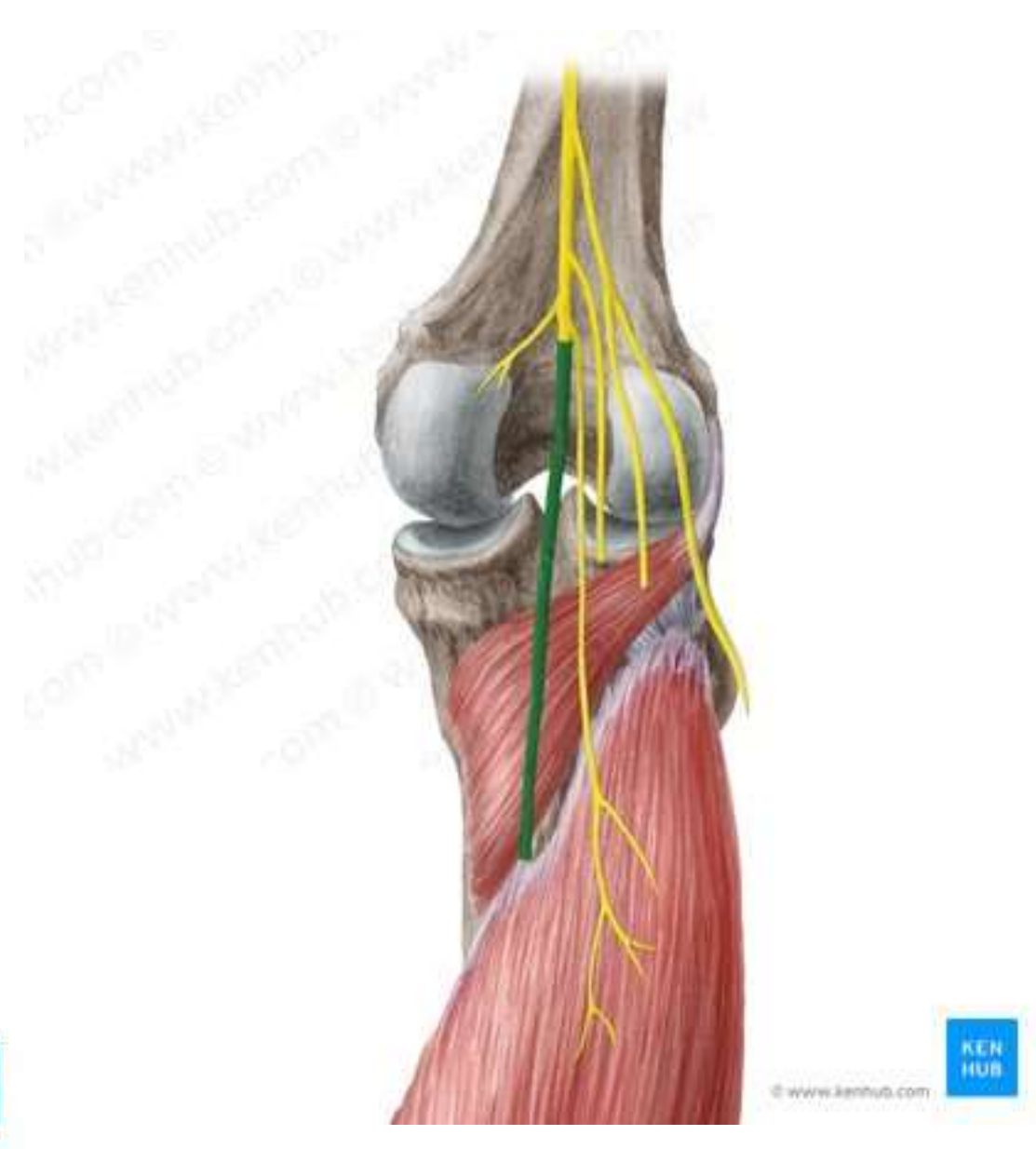

Tibial nerve in the popliteal fossa (green)



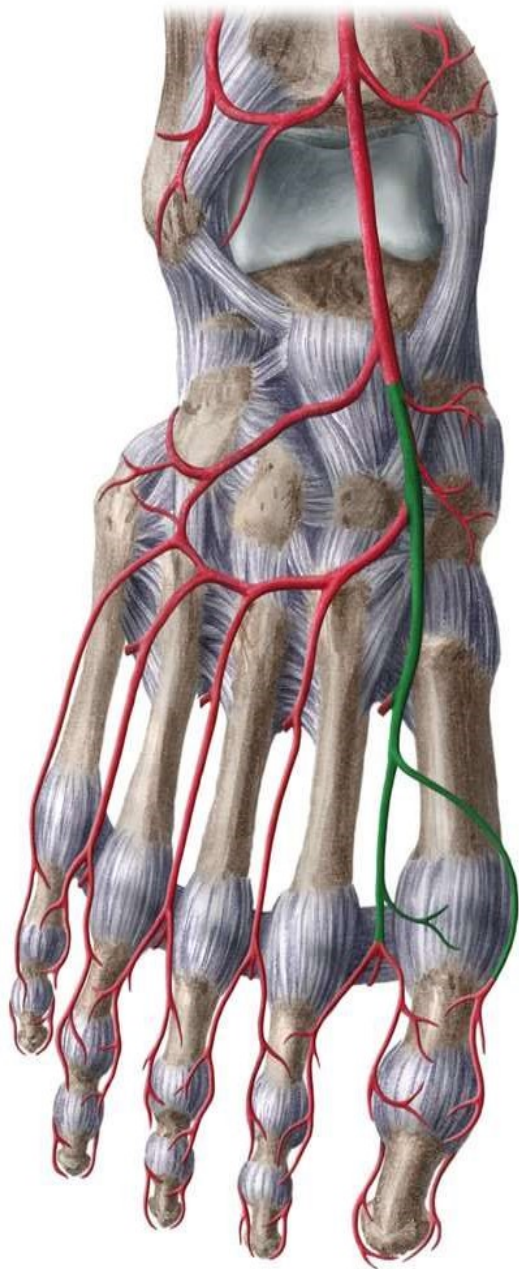

© www.kenhub



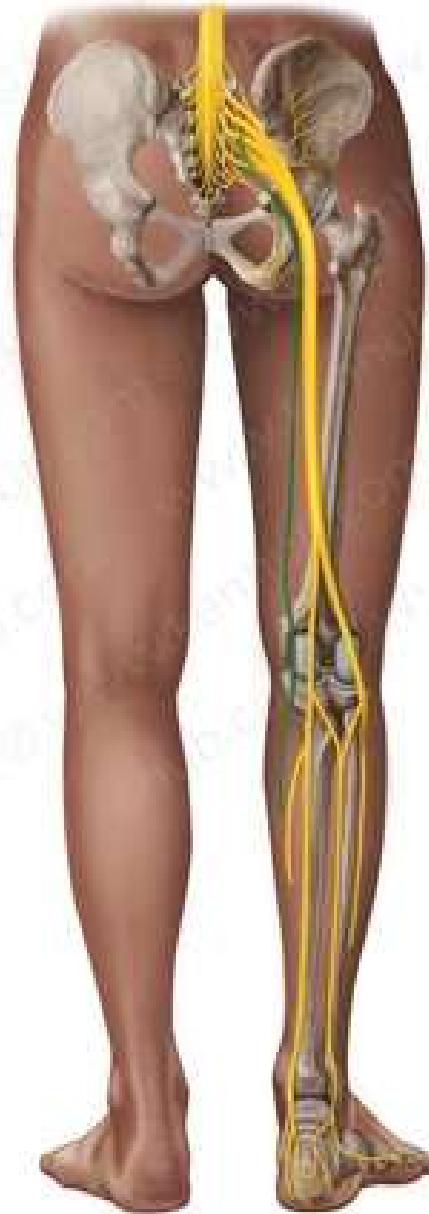

© www.kenhub.com



DORSALIS PEDIS ARTERY (GREEN)

SCIATIC NERVE AND ITS DIVISIONS (yellow)