

**The University Of Jordan
Faculty Of Medicine
Anatomy Department**



Tibia ,Fibula and Foot

Dr. Maha ELBeltagy

Associate Prof. of Anatomy. The University Of Jordan

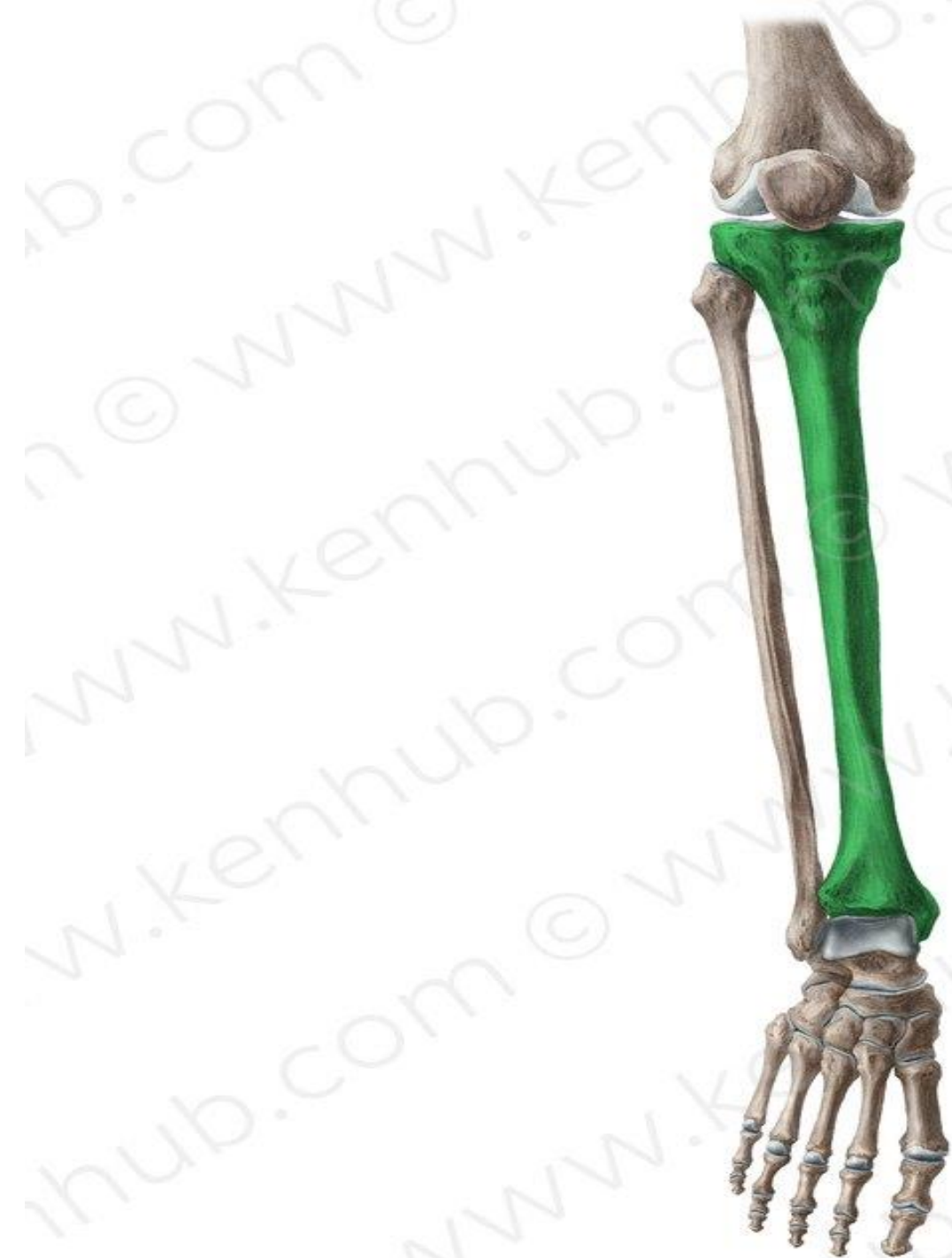

**Patella
tendon**



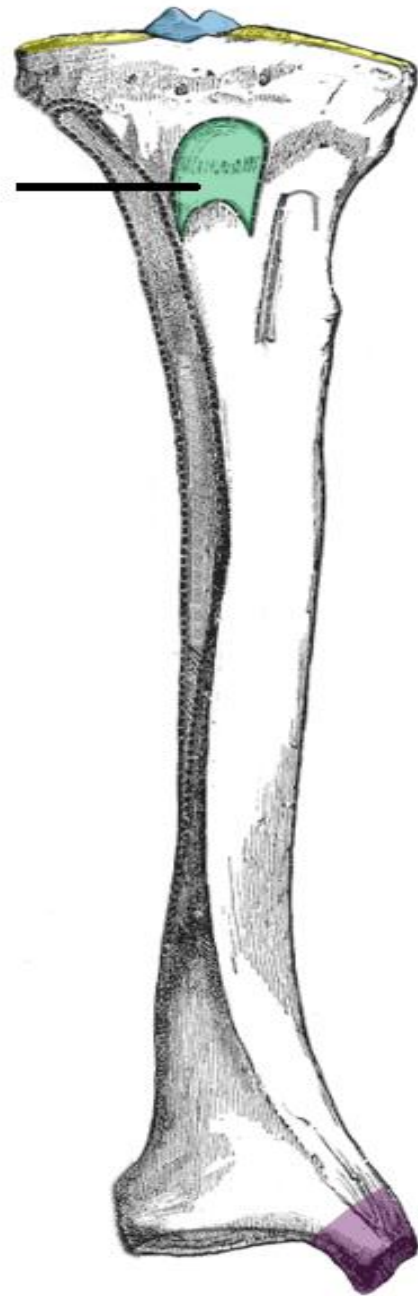

Anterior

**Soleal
line**



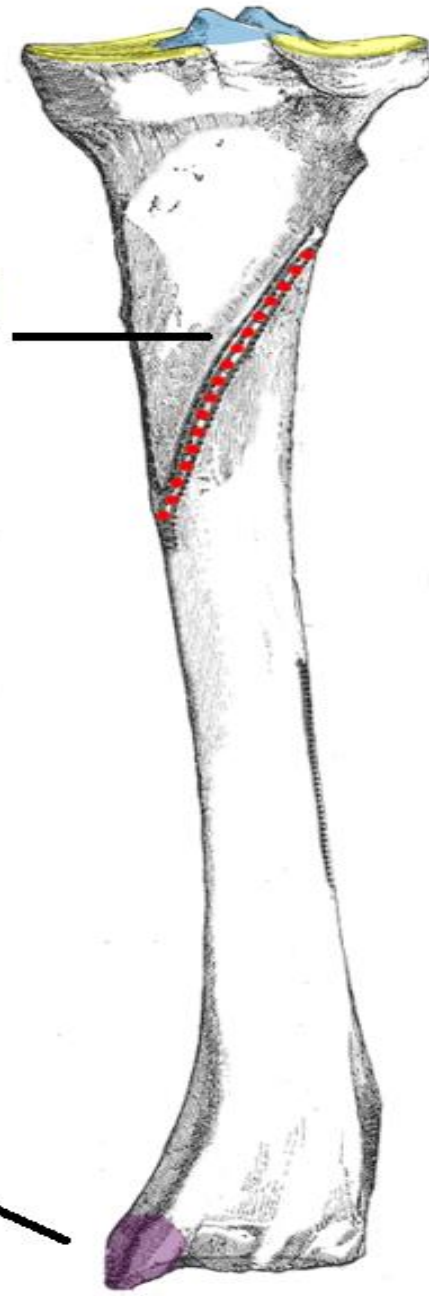

Posterior

**Medial
malleolus**

Anterior

Intercondylar Area

Tibial tuberosity

Medial condyle

Lateral condyle

Intercondylar eminence

Posterior



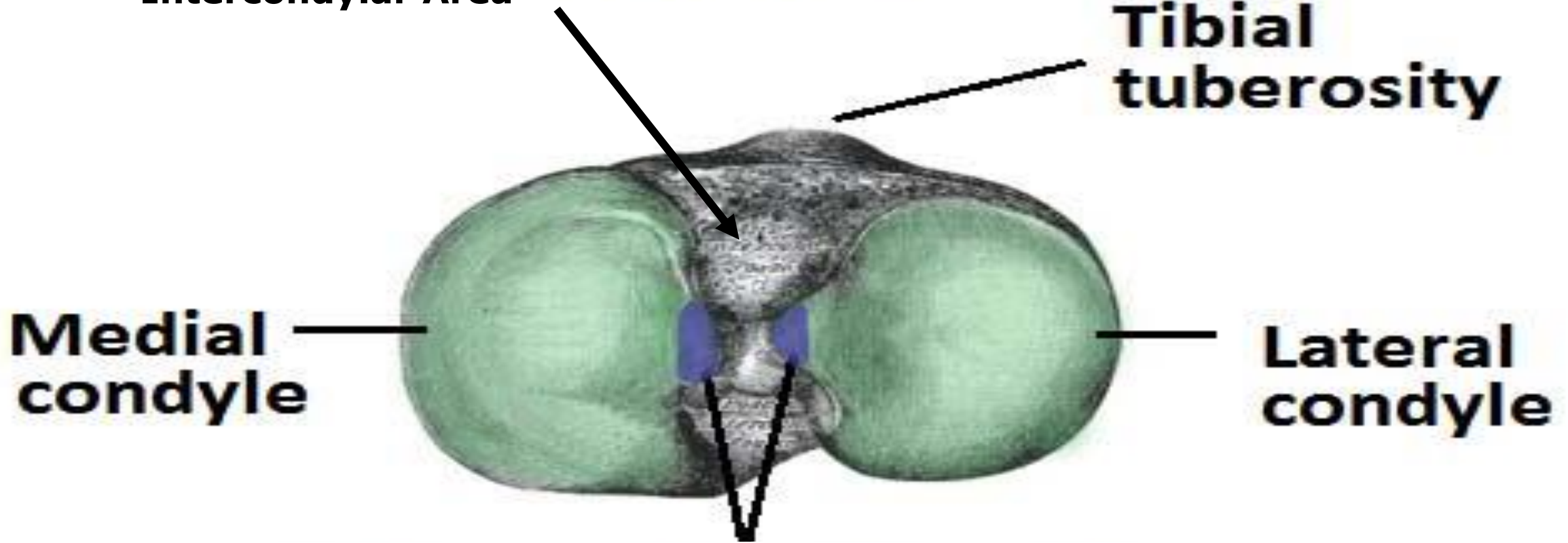

Anterior



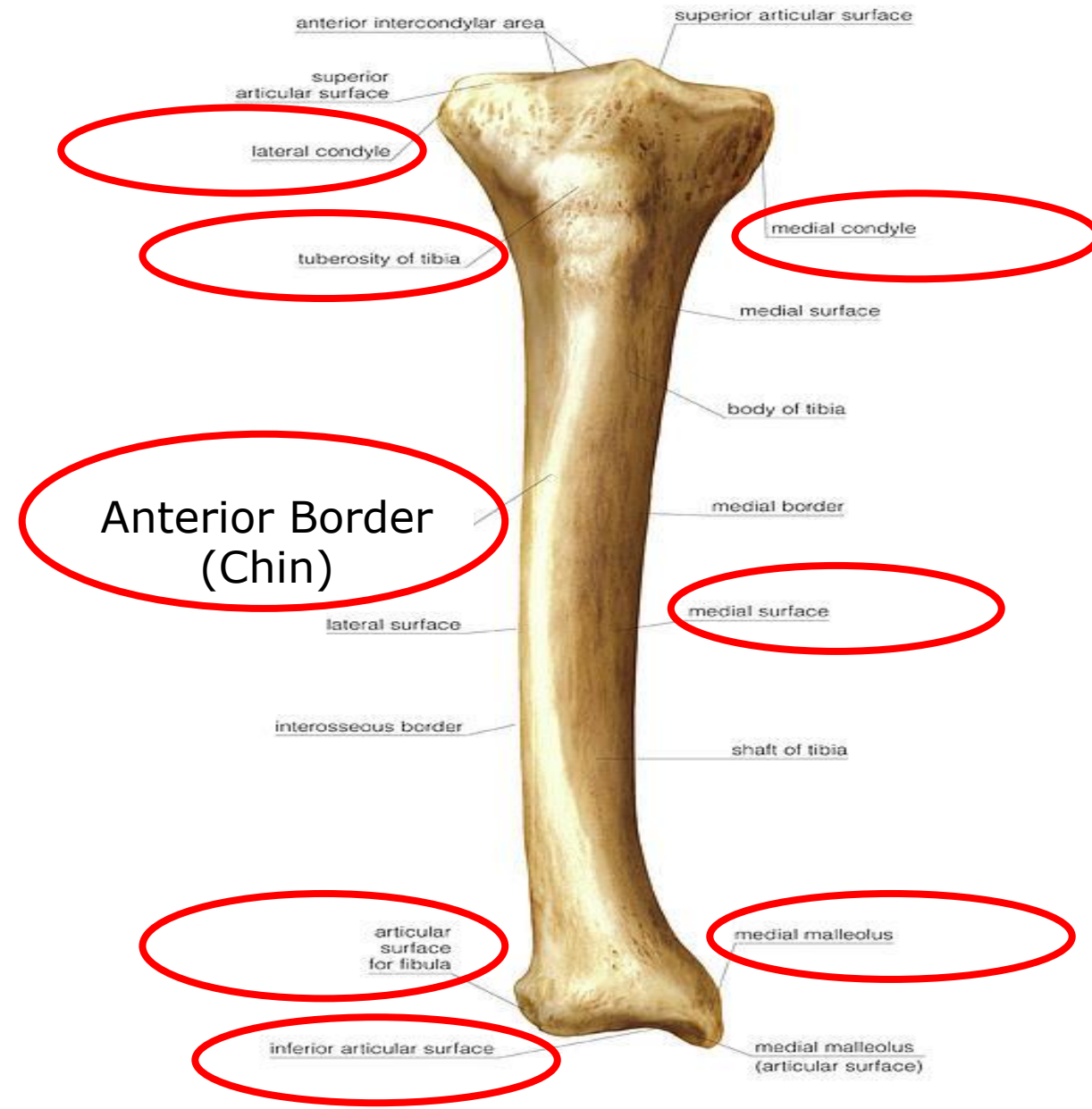

Posterior



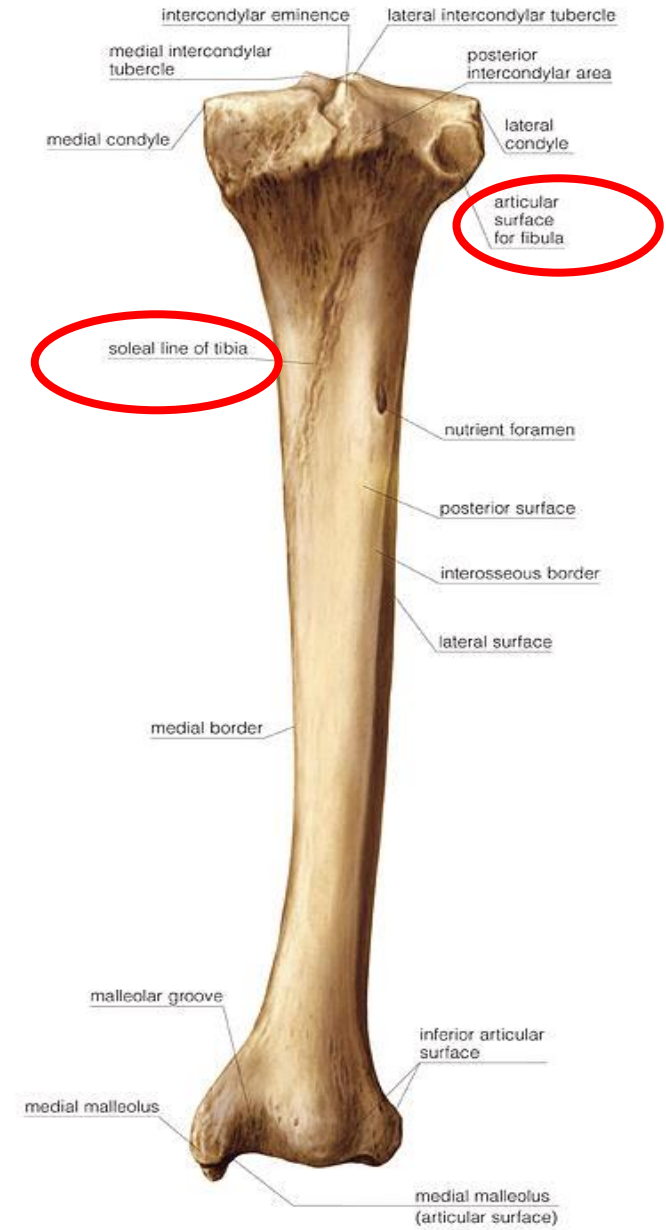

TEST YOUR KNOWLEDGE

Tibial tuberosity



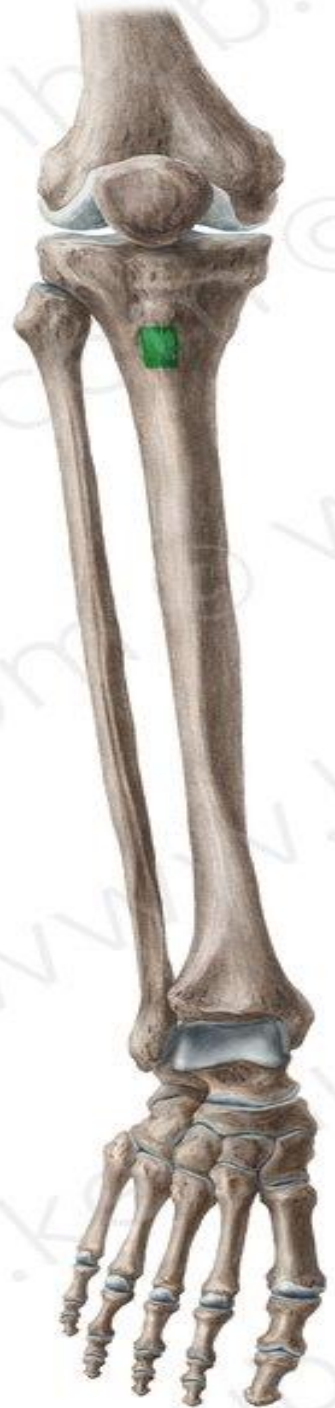

Soleal line



Anterior border (Chin of the tibia)



Medial (subcutaneous surface)



Intercondylar eminence



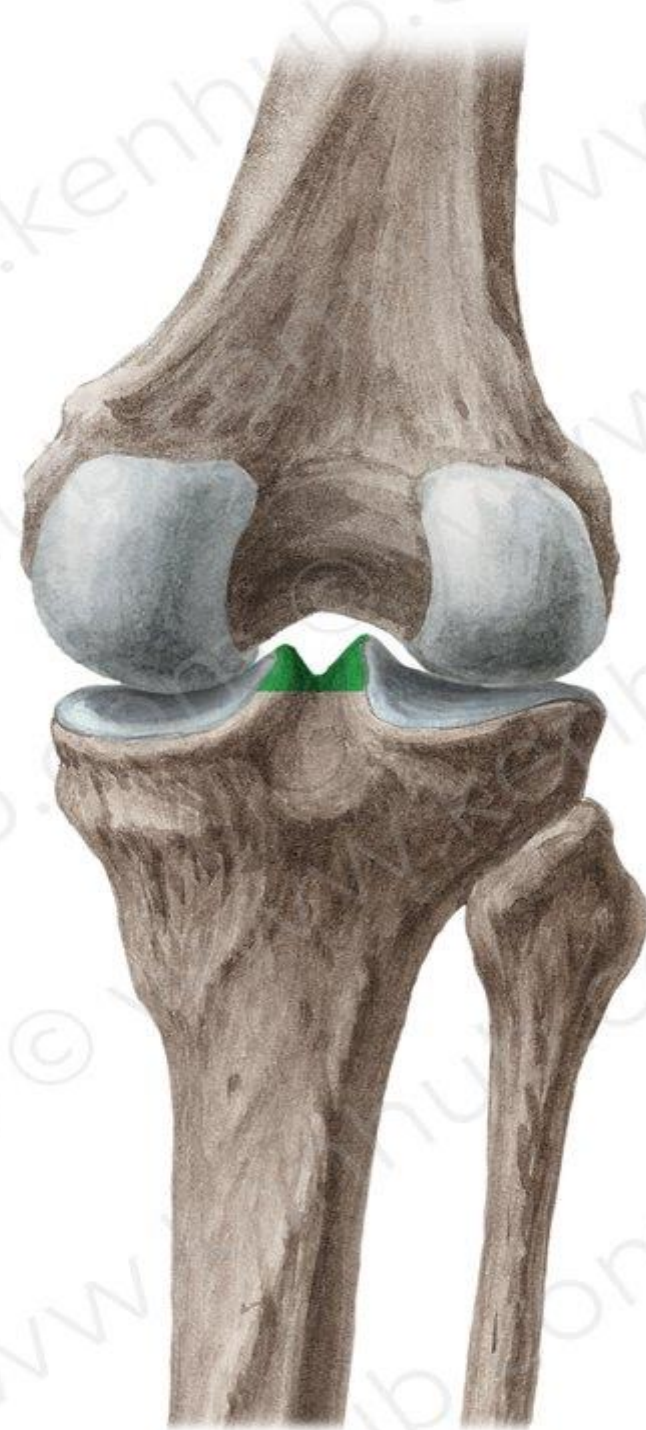

Medial condyle



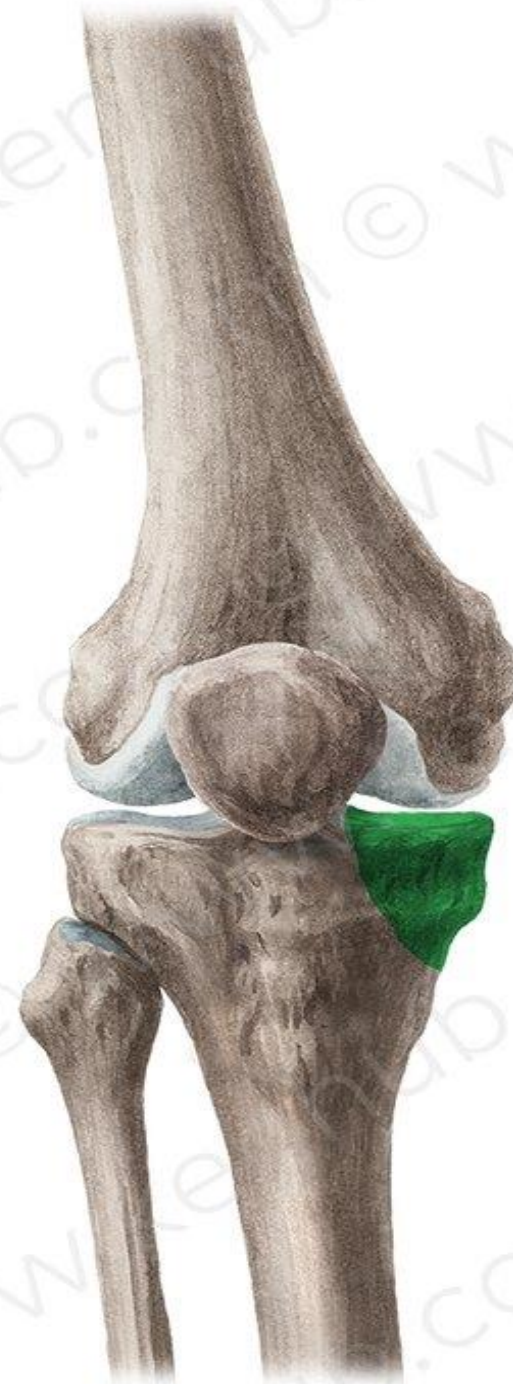

Lateral condyle



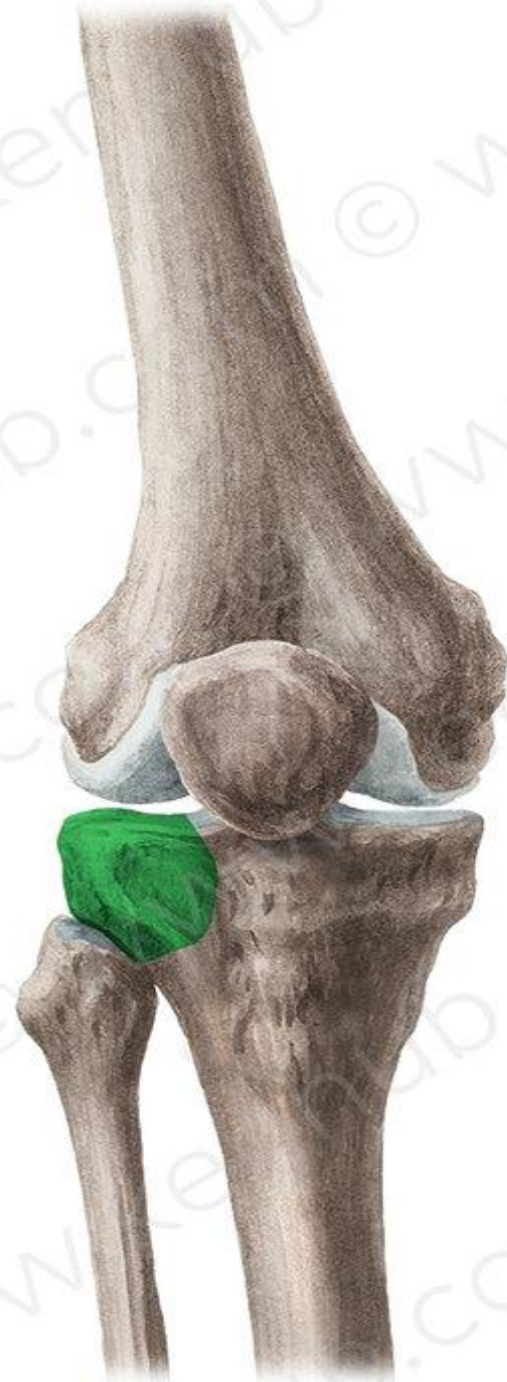

Fibula

Styloid process

Head of the
fibula

Neck

Lateral malleolus







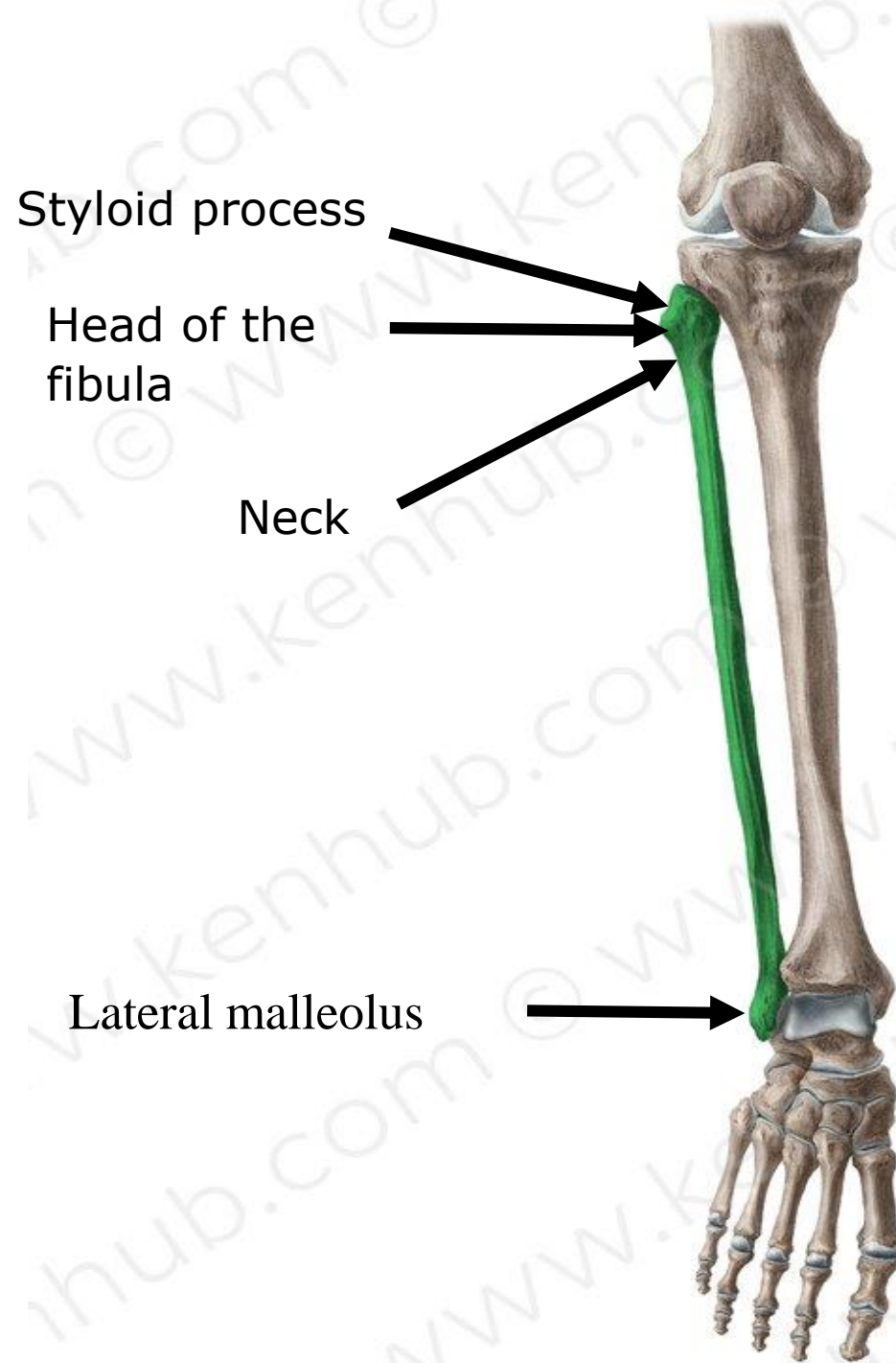

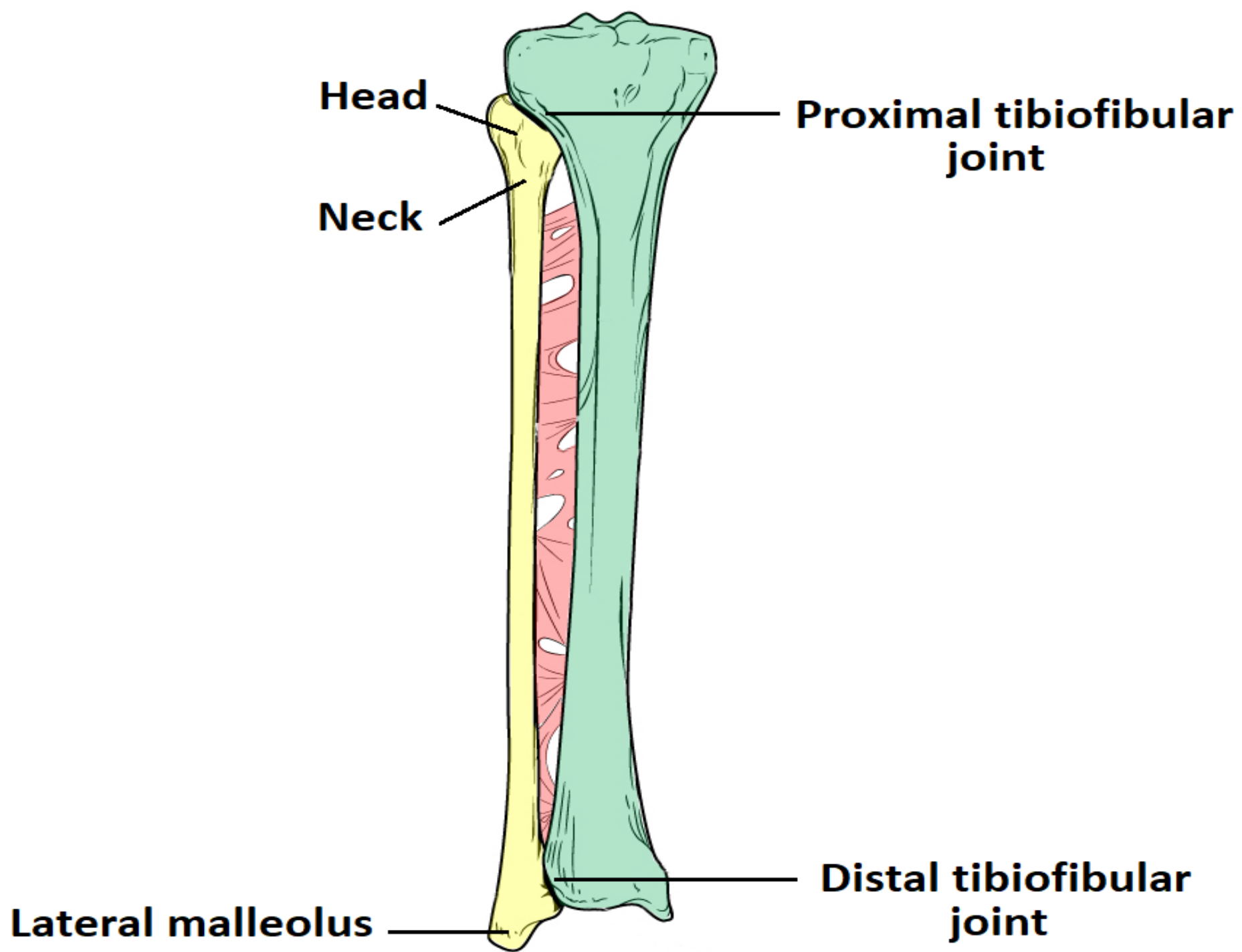

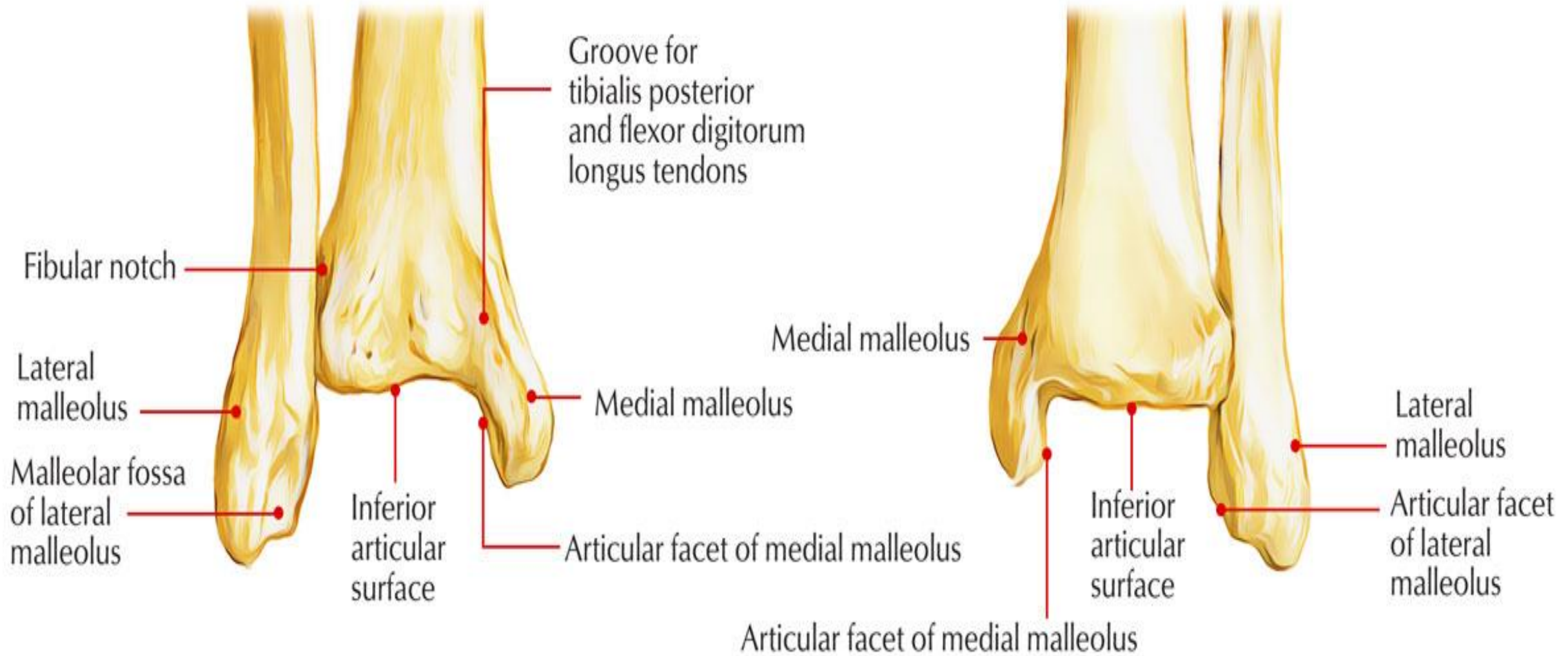

TEST YOUR KNOWLEDGE

Head of the fibula



Neck of the fibula

Lateral malleolus

FOOT

Bones of the Foot



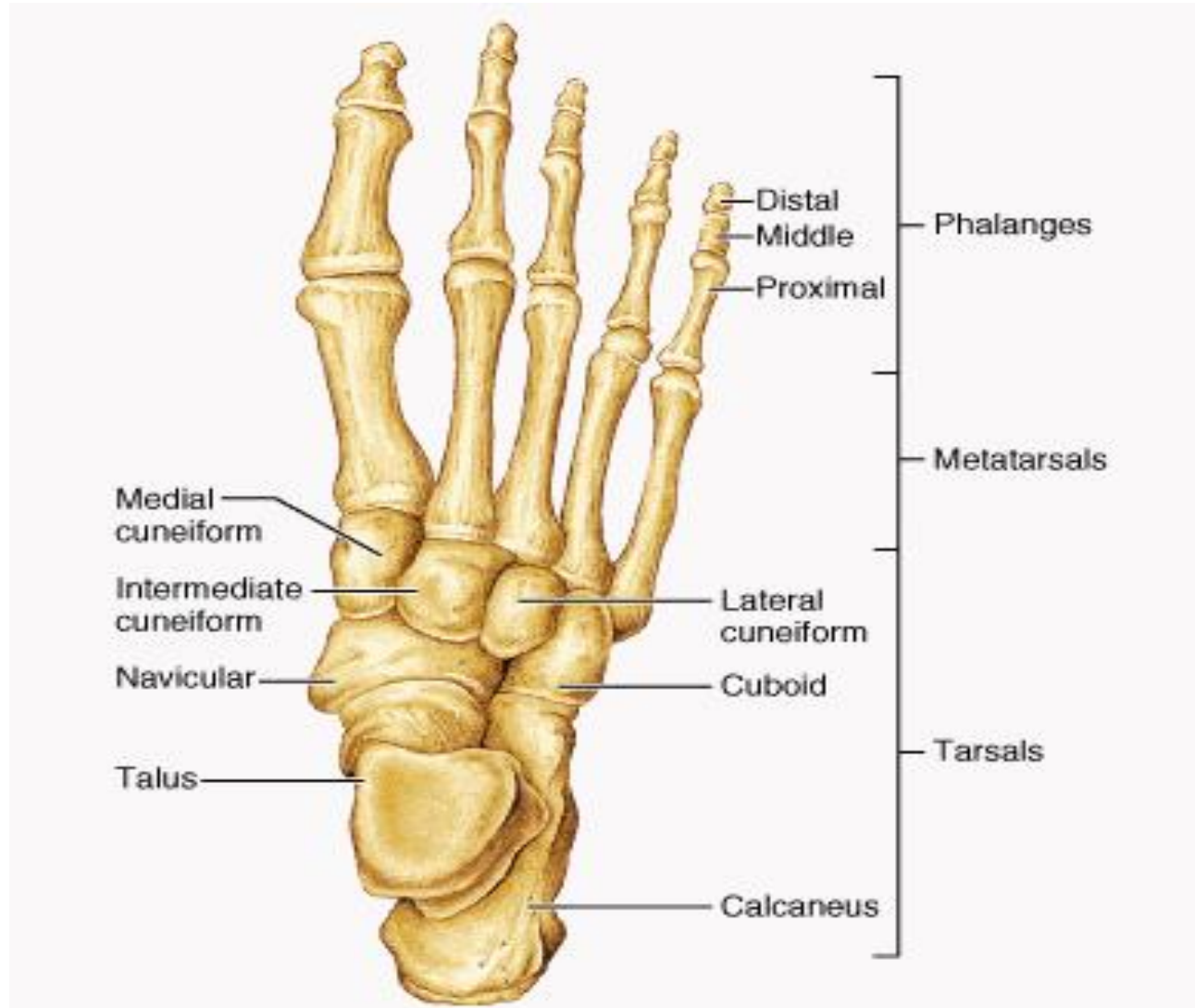

نیفہ	کباب و	۳ کیلو	کل	طارق
Navicular	Cuboid	Cuneiform	Calcaneus	Talus



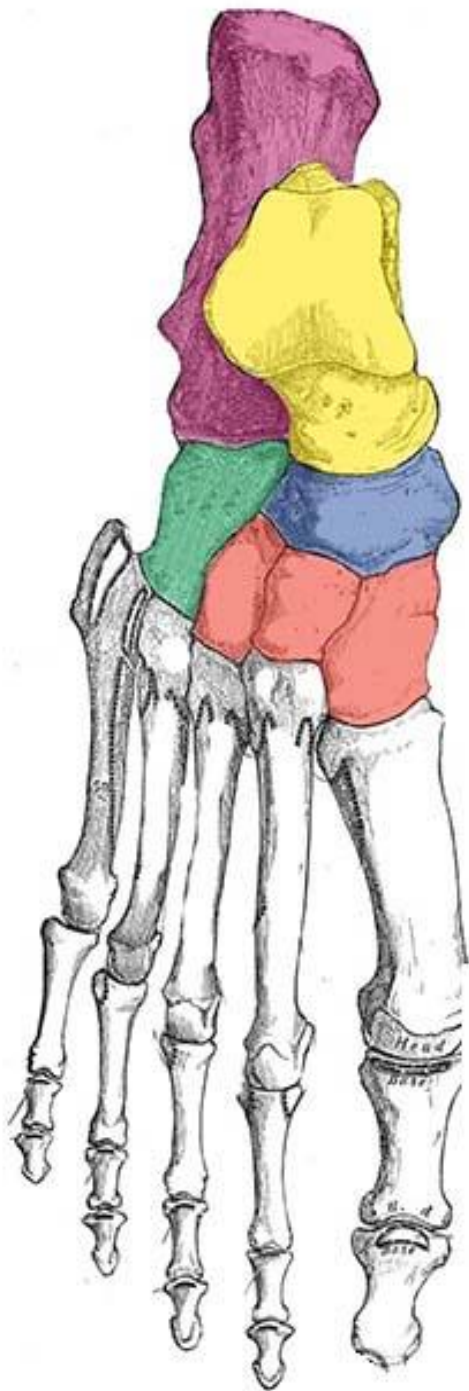

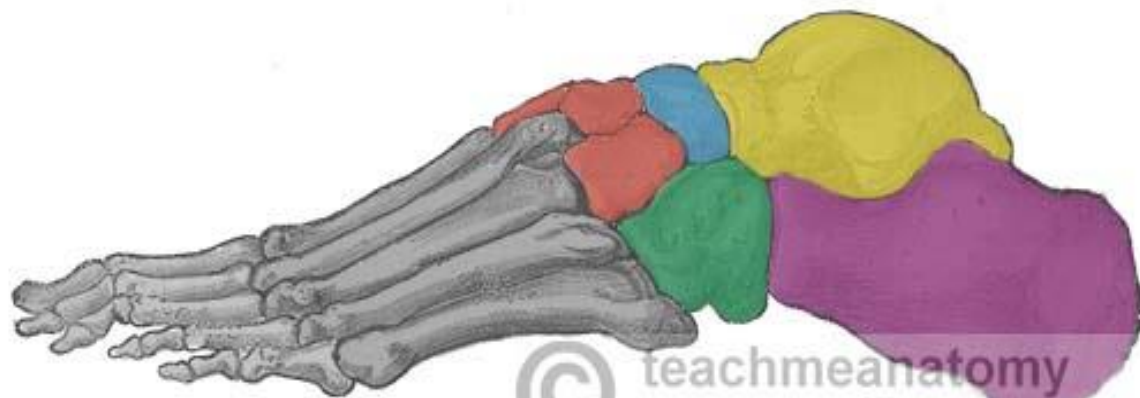

teachmeanatomy

The #1 Applied Human Anatomy Site on the Web.

TEST YOUR KNOWLEDGE

Talus



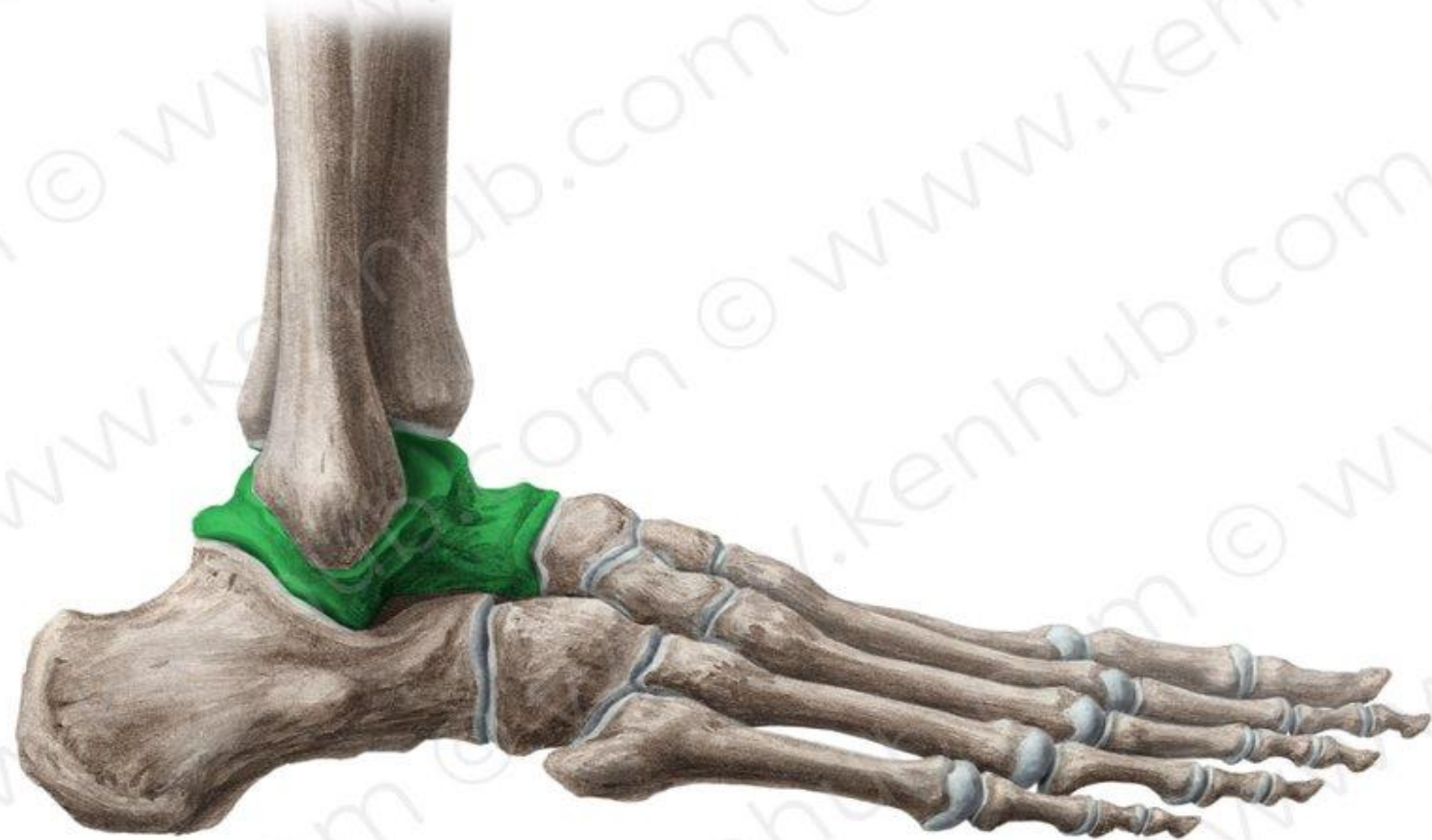

Phalanges



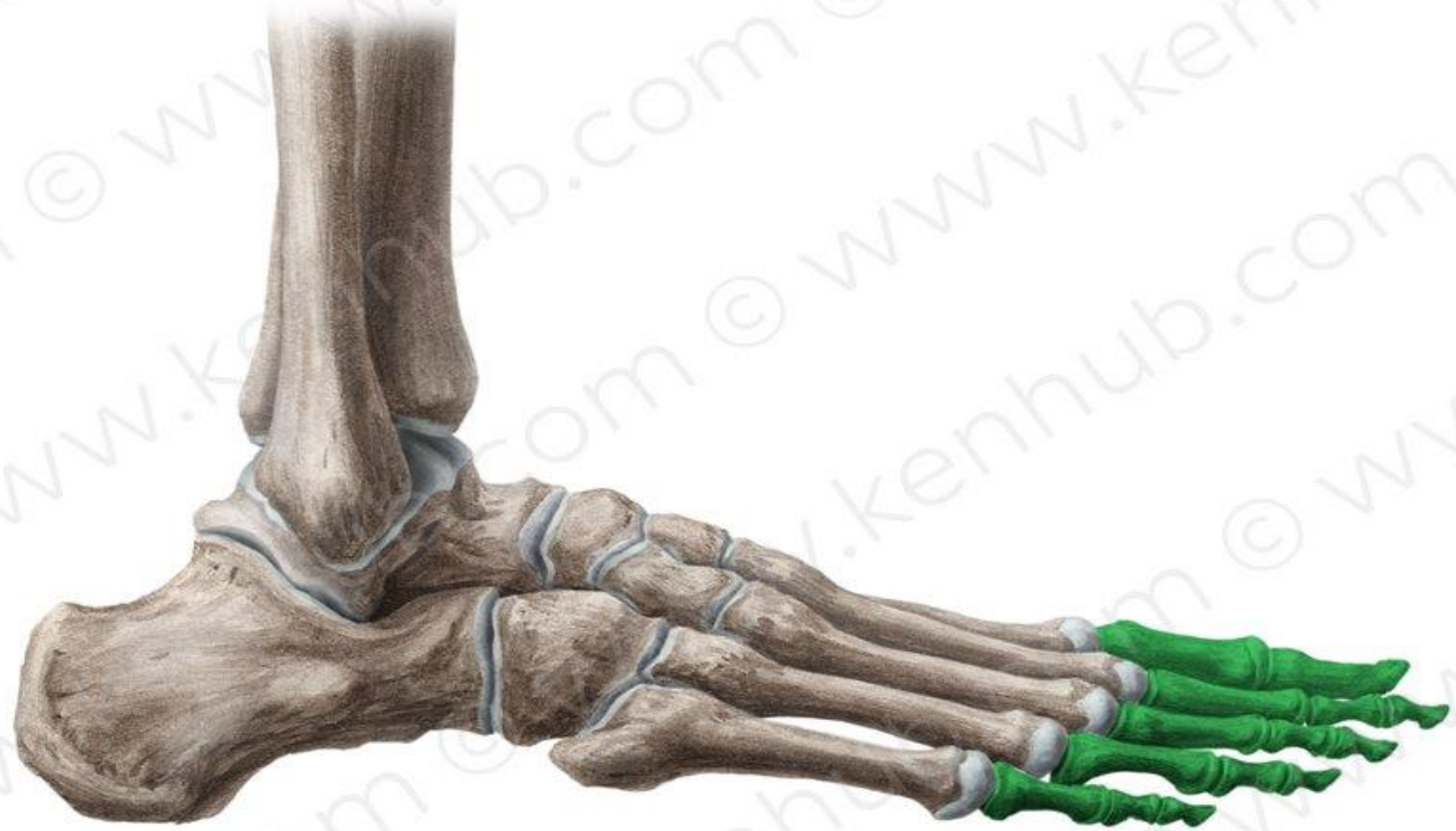

Proximal Phalanges



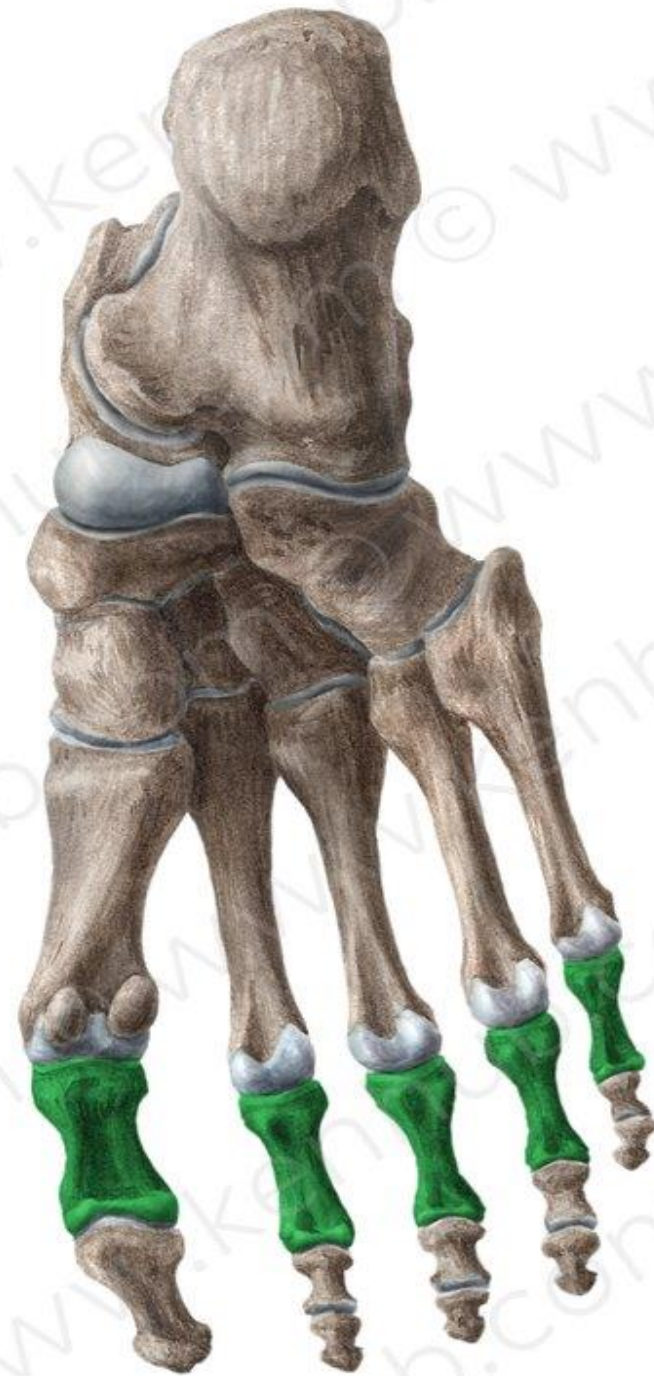

Metatarsal bone



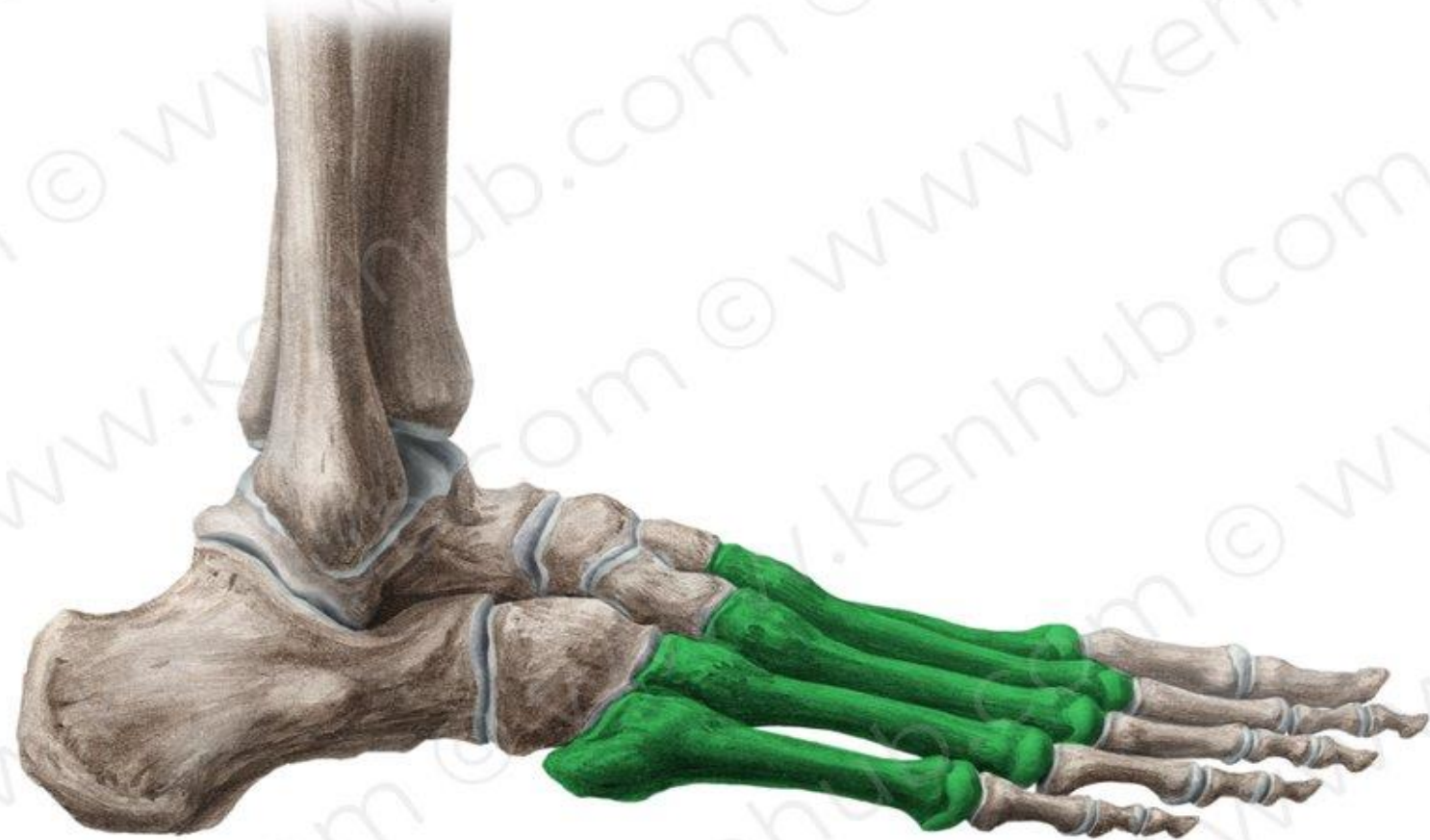

Navicular



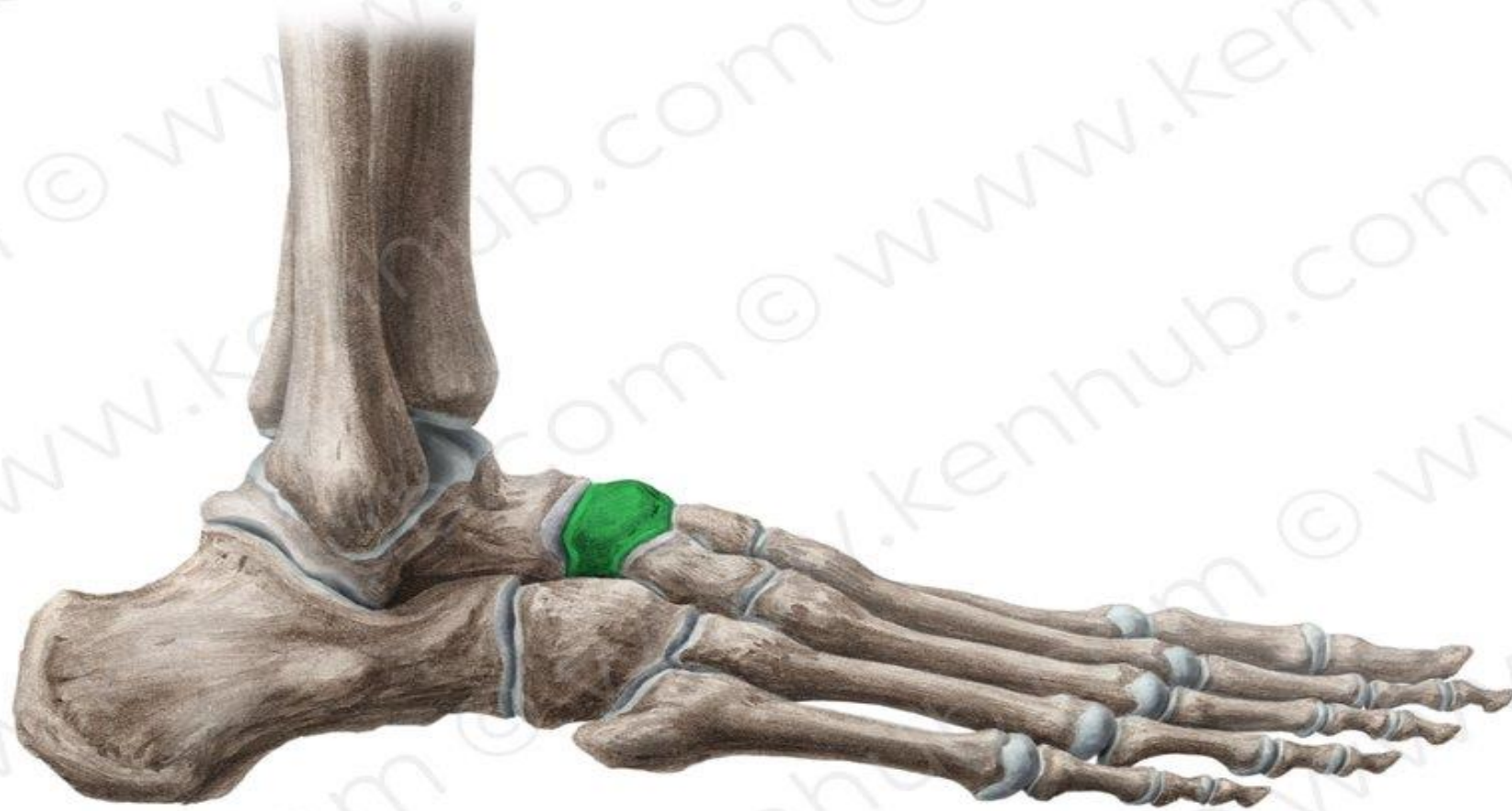

Lateral Cuneiform



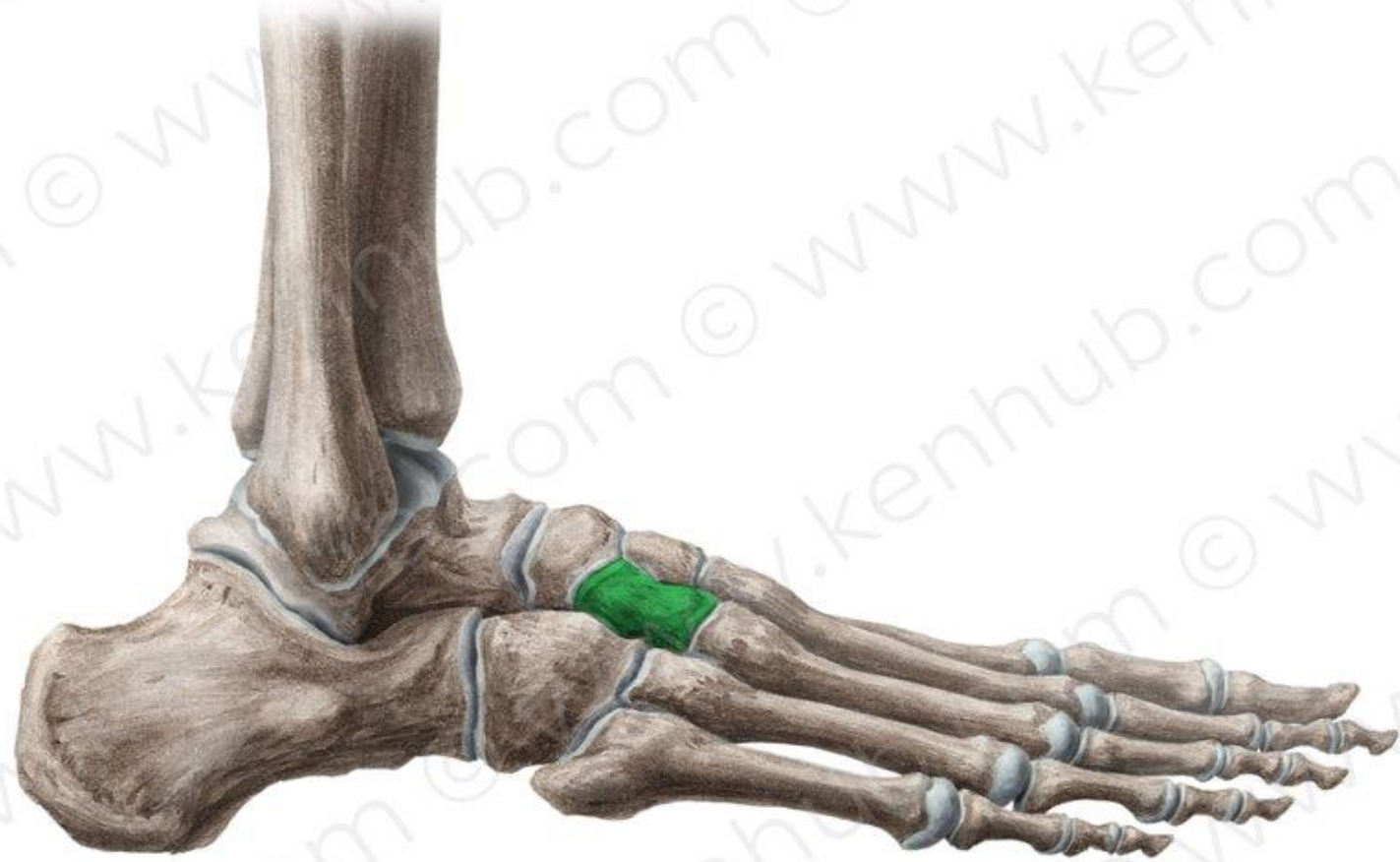

Medial Cuneiform



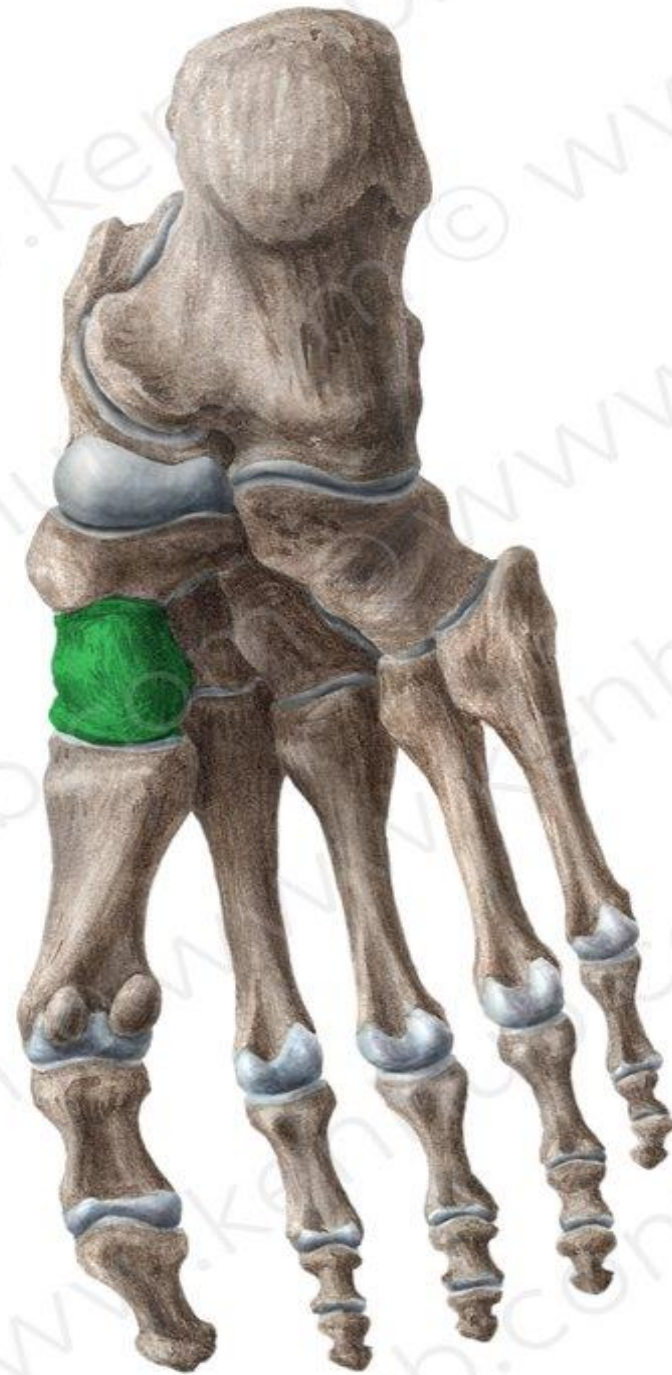

Cuboid

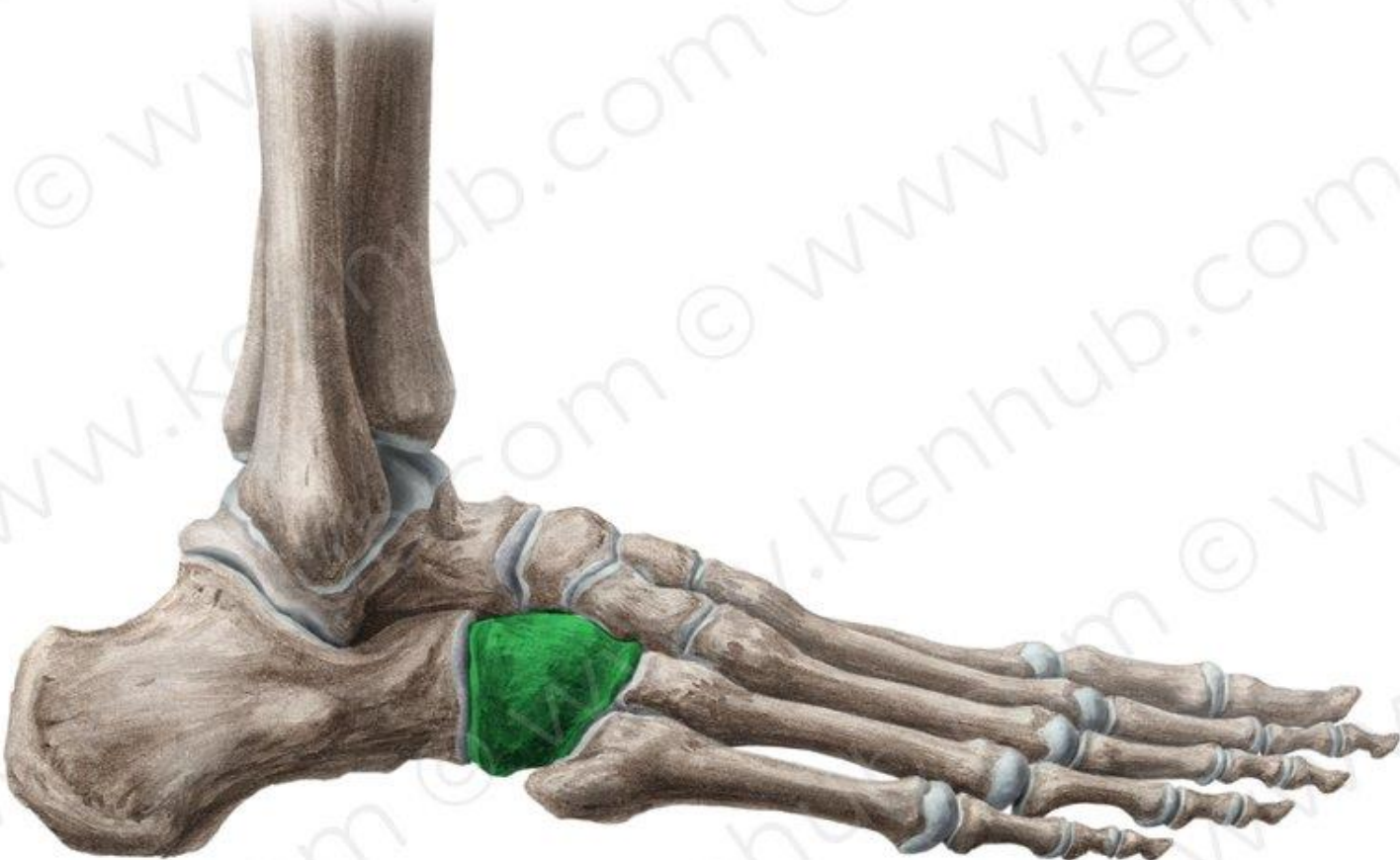

Calcaneus



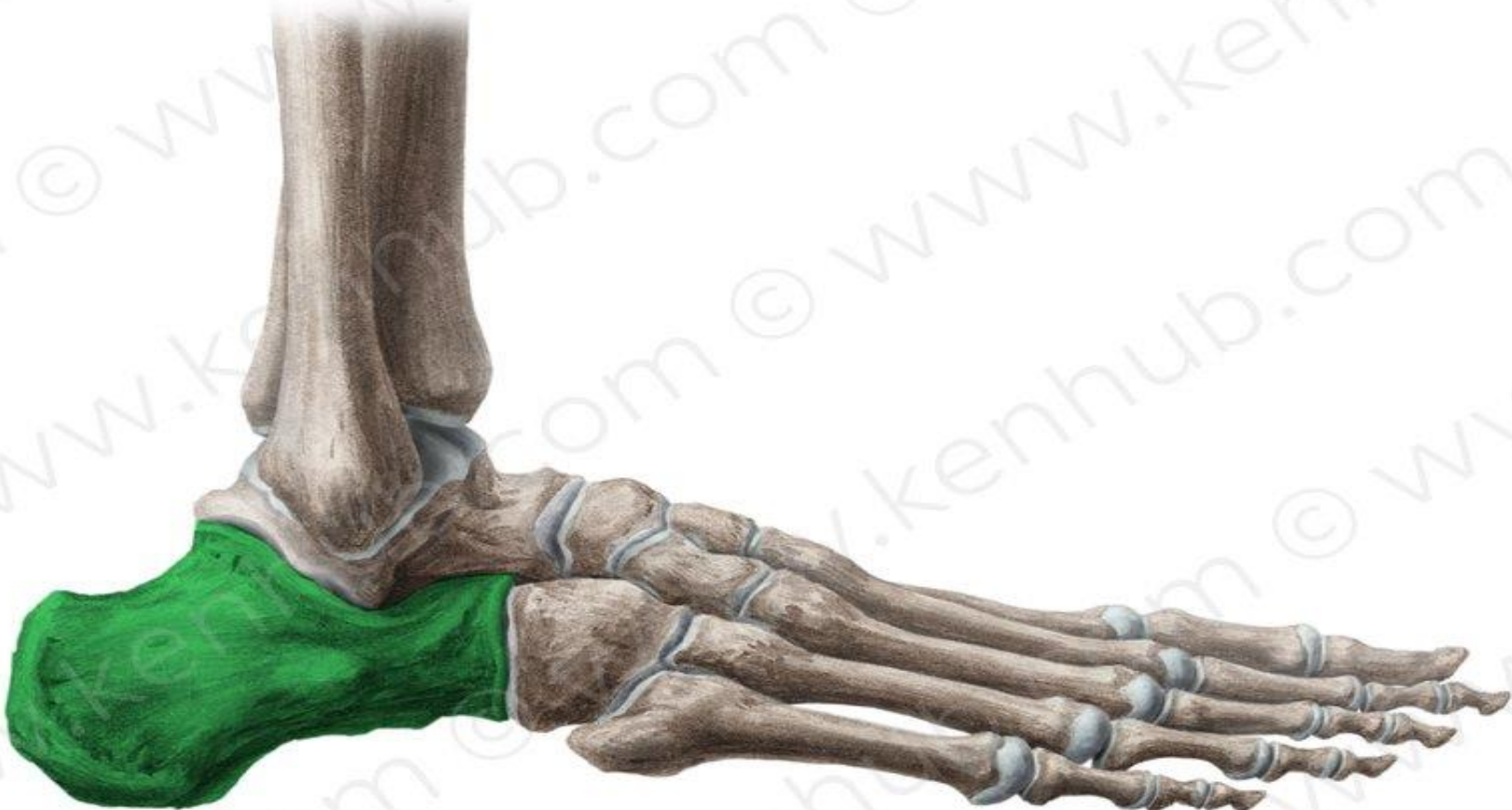

Revision







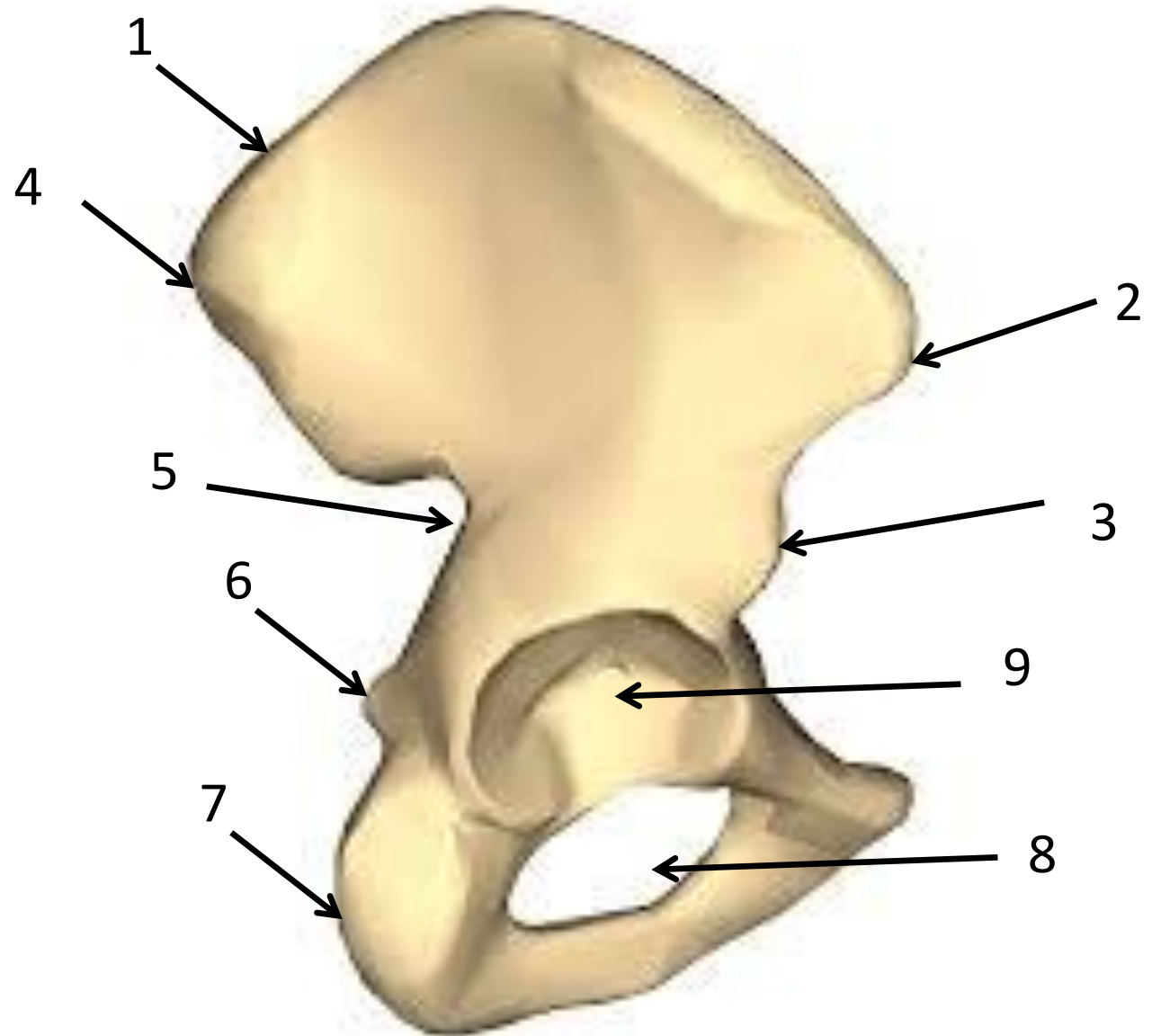

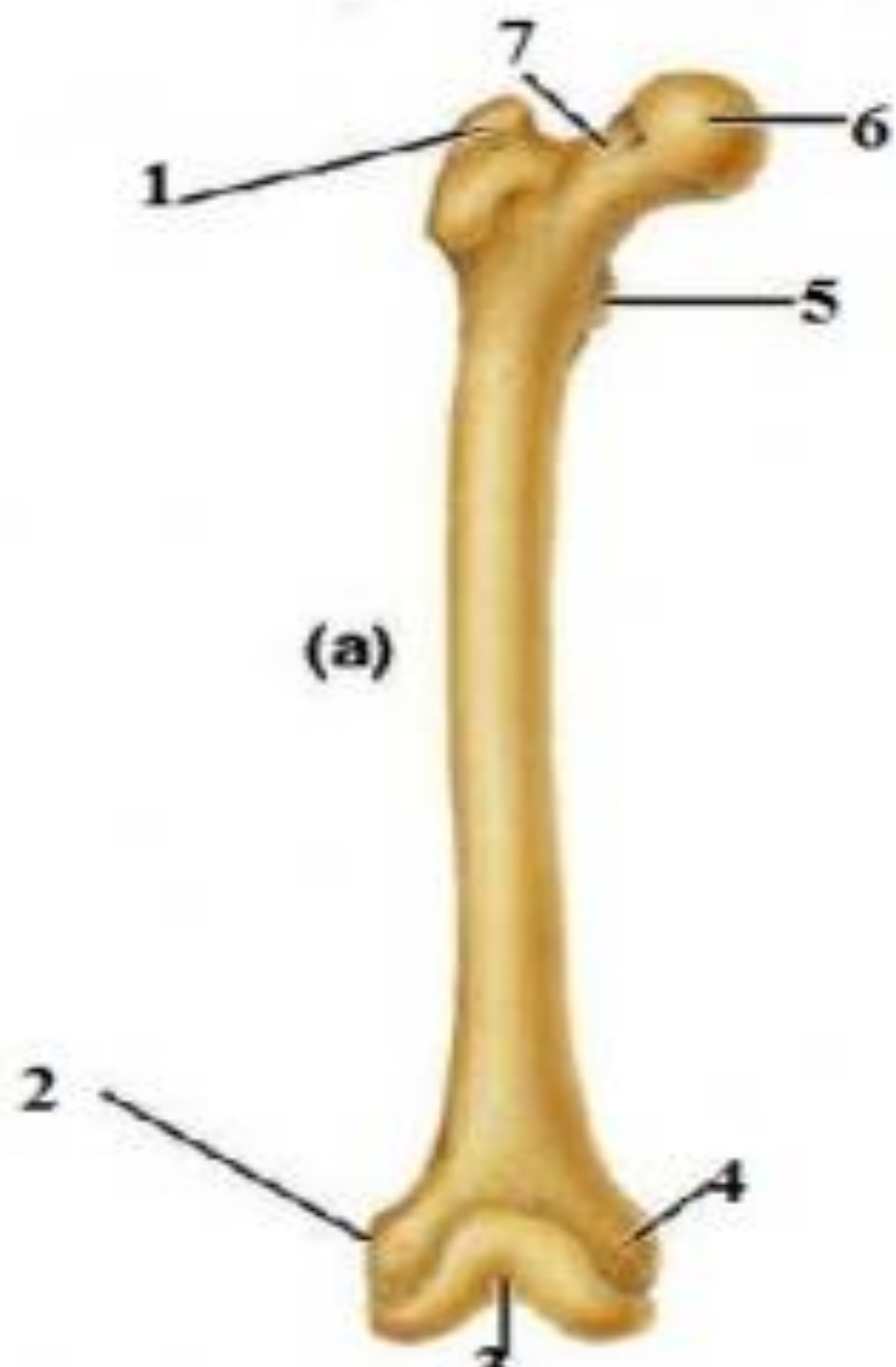

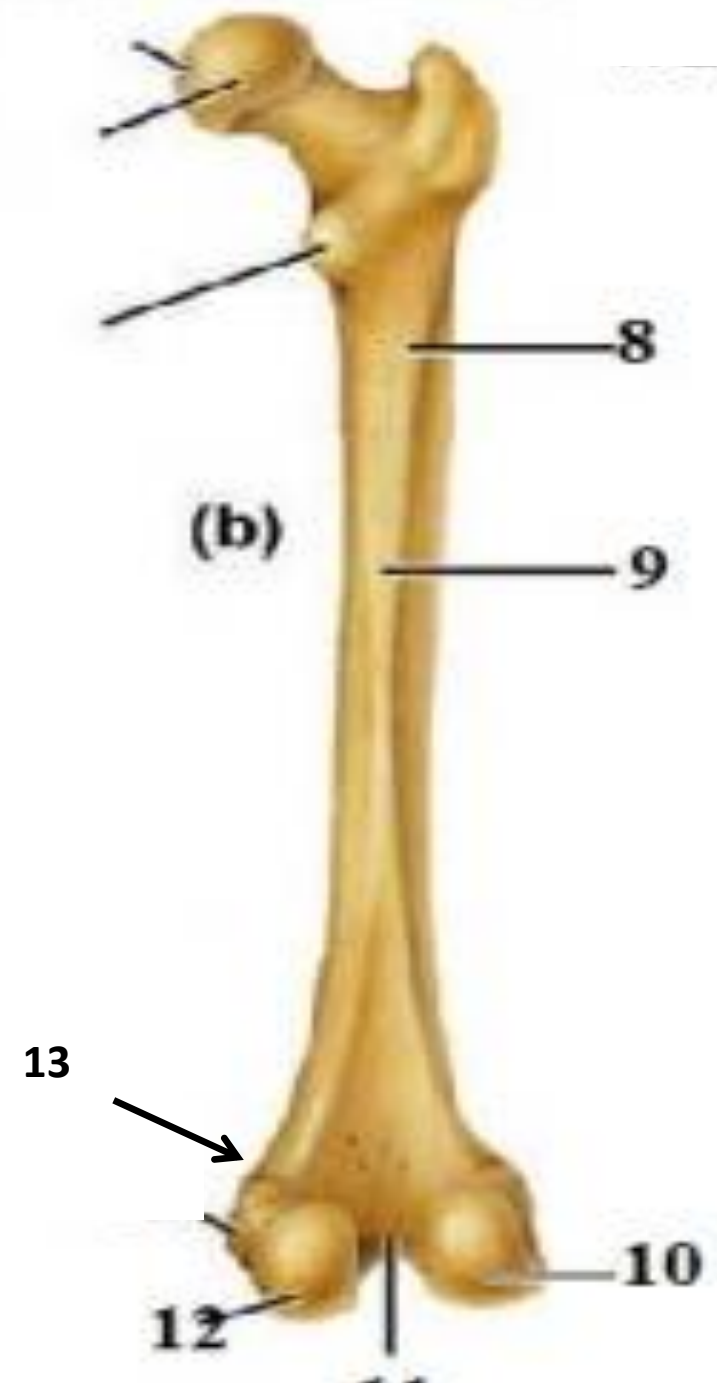

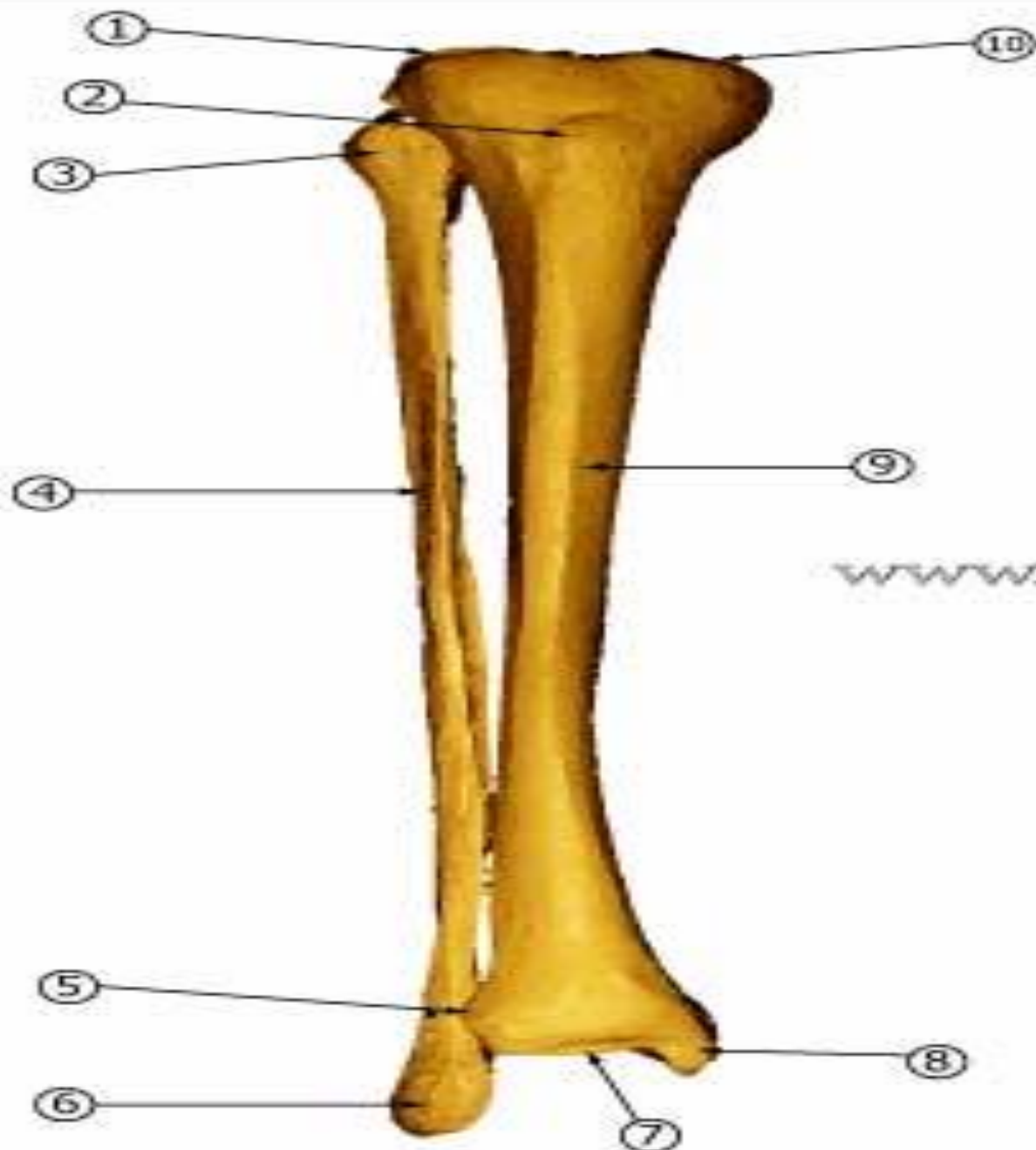

www.eORIF.com



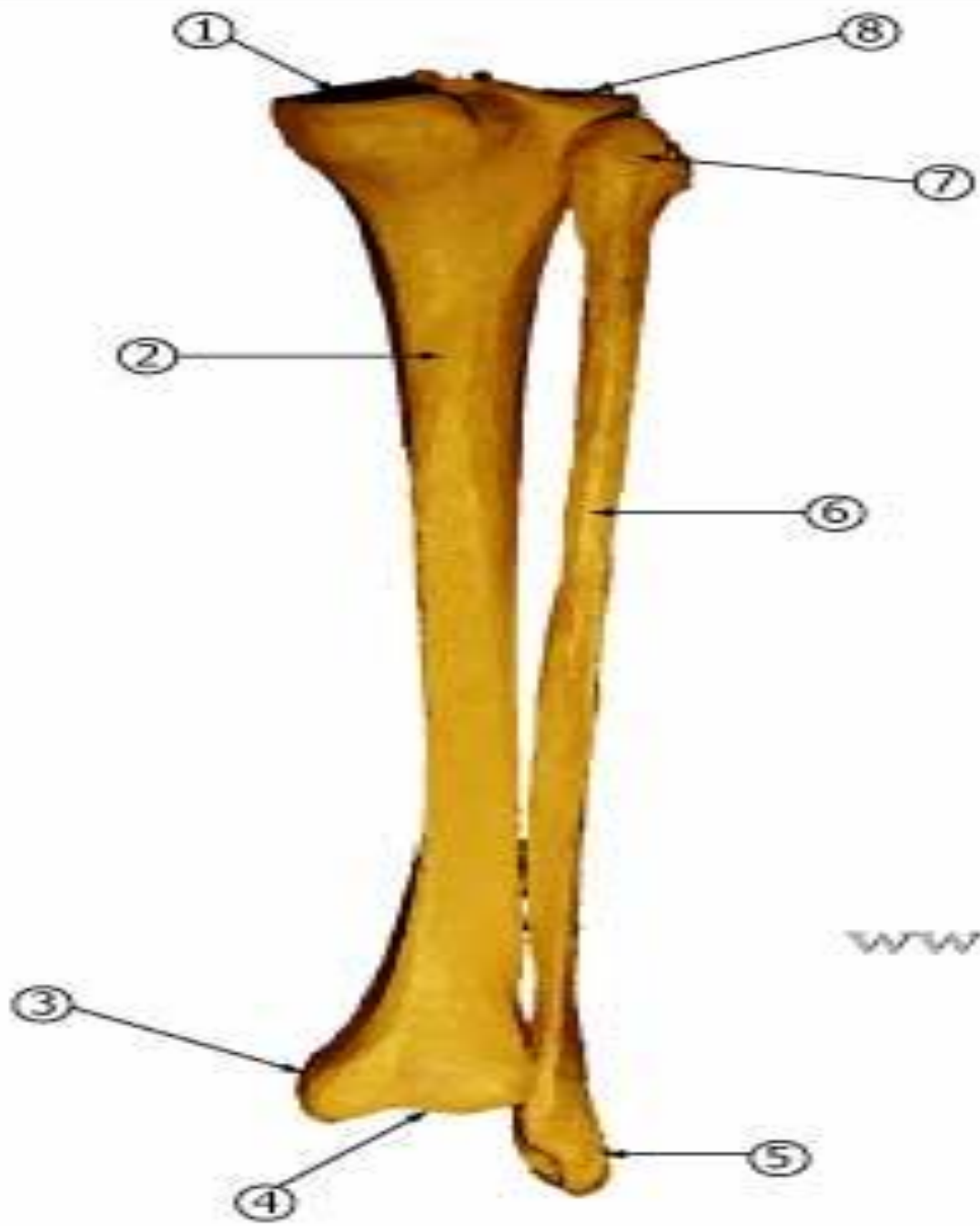

www.eORIF.com

THANK YOU