LEG ANATOMY

Lab 4



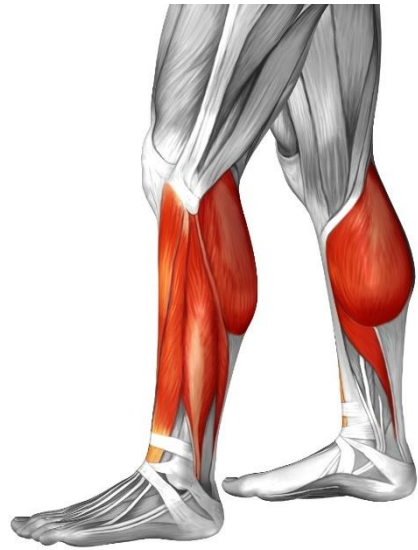

Dr. Maha ELBeltagy
Associate professor of Anatomy and Histology
The University of Jordan



Muscles of Anterior Compartment



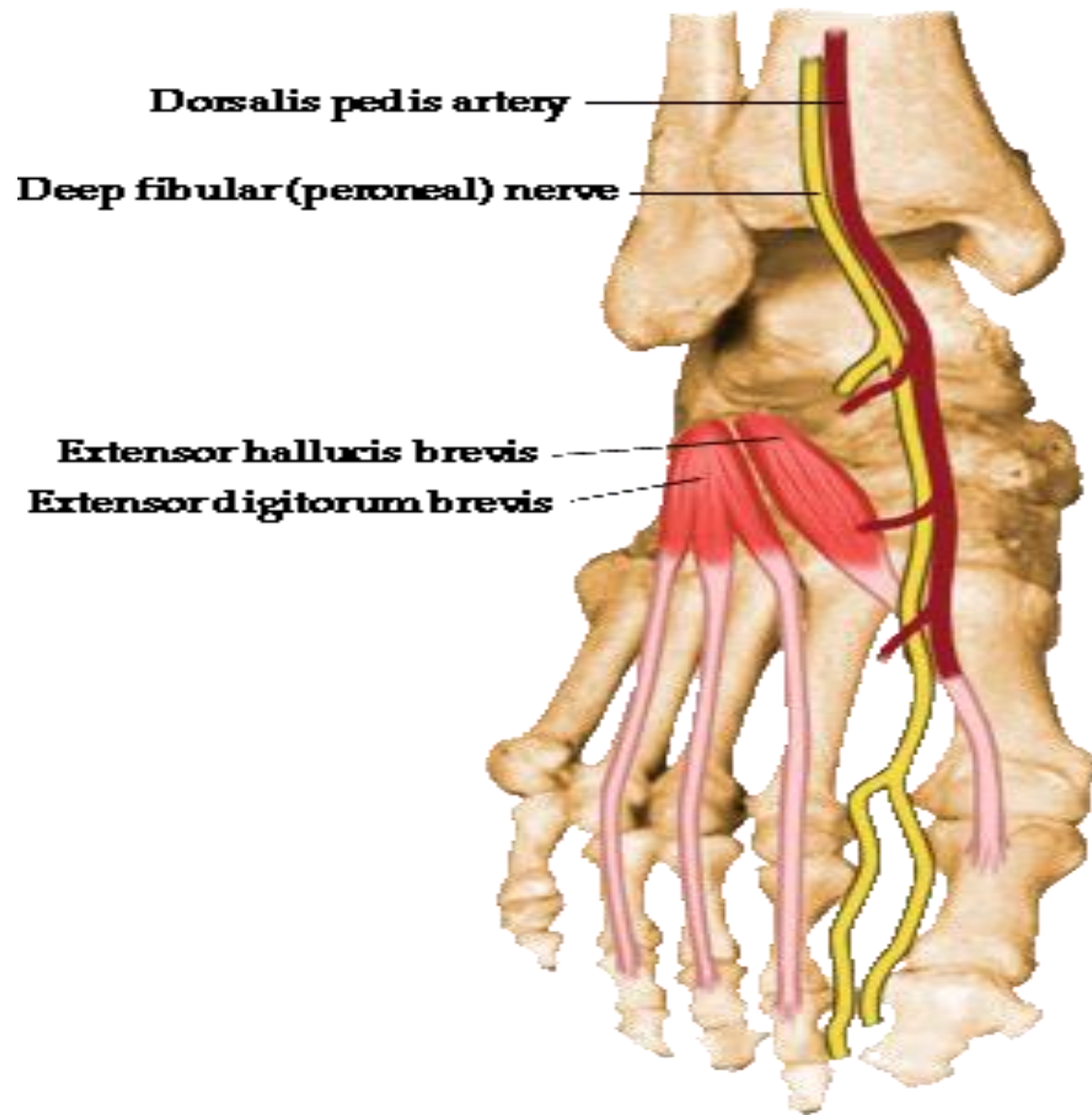

Dorsalis pedis artery

Deep fibular (peroneal) nerve

Extensor hallucis brevis

Extensor digitorum brevis

Muscles of Anterior Compartment

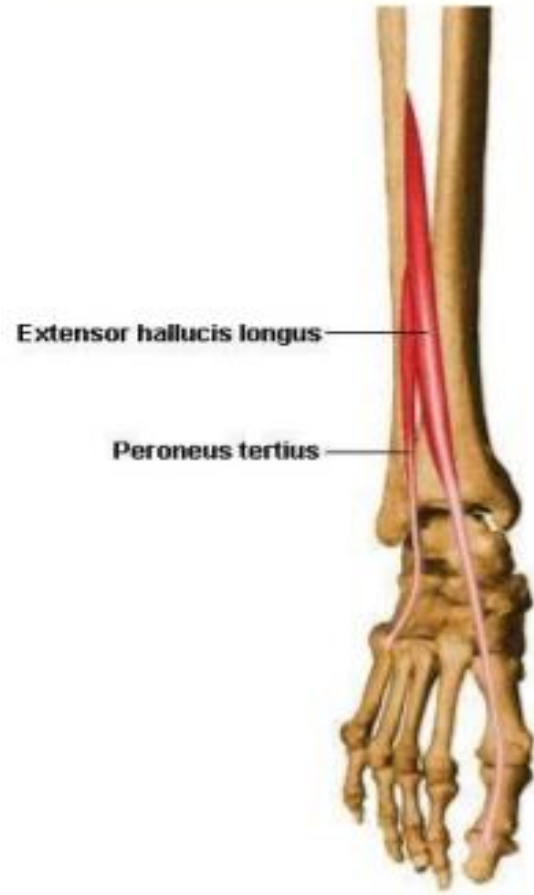

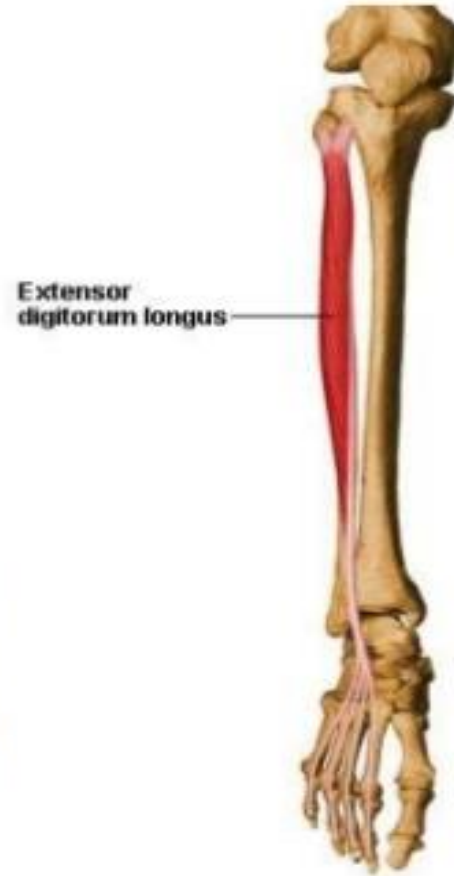

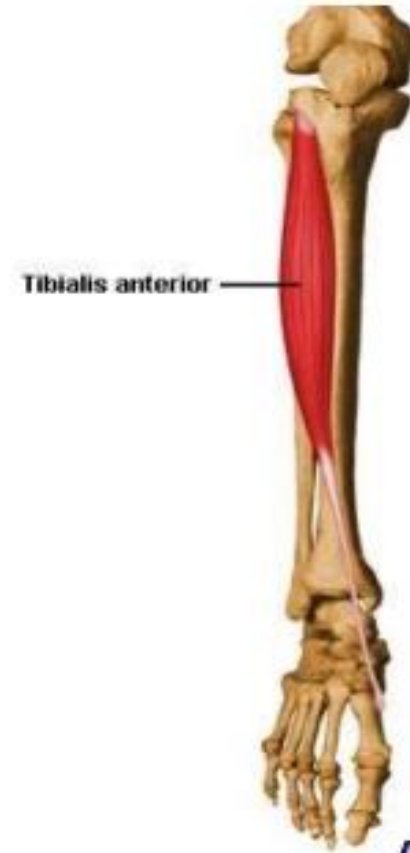

Dr M Eladi

Muscles of Anterior Compartment



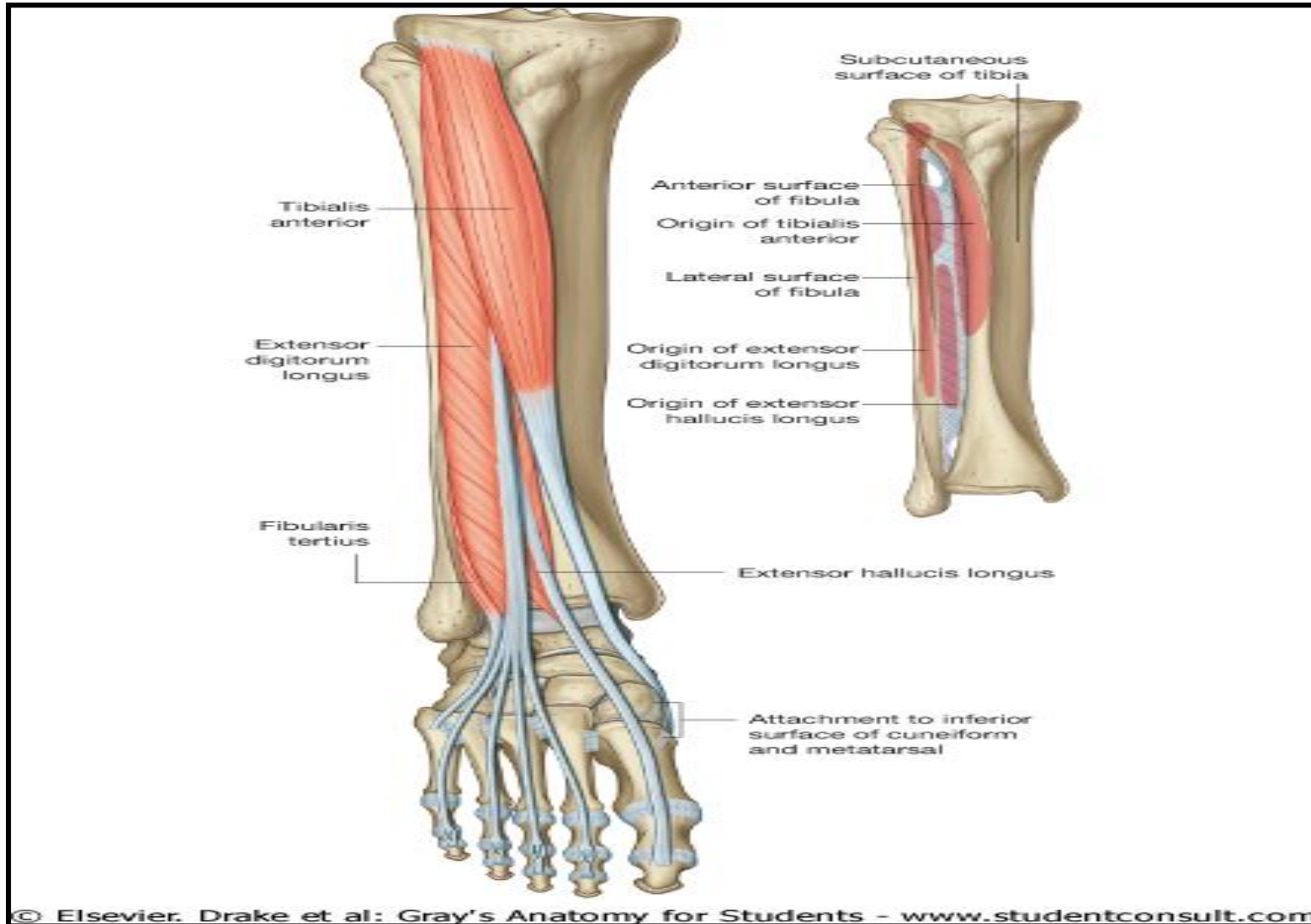

Lateral Compartment



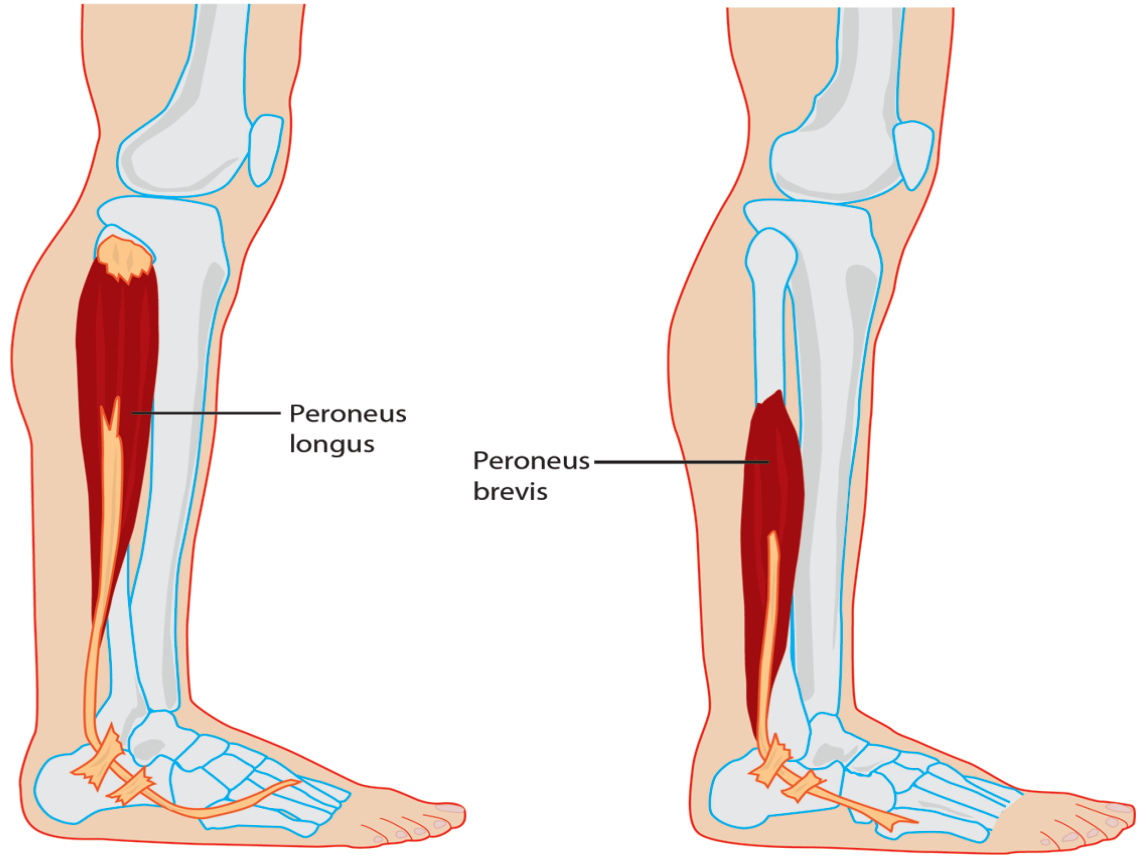

Posterior Compartment

Superficial group



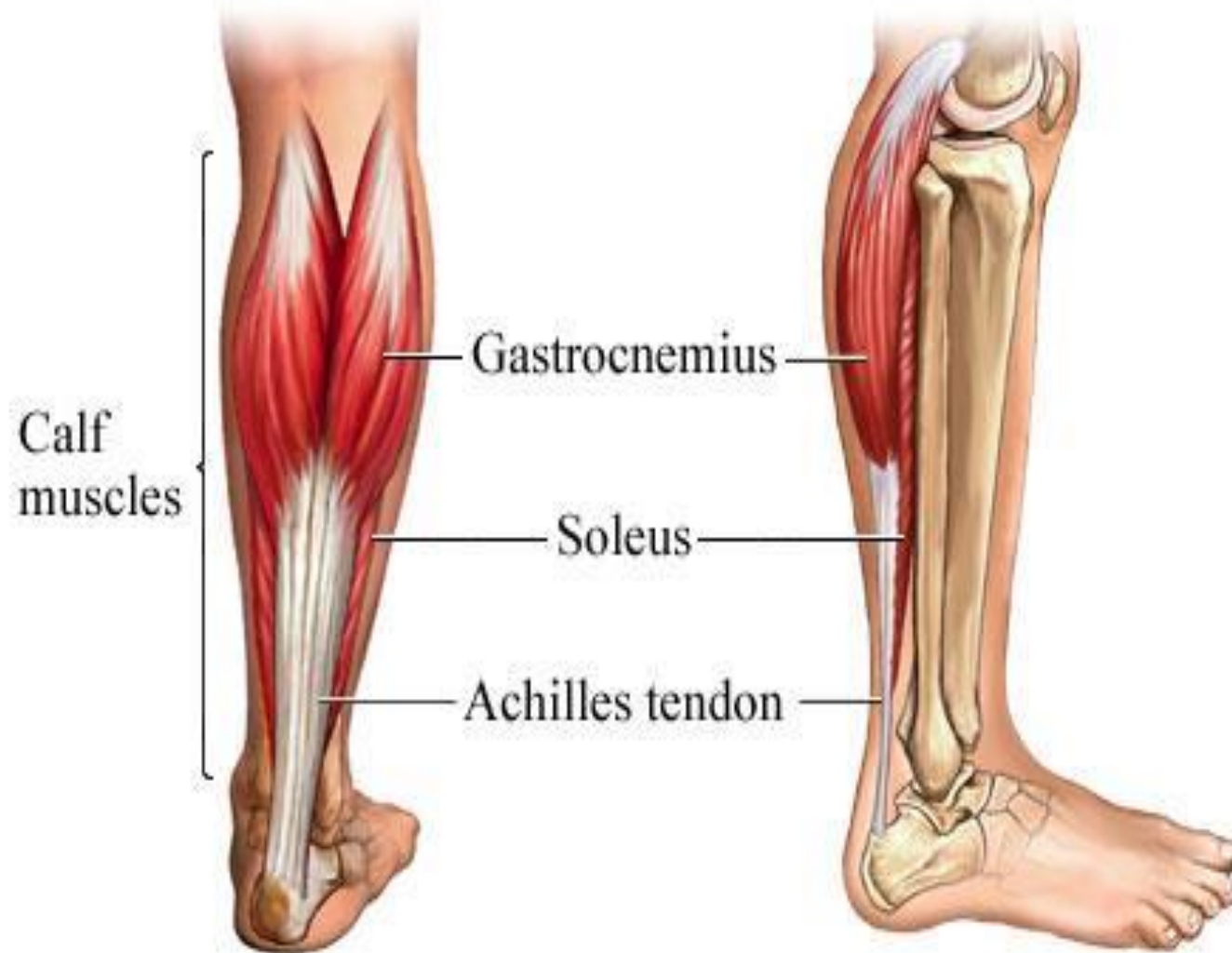

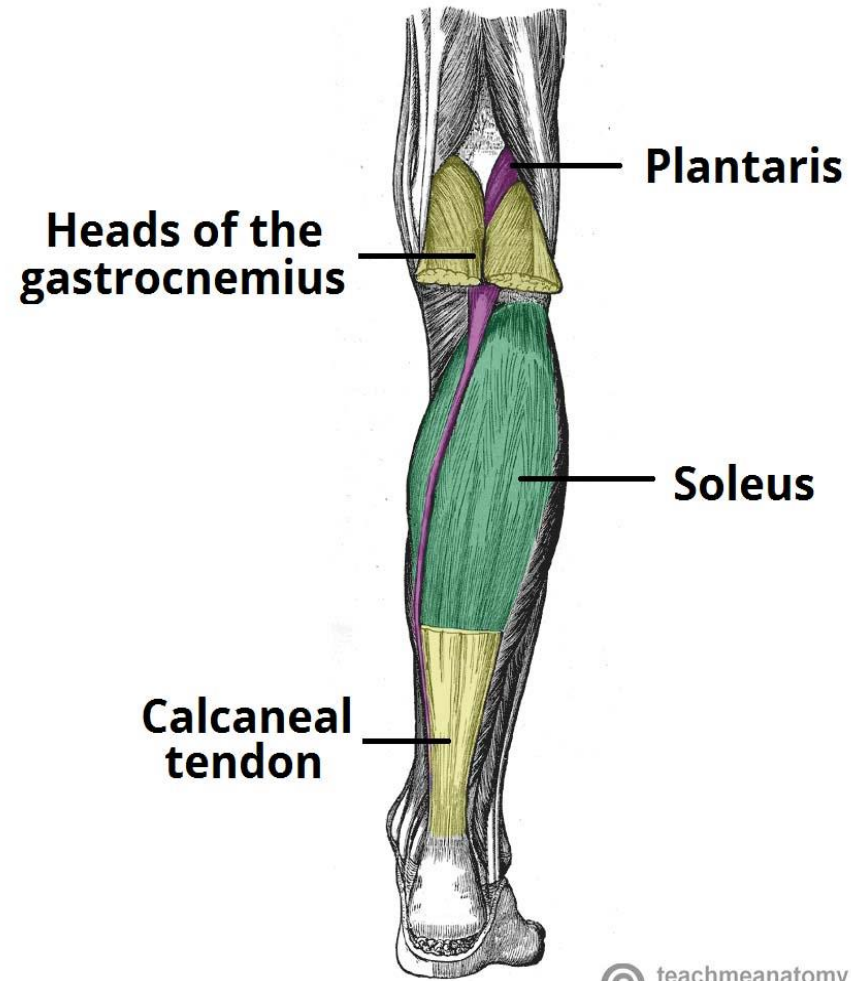

Deep Group

Popliteus



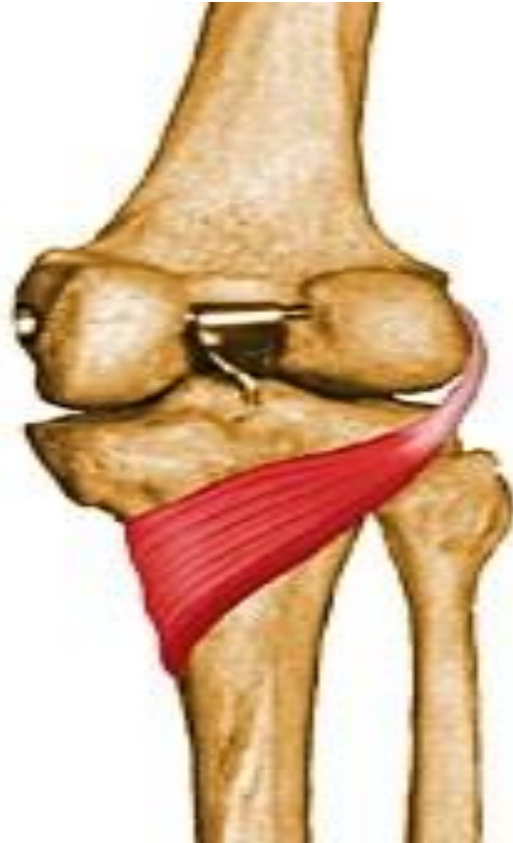

Deep group



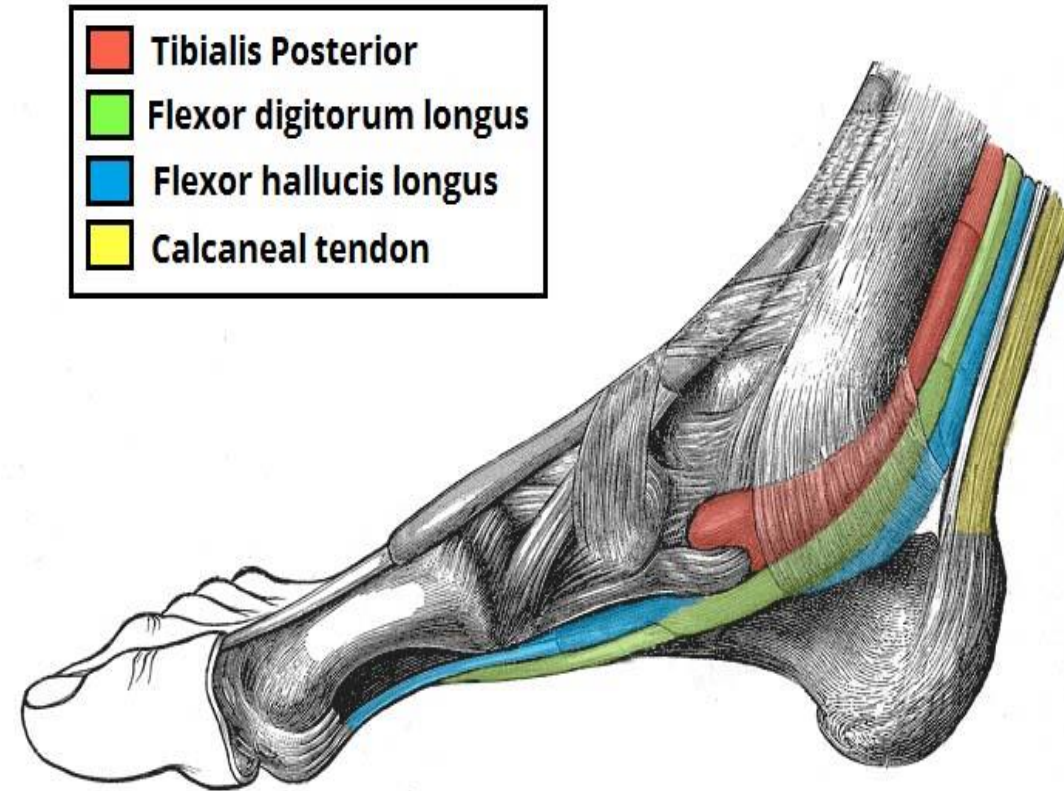

Deep Group

