


Anatomy,lec 2....pharynx and palate



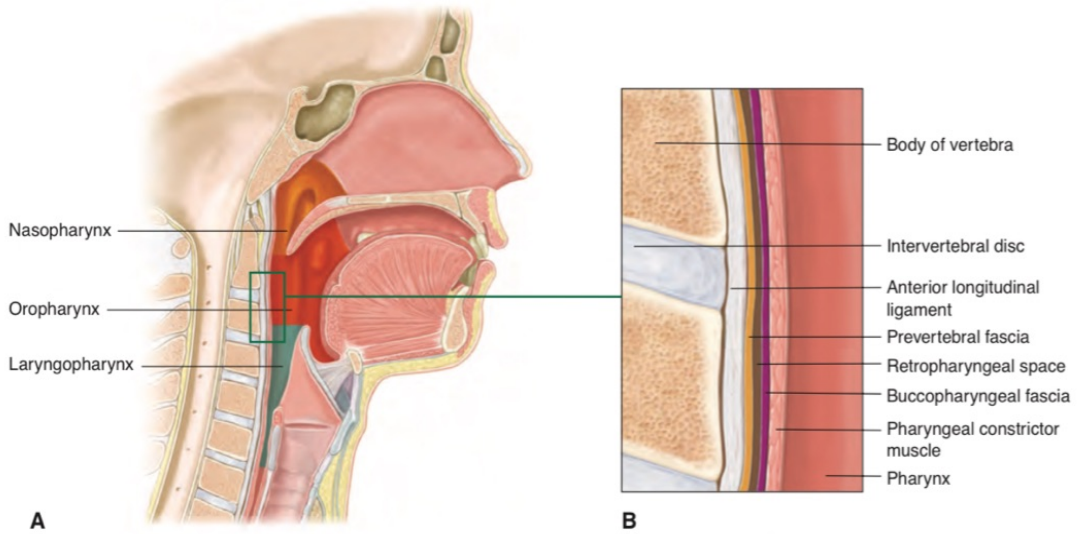

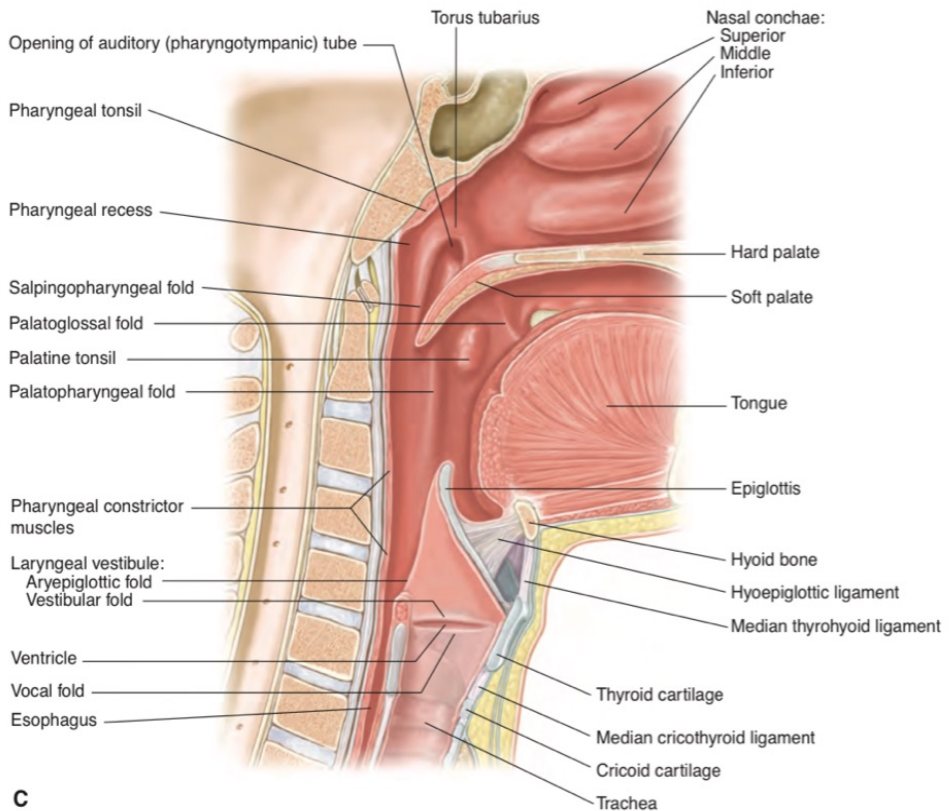

Figure 1.12A-C. A,B. Parts of the Pharynx, Sagittal Section. C. Features of the Pharynx, Sagittal Section.

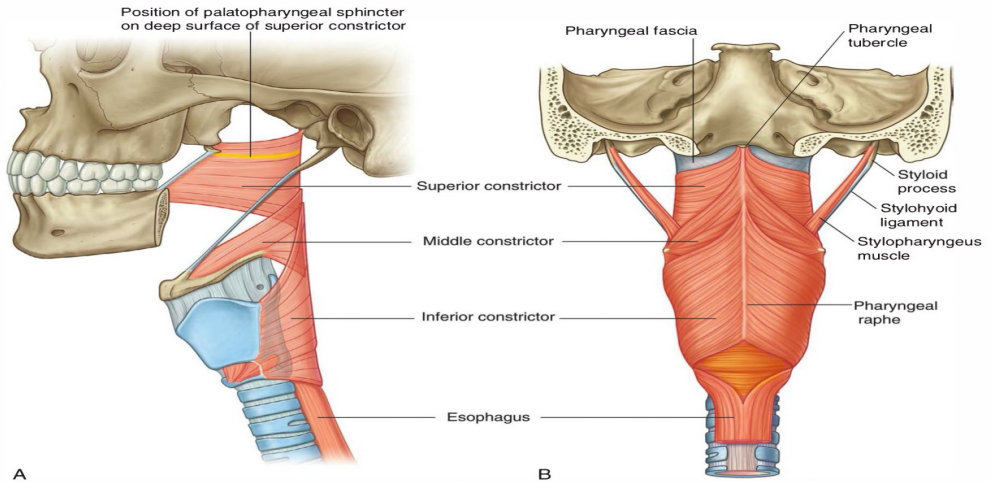

Fig. 8.198 Constrictor muscles of the pharynx. **A.** Lateral view. **B.** Posterior view.

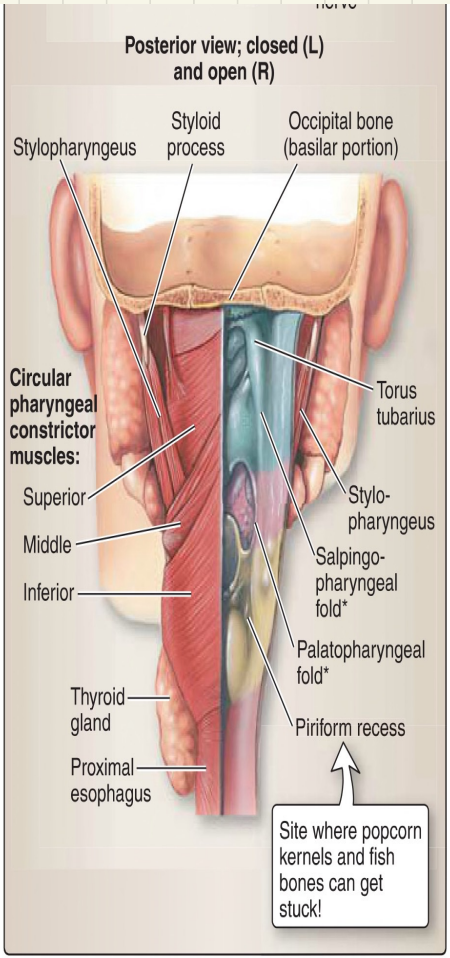

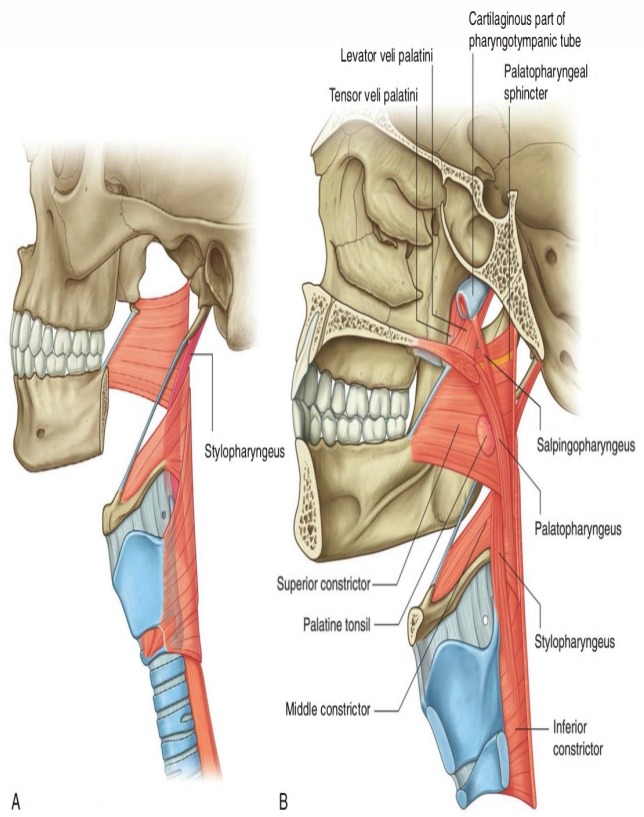

Fig. 8.199 Longitudinal muscles of the pharynx. **A.** Stylopharyngeus muscle. **B.** Medial view.

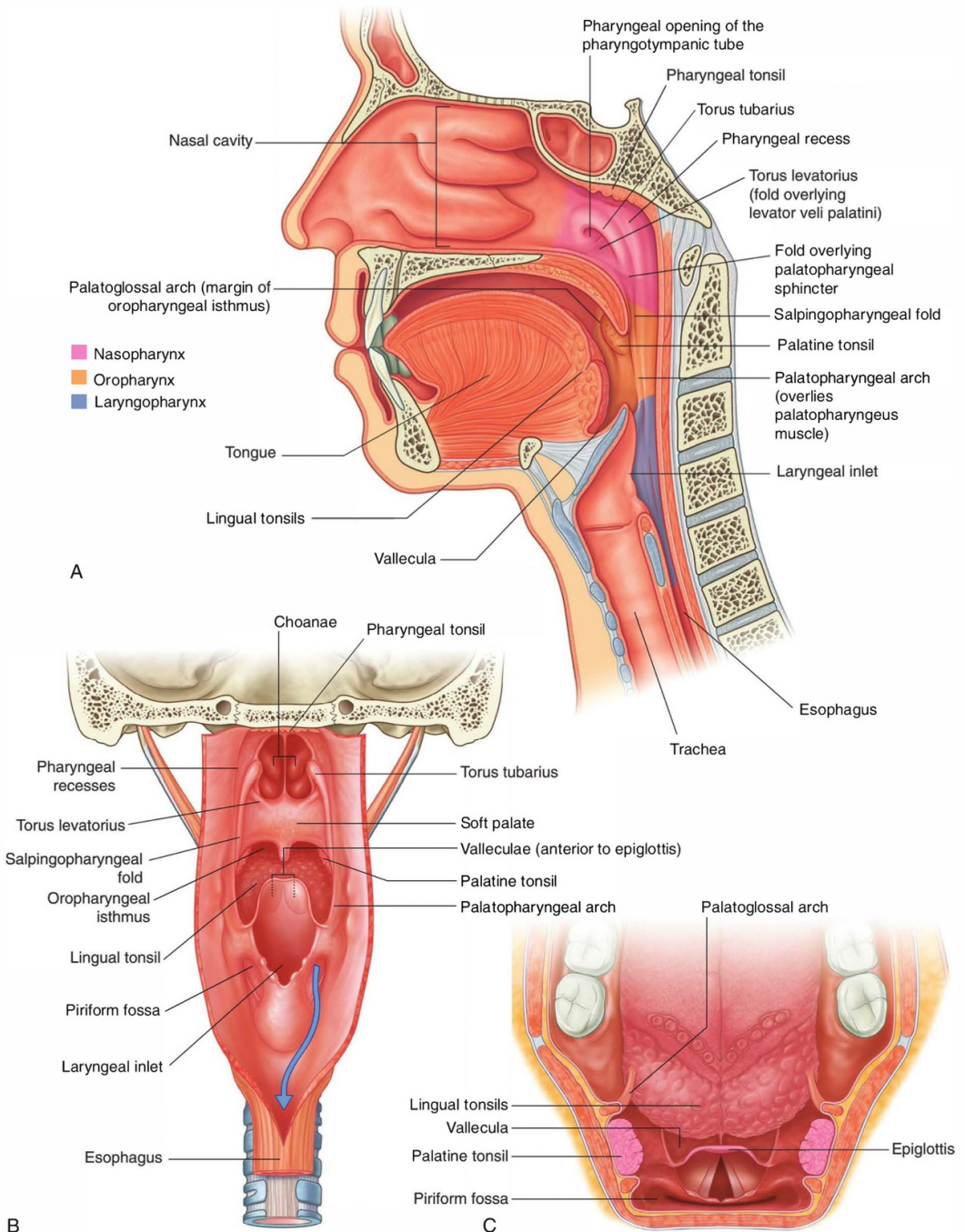

Fig. 8.201 Mucosal features of the pharynx. **A.** Lateral view. **B.** Posterior view with the pharyngeal wall opened. **C.** Superior view.

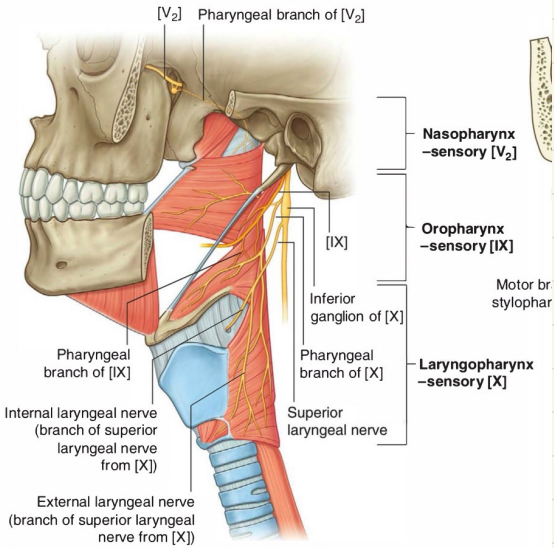

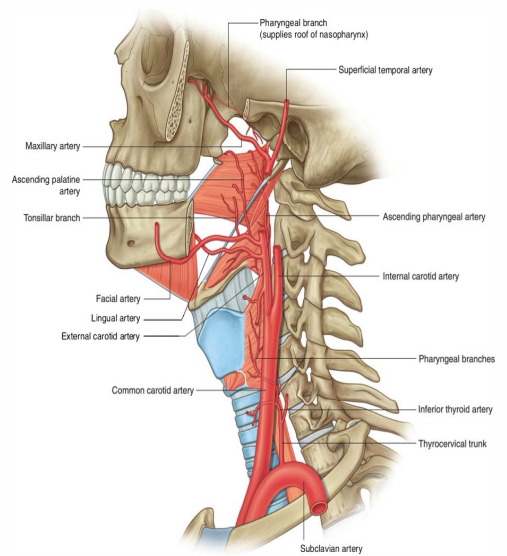

Fig. 8.202 Arterial supply of the pharynx.

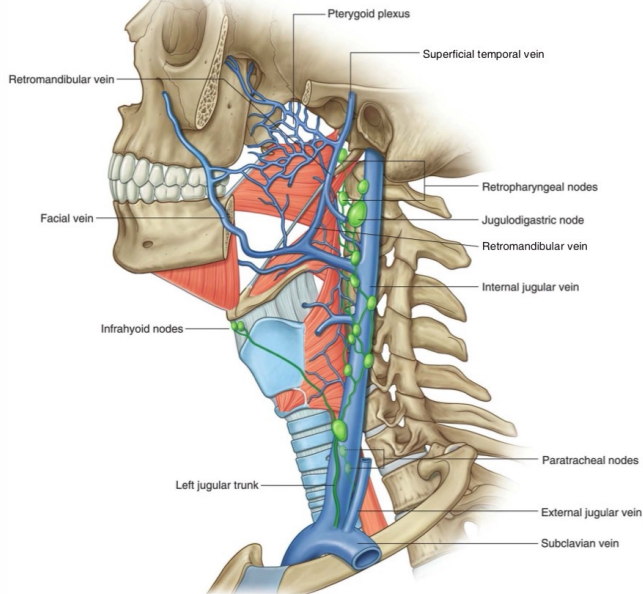

Fig. 8.203 Venous and lymphatic drainage of the pharynx.

A

B

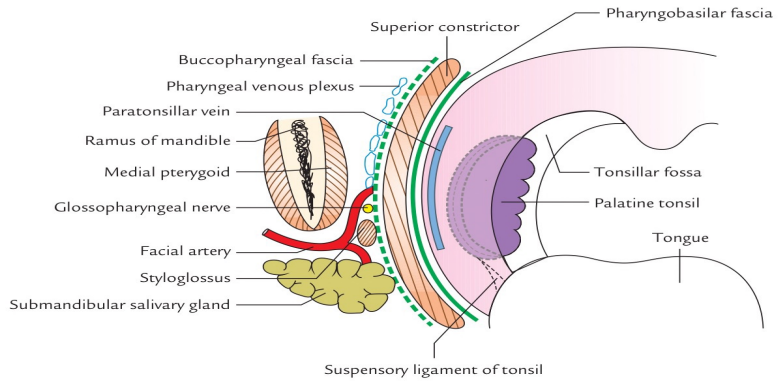

Fig. 14.16 Horizontal section through right palatine tonsil showing structures deep to its lateral surface.

the posterior surface of the epiglottis by gravity and palatopharyngeal arch (Fig. 14.15).

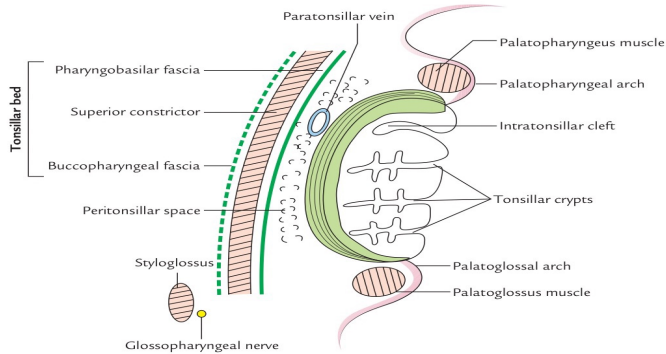

Fig. 14.15 Horizontal section through tonsillar fossa showing medial and lateral surfaces of the tonsil and tonsillar bed.

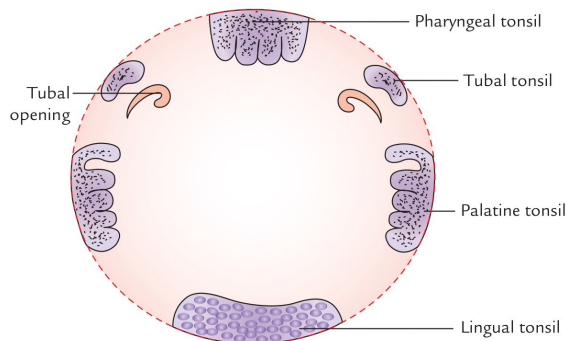

Fig. 14.8 Waldeyer's ring (an interrupted 'circle of tonsils' at the upper end of the respiratory and alimentary tracts).



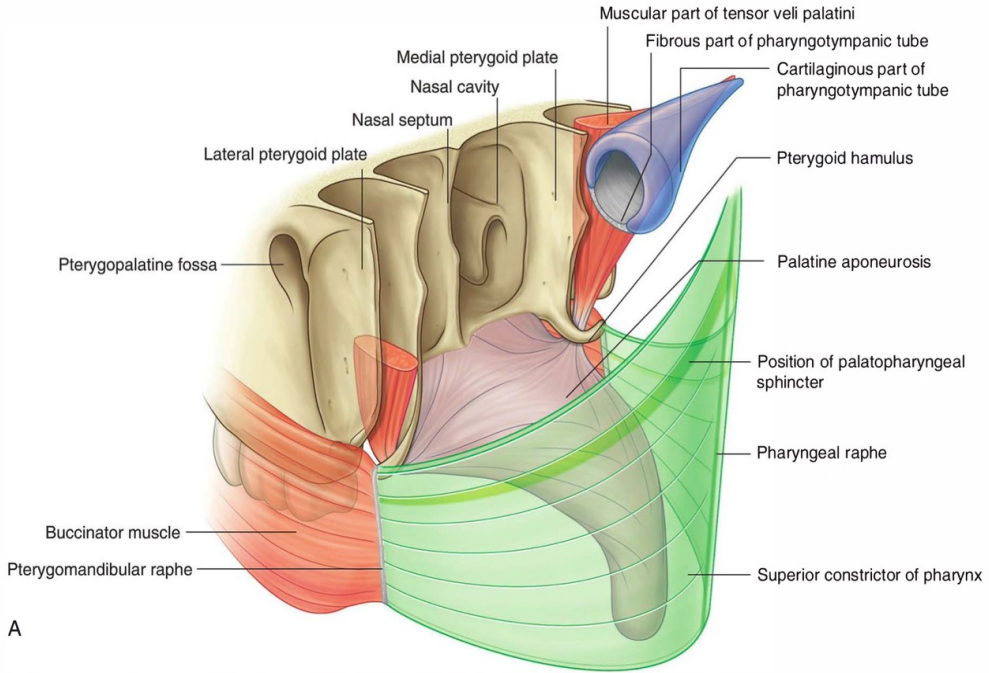

A



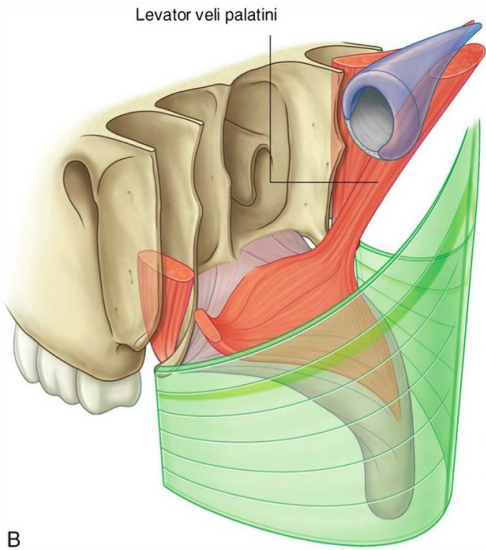

B



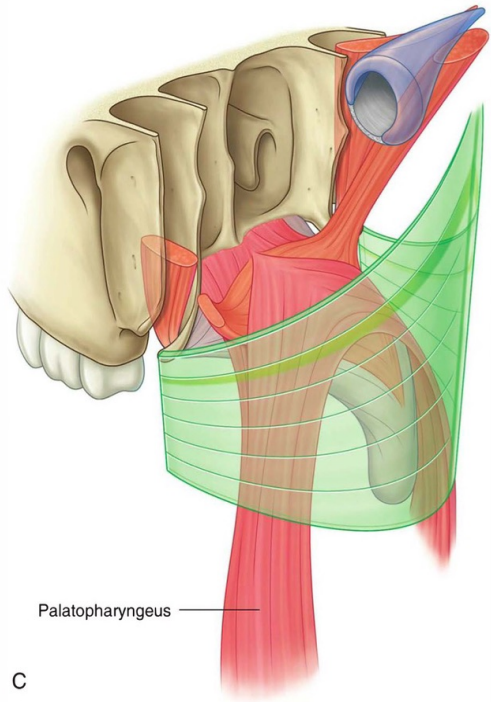

C

Fig. 8.265. A. Tensor veli palatini muscles and the palatine aponeurosis. B. Levator veli palatini muscles. C. Palatopharyngeus muscles.

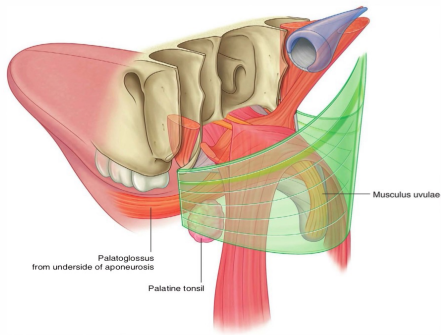

Fig. 8.267 Palatoglossus muscles and musculus uvulae.

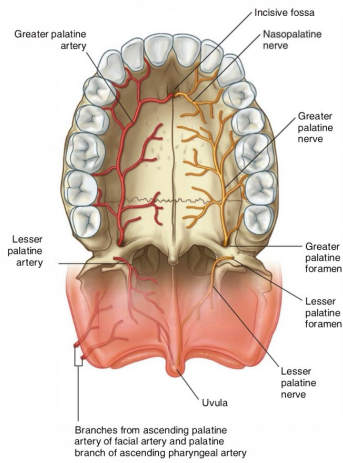

Fig. 8.269 Palatine nerves and arteries.

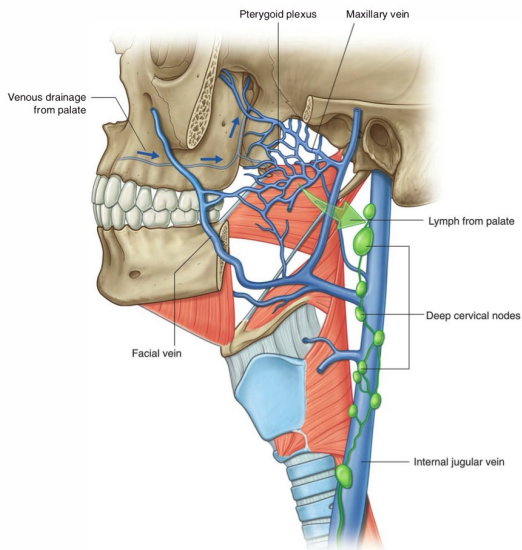

Fig. 8.270 Venous and lymphatic drainage of the palate.

Gross anatomy pics:

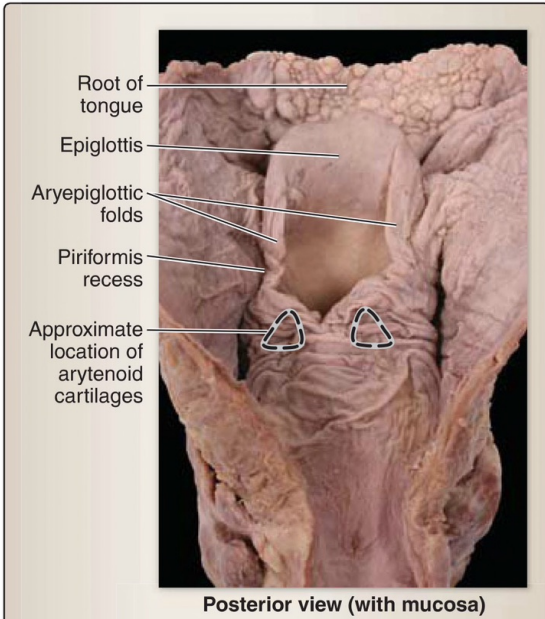

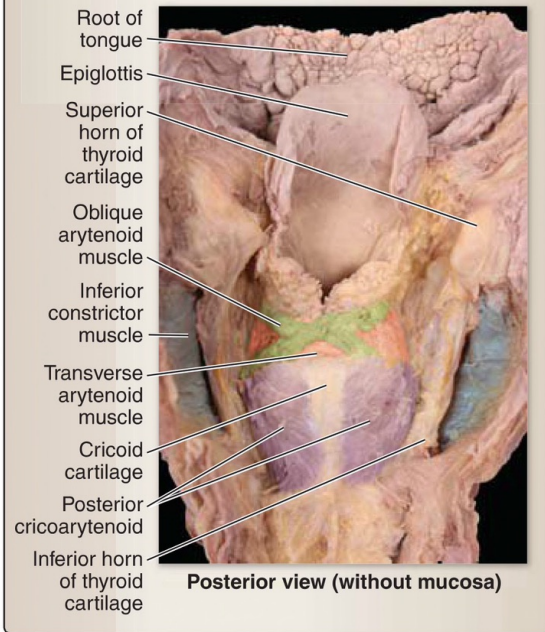

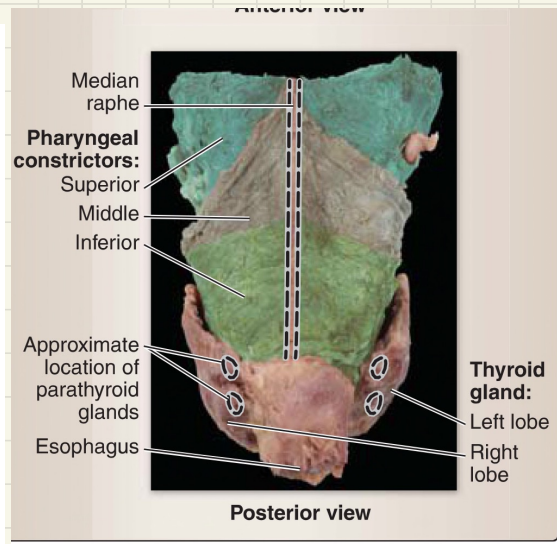

Figure 9.21

Larynx and laryngopharynx (opened).

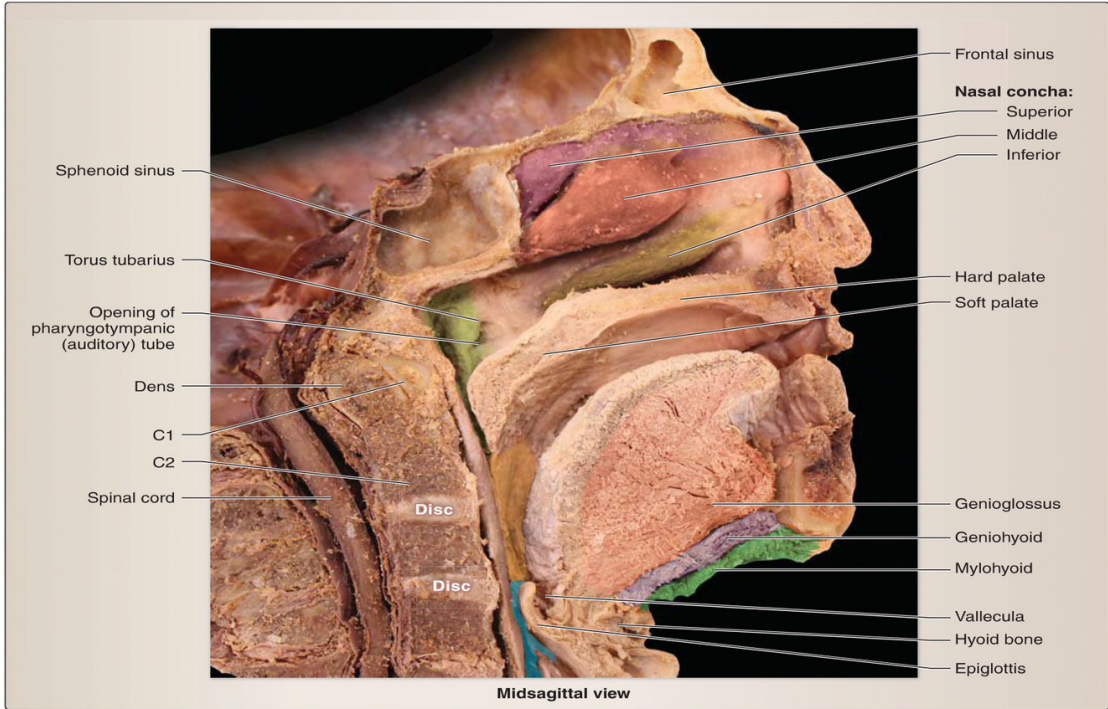

Figure 9.26
Pharynx and associated structures. Green = nasopharynx, Yellow = oropharynx, Blue = laryngopharynx.

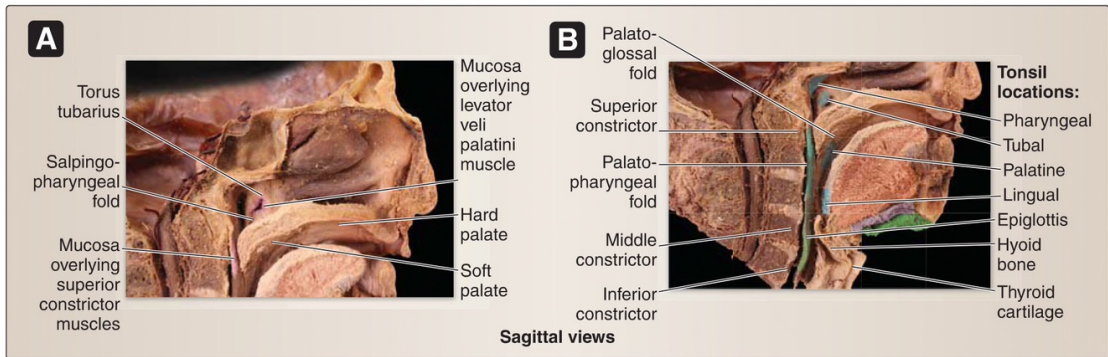

Figure 9.27
Pharynx. A, Nasopharynx and nasal cavity. B, Oropharynx, oral cavity, laryngopharynx, and upper pharynx.