

### DISEASES AFFECTING TUBULES, INTERSTITIUM, and collecting system

Dr. Nisreen Abu Shahin, MD
Professor of Pathology
Pathology Department
University of Jordan

### Topics covered in lecture:

"

**Urinary Outflow Obstruction: - Renal Stones** 

- Hydronephrosis

**Tubulointerstitial Nephritis (TIN)** 

**Acute Tubular Injury (ATN)** 

# URINARY OUTFLOW OBSTRUCTION

Renal Stones (Urolithiasis)

4

stone at any level in urinary collecting system

- Most common in kidney
- (1%) of all autopsies
- Symptomatic OR asymptomatic
- Familial tendency
- unilateral in 80%
- Variable size
- Symptoms: painful hematuria, renal colic



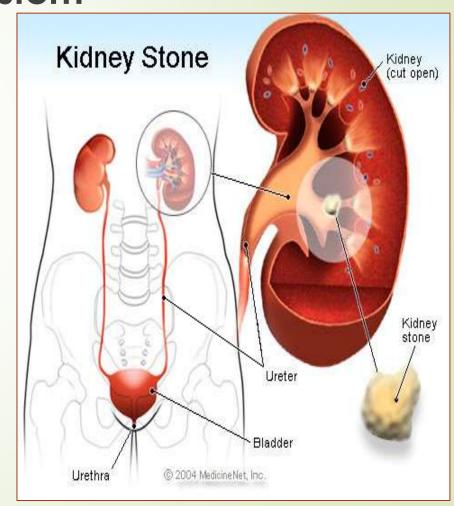

■Stone= inorganic salt (98%)+ organic matrix (2%)

5

Types are according to inorganic salt:

1- calcium oxalate/ calcium oxalate+ calcium

phosphate-- (80%).

- 2- Struvite (magnesium ammonium phosphate) (<10%)
- 3- uric acid (6-7%)
- 4 cystine stones (2%)



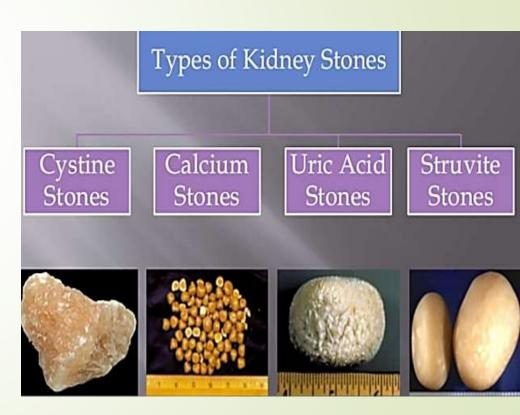

#### Causes of Renal Stones

1-increased urine concentration of stone's constituents exceeds solubility in urine (supersaturation).

- 50% of calcium stones pts have hypercalciuria with no hypercalcemia.
- 5% to 10% → hypercalcemia and hypercalciuria.

- 2-The presence of a nidus
- Urates provide a nidus for calcium deposition.
- Desquamated epithelial cells
- Bacterial colonies
- ■3-urine pH
- Magnesium ammonium phosphate (struvite) stones occur with alkaline urine due to UTIs.
- Uric acid stones form in acidic urine (under pH 5.5).

#### **■**4-infections

e.g. urea-splitting bacteria (Proteus vulgaris and staph).

■ 5- disorders causing hyperuricemia/ high cell turnover and:

e.g. gout; leukemia; tumor cell lysis following chemotherapy;

etc

6- certain genetic/ metabolic abnormalities:

g. cystine stones...

- dilation of the renal pelvis and calyces due to obstruction, with accompanying atrophy of kidney parenchyma.
- sudden or insidious
- Obstruction at any level from the urethra to the renal pelvis.
- Significance: if untreated, leads to renal parynchemal damage and dysfunction





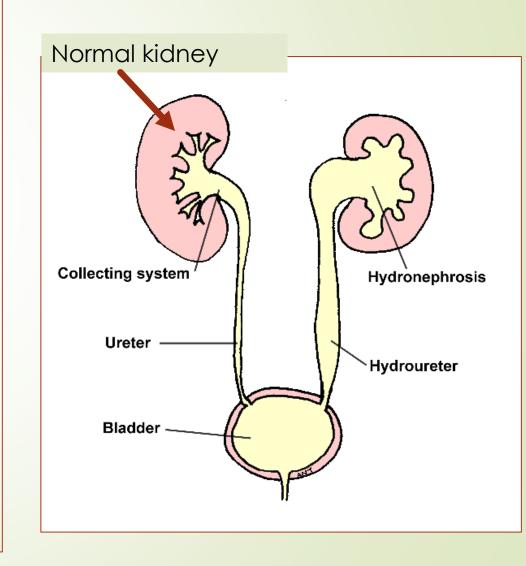

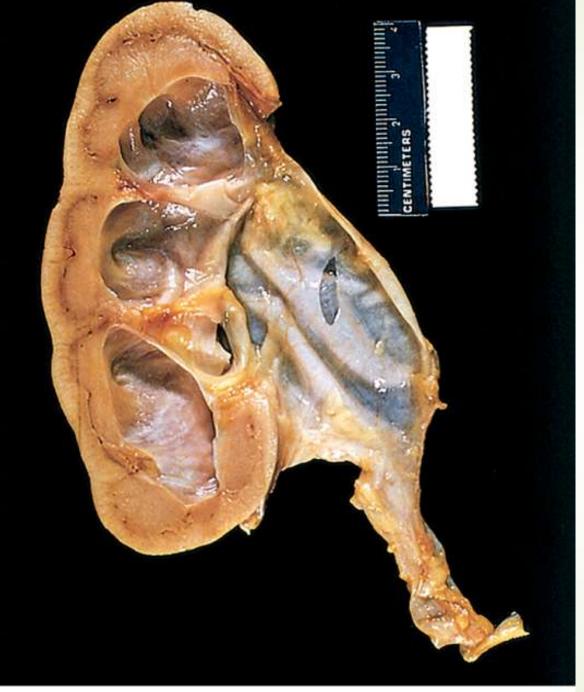

Hydronephrosis of the kidney, with marked dilation of the pelvis and calyces and thinning of renal parenchyma.

© Elsevier. Kumar et al: Robbins Basic Pathology 8e - www.studentconsult.com

#### The most common causes are

**■1- Congenital:** 

#### examples

- Atresia of urethra
- Valve formations in ureter or urethra
- Aberrant renal artery compressing ureter
- Renal ptosis with torsion or kinking of ureter

#### 2-Acquired:

- Examples:
- Foreign bodies: Calculi, necrotic papillae
- Tumors: prostatic hyperplasia, prostate cancer, bladder tumors, cervix or uterus cancer.
- Inflammation: Prostatitis, ureteritis, urethritis,
- Neurogenic: Spinal cord damage

- Inflammation of tubules and interstitium
- Causes:
- 1 bacterial infection.
- **■2-** drugs.
- 3- metabolic disorders
- -4- physical injury (irradiation).
- ► 5- auto-immune reactions.
- divided into:
- 1-acute (days to months)
- 2-chronic (longer duration)



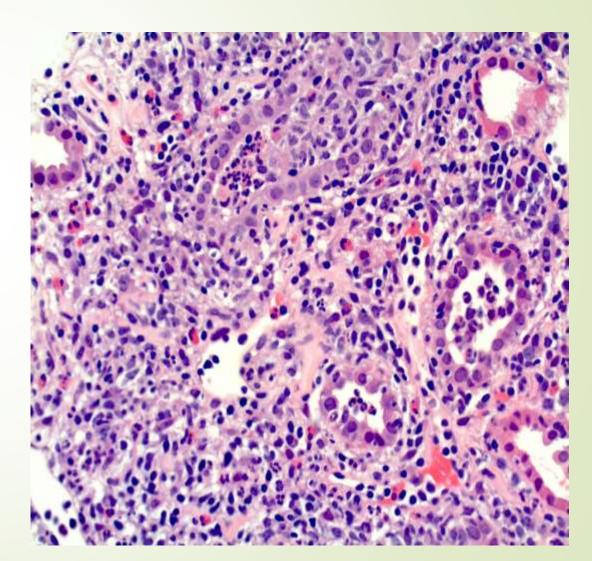

#### **Drug-Induced Interstitial Nephritis**

- **►**Two forms:
- 1-Acute Drug-Induced Interstitial Nephritis
- 2- Chronic Drug-Induced (Analgesic Nephropathy)
- Acute form of drug- induced TIN
- Most common drugs: synthetic penicillins (methicillin, ampicillin)
- Others: synthetic antibiotics; diuretics; NSAIDs; other drugs

#### Pathogenesis of Acute Interstitial nephritis:

- immune mechanisms:
  - IgE -mediated(type I hypersensitivity).
  - T cell-mediated (type IV) hypersensitivity reaction.

- Morphology
- interstitium: lymphocytes, plasma cells, macrophages, eosinophils and neutrophils
- glomeruli are normal

#### Clinical Course

- 2-40 days after exposure to drug.
- fever, eosinophilia & rash (25%)
- hematuria, minimal or no proteinuria, and leukocyturia
- withdrawal of the offending drug is followed by recovery



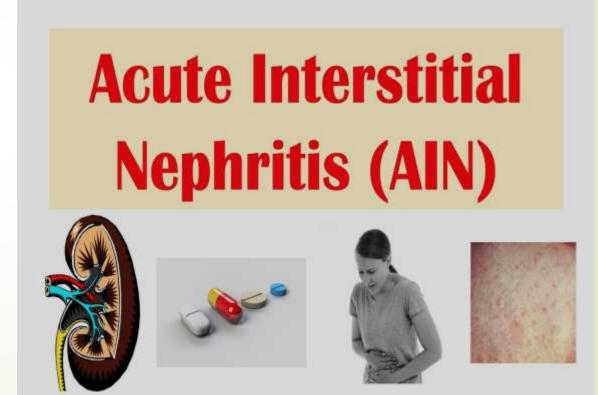

#### Analgesic Nephropathy: chronic druginduced TIN



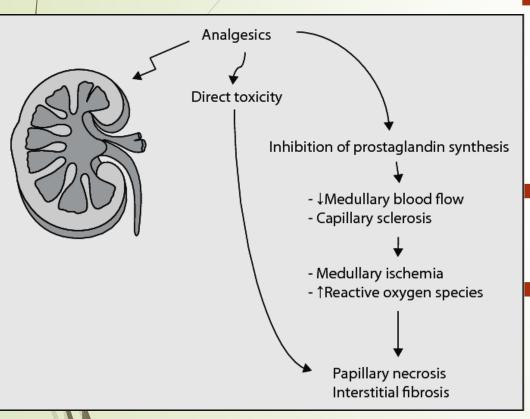

- Consumption of <u>large</u> quantities of analgesics over <u>long</u> periods may cause <u>chronic interstitial nephritis</u> often with <u>renal papillary necrosis</u>.
- Aspirin and acetaminophen are common causes
- Pathogenesis not entirely clear.
  - covalent binding and oxidative damage
  - inhibition of prostaglandin synthesis

# Clinical Course of chronic Interstitial Nephritis

Progressive renal impairment, chronic renal failure, hypertension....

A RARE complication of analgesic abuse is: increased incidence of transitional-cell carcinoma of the renal pelvis

#### Acute Tubular Necrosis/Injury (ATN/ ATI)

- characterized morphologically by damaged tubular epithelial cells and clinically by acute suppression of renal function.
- It is the most common cause of acute renal failure.
- ATN is a reversible condition if treated properly and quickly.
- Clinical manifestations: electrolyte abnormalities, acidosis, uremia, signs of fluid overload, often oliguria.
- Proximal tubular epithelial cells are particularly sensitive to hypoxemia and toxins

# Acute Tubular Necrosis/ Injury (ATN/ ATI)



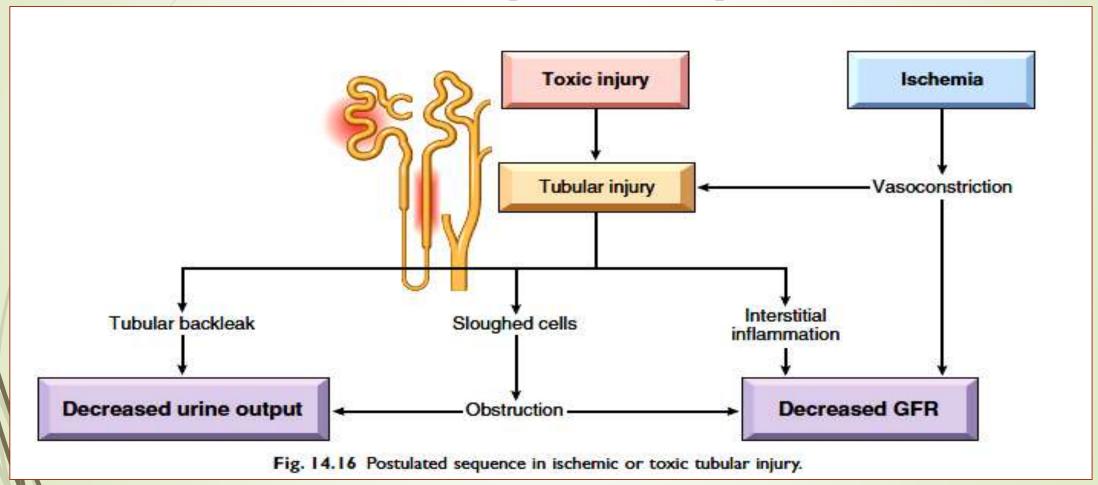

Types:

#### 1- ischemic ATI:

#### most common type

 associated with hypovolemia or shock (e.g. hypotensive shock, severe trauma; acute pancreatitis; septicemia; mismatched blood transfusion, hemolytic crises, myoglobinuria, etc...)

#### 2- nephrotoxic ATI

- poisons including heavy metals (e.g., mercury)
- prganic solvents (e.g., carbon tetrachloride)
- drugs (e.g., gentamicin, other antibiotics, radiographic contrast agents)

Acute tubular epithelial cell injury with blebbing at the luminal pole, detachment of tubular cells from their underlying basement membranes, and granular casts

#### ATN



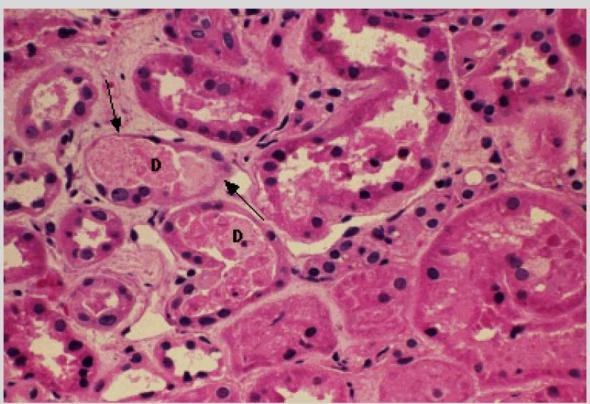

Acute tubular necrosis Light micrograph in acute tubular necrosis showing focal loss of tubular epithelial cells (arrows) and partial occlusion of tubular lumens by cellular debris (D). Courtesy of Helmut Rennke, MD.

## ATI- management

- repair and tubular regeneration → gradual clinical improvement
- With supportive care, patients who survive have a good chance of recovering renal function
- In those with preexisting chronic kidney disease, complete recovery is less frequent