

Radiology 4th rotation mini OSCE

Brain CT

What is this pic for

This is CT scan for the brain without contrast

What are the findings

There is a depressed fracture at the occipital bone at the left side with pneumocephalus



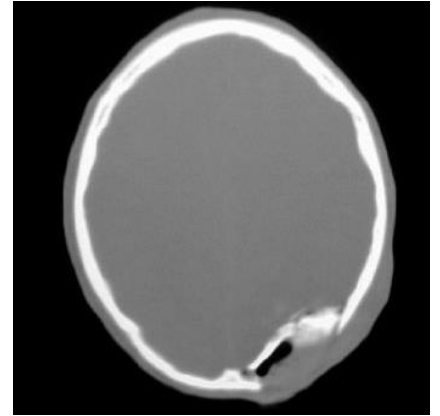

Brain MRI

What are the modalities

A -ADC

B- DWI

What is the diagnosis

Acute infarction at left MCA territory



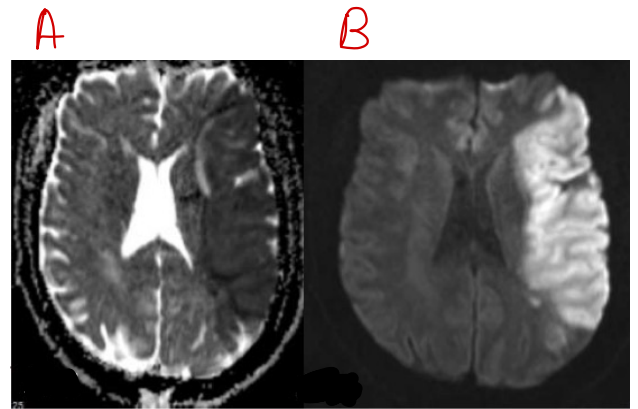

Ultrasound

a 28 YO male come with left testicular pain

What is the type of probe

linear probe

Diagnosis

left epididymo-orchitis



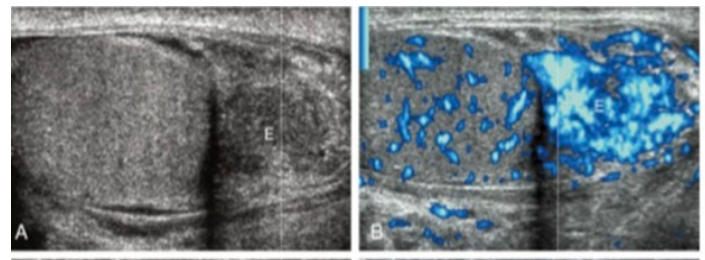

GI radiology

What is the level of this cut

L4



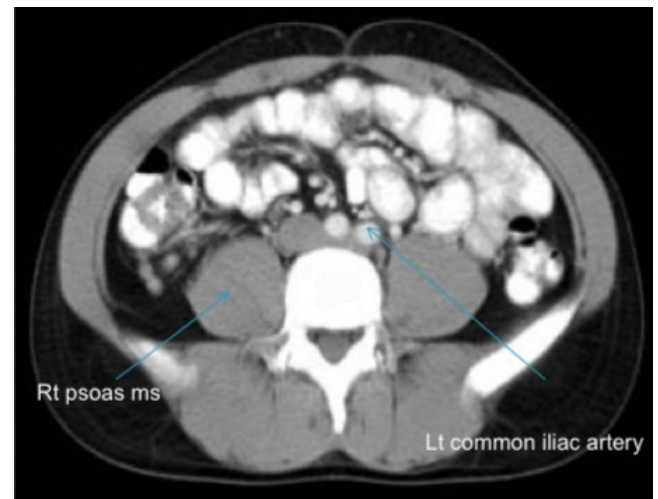

What is the diagnosis

para esophageal hernia



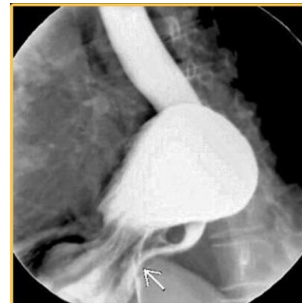

Mammography

What is the diagnosis

Lipoma at inner side of the left breast
(pic was different from this)



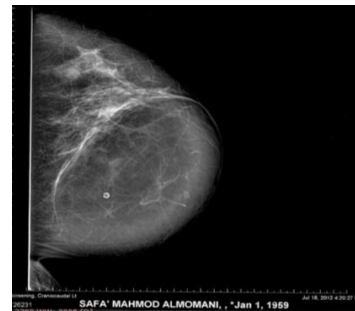

What is BI-RAD

BI-RAD 5



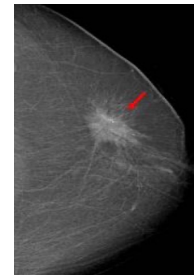

Interventional radiology

Describe the findings in detail

I can not find pic but I think there was filling defect and sharp cut off

What can we do. mention 2

Stent and angioplasty

MSK radiology

What is this pic

X-ray for left hand

Describe the findings

Scaphoid fracture



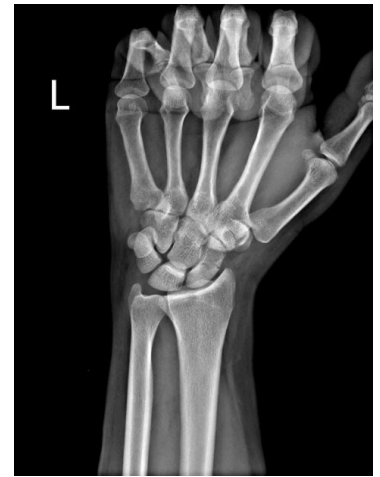

Nuclear medicine

A patient with stable angina

What is this pic

Stress induced ischemia at the inferior border of the heart and apex
(Not the same pic)

What is the next step

Catheterization



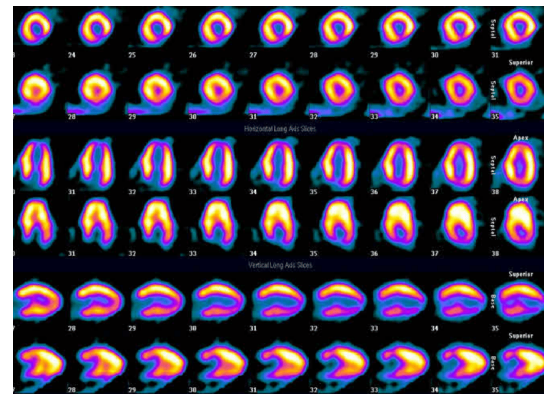

Pediatric radiology

Young patient with vomiting
and failure to thrive

What is the modality

Ultrasound

What is the diagnosis

Hypertrophic pyloric stenosis



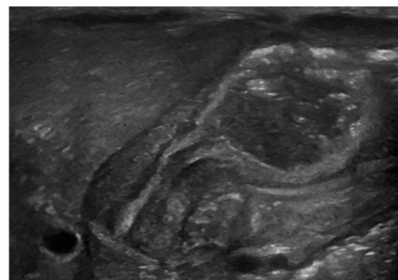

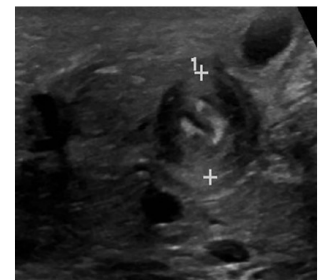

Chest X ray

A person fall down with x ray. The want us to
mention 2 findings